



Peter J. Aronson, MD

March 1, 2020



Lawrence M. Blum, MD

May 2, 2020



Robert A. Briggaman, MD

June 4, 2020

Marín M. Brubaker, MD

August 25, 2019

Roger C. Byrd, DO
October 22, 2020



Alan R. Cantwell Jr., MD

January 1, 2021



Marvin Chadab, MD

October 30, 2020



Oscar Colegío, MD, PhD

June 14, 2020



William A. Cook, MD

December 24, 2020



Chalmers Cornelius III, MD

December 3, 2019



G.A. De La Bretonne Jr., MD

September 18, 2019

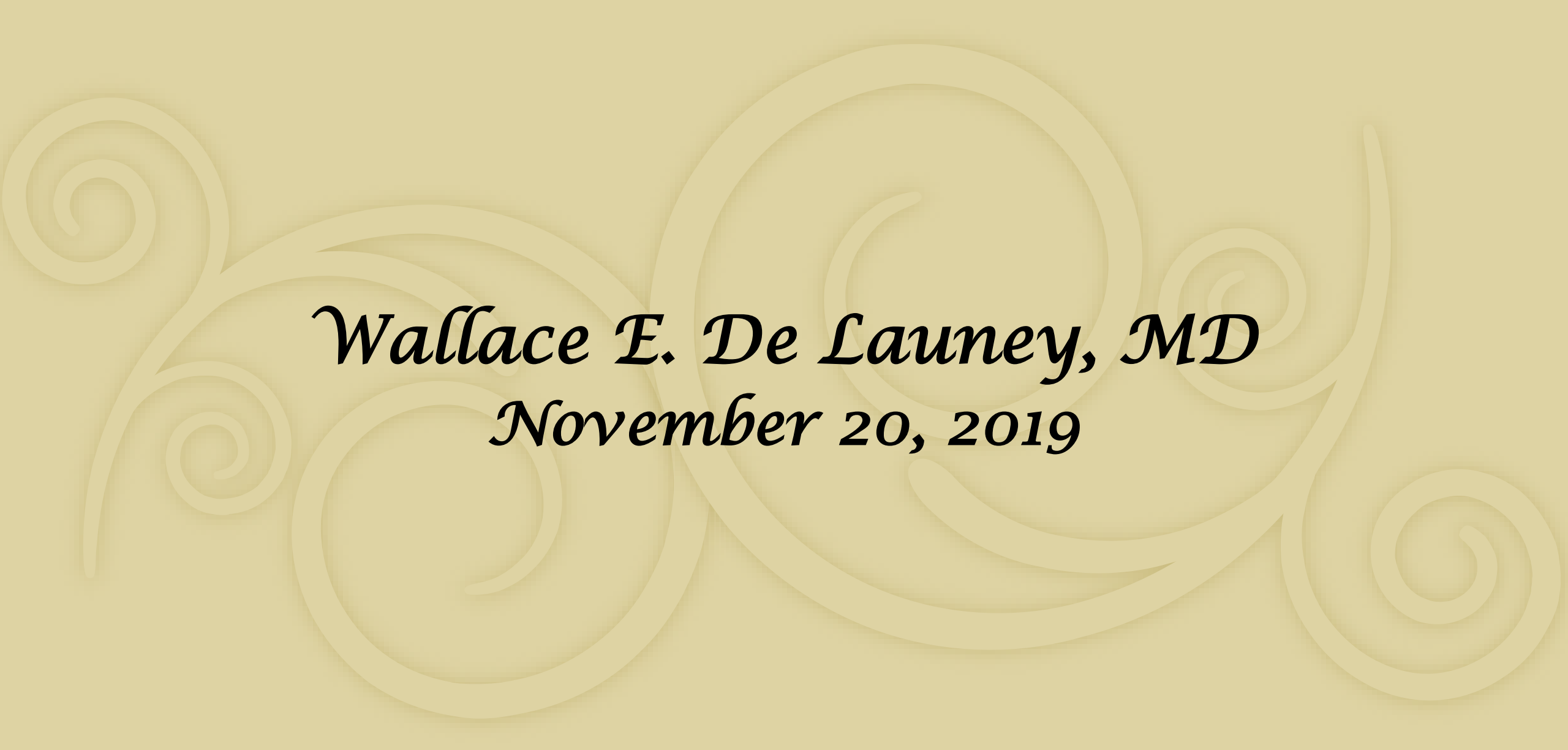

Wallace E. De Launey, MD
November 20, 2019



P. Haines Ely, MD

March 9, 2020



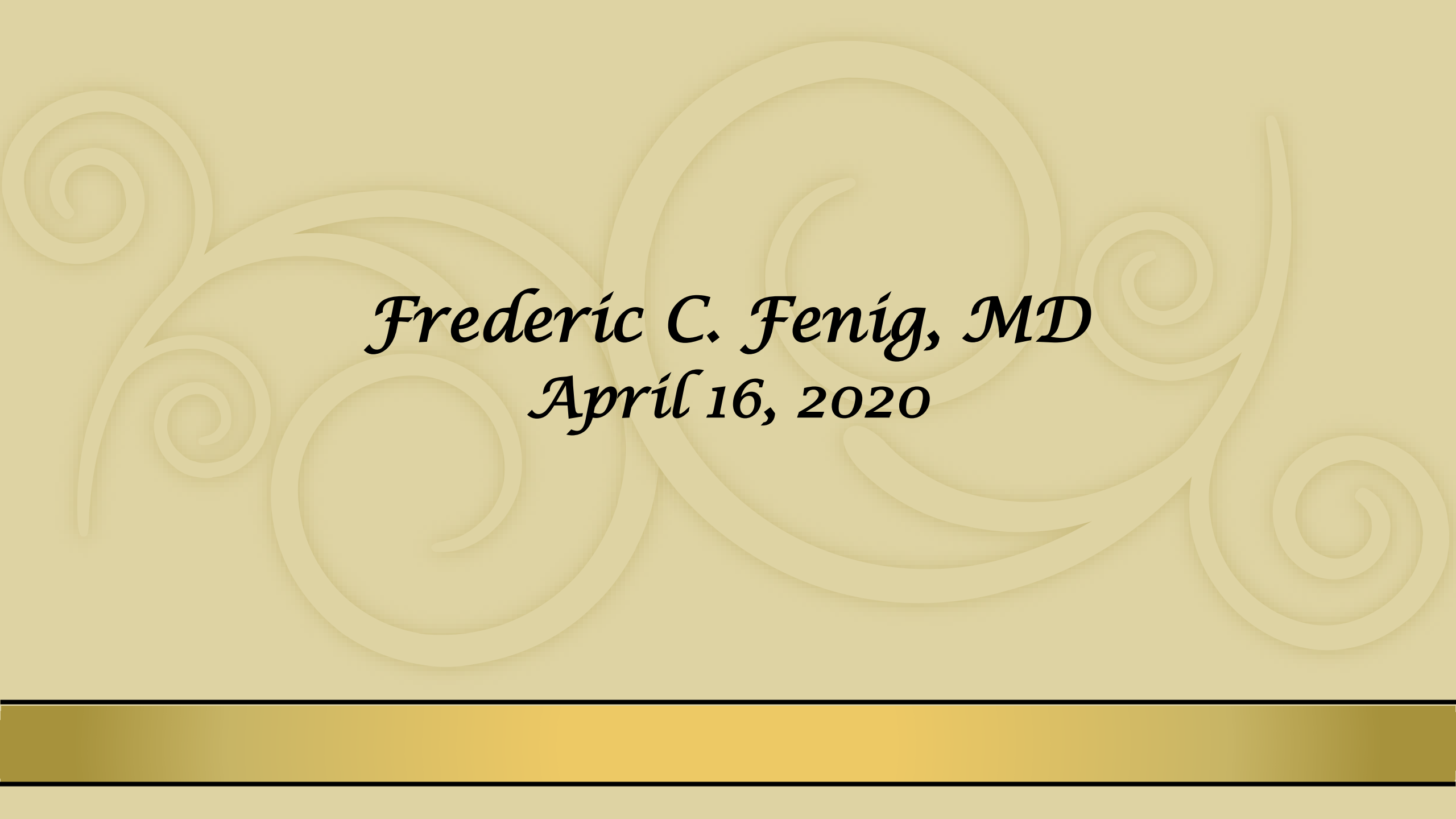

Frederic C. Fenig, MD
April 16, 2020



Lawrence M. Field, MD

October 2, 2020



Lorraine G. Finelli, DO

April 6, 2020



Arthur H. Foresman, MD

December 8, 2020

Lynn From, MD

April 19, 2020



Michael J. Franzblau, MD



Ramon M. Fusaro, MD, PhD

January 15, 2020

Richard L. Gardner, MD
November 9, 2020

Melanie C. Grossman, MD

January 26, 2021

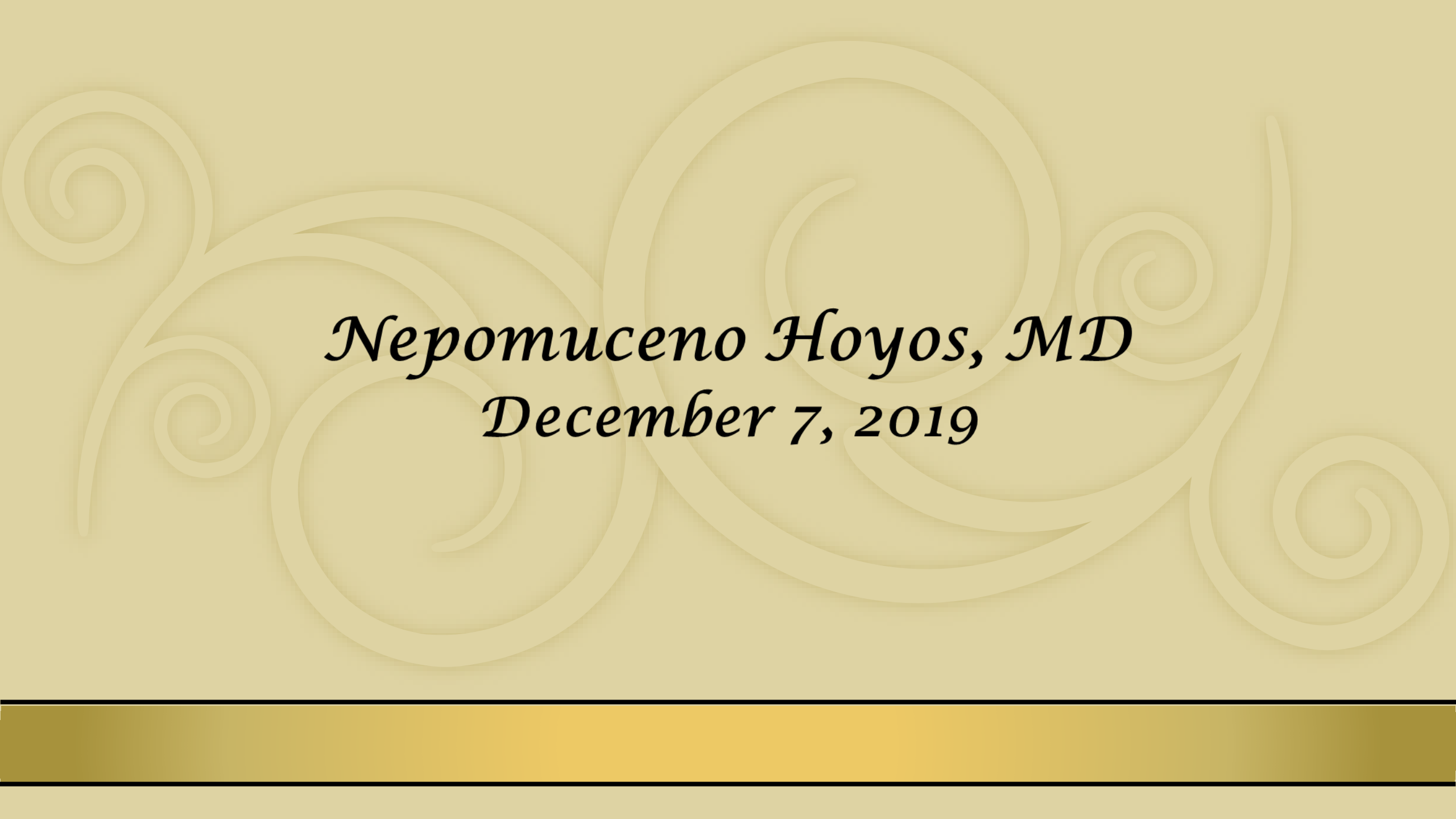

Nepomuceno Hoyos, MD
December 7, 2019

Jules J. Isaacson, MD

November 29, 2020



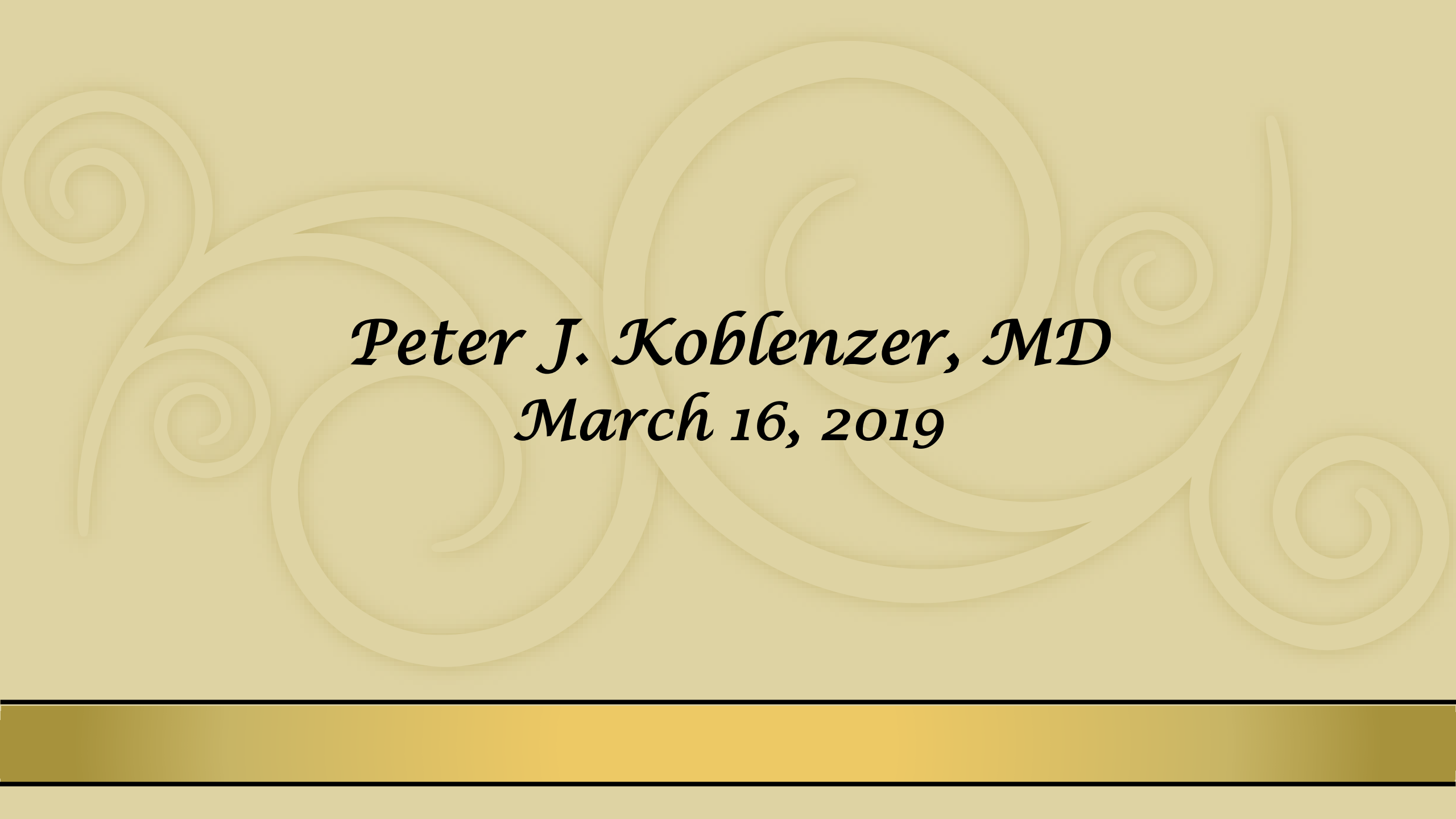

Peter J. Koblenzer, MD
March 16, 2019



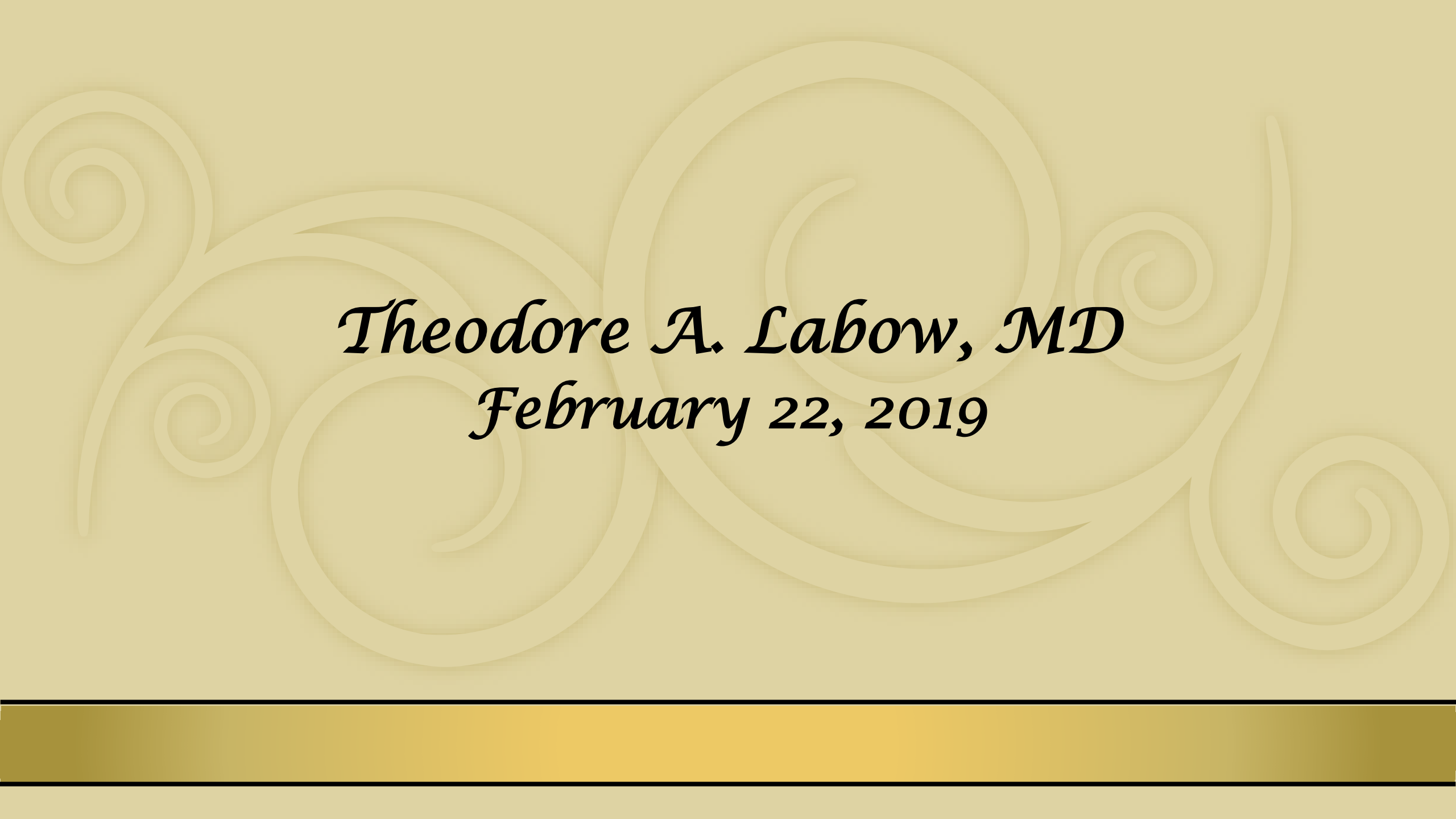

Theodore A. Labow, MD
February 22, 2019



Marvin I Lepaw, MD

April 6, 2020



Lisa H. Lerner, MD

January 6, 2021



George Lin Mah Poy, MD

August 28, 2019



Troy E. Major, Jr., MD
November 6, 2020



Sean L. McCagh, MD

January 31, 2021



William E. McDaniel, MD

October 5, 2020



Charles J. McDonald, MD

January 10, 2021



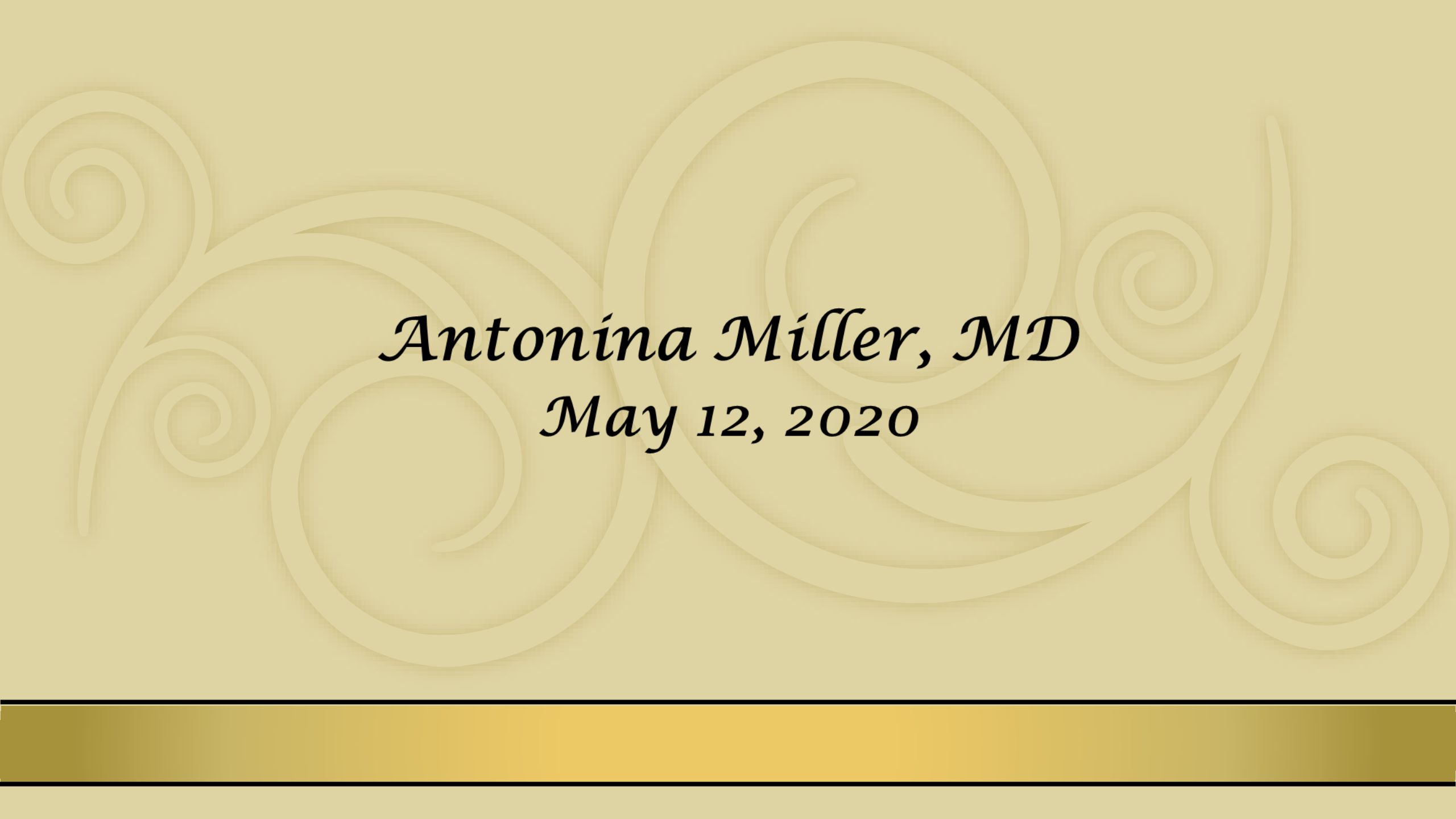

Antonina Miller, MD

May 12, 2020



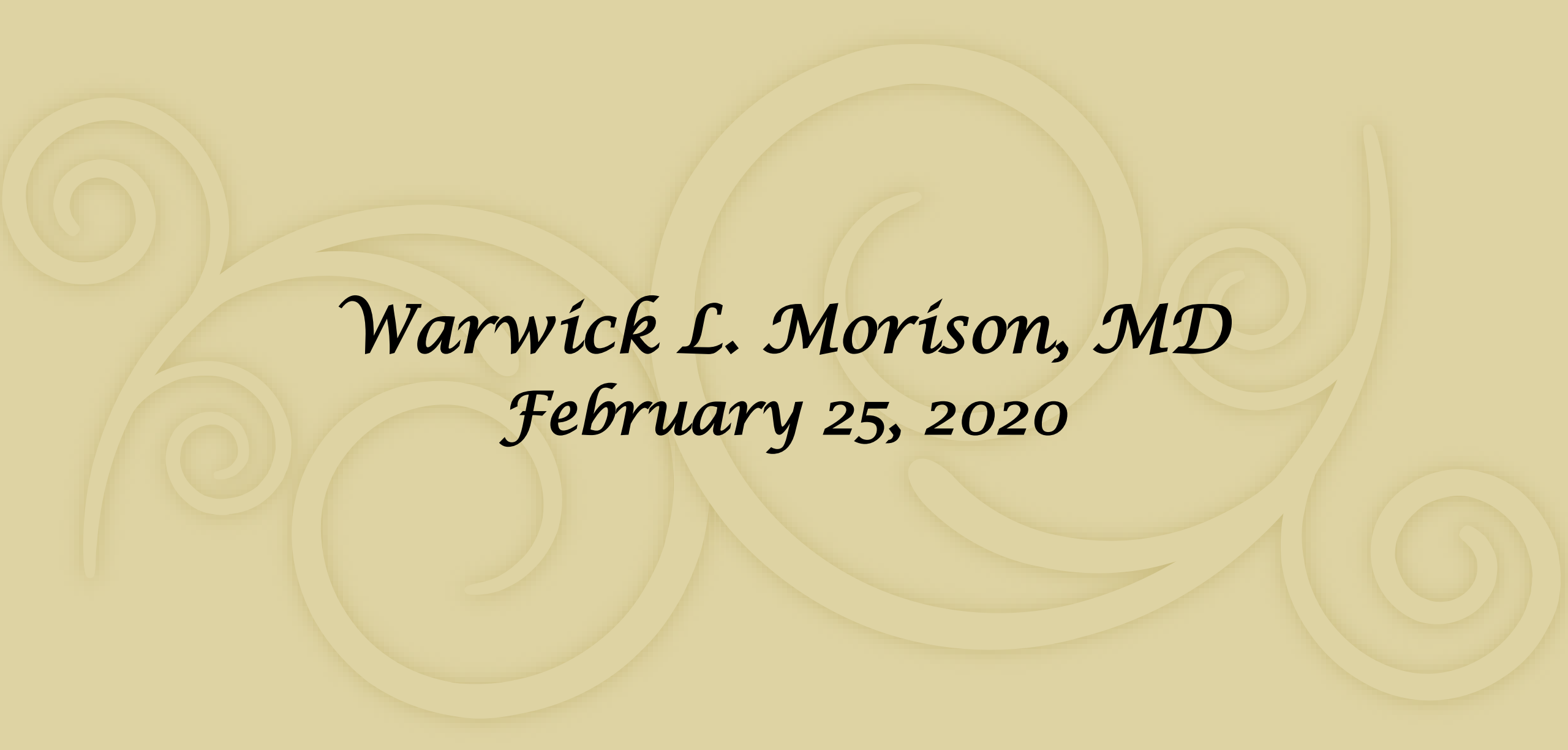

Warwick L. Morison, MD
February 25, 2020





Norman H. Nelson, MD

February 6, 2020

Ercin Ozunturk, MD

December 12, 2020

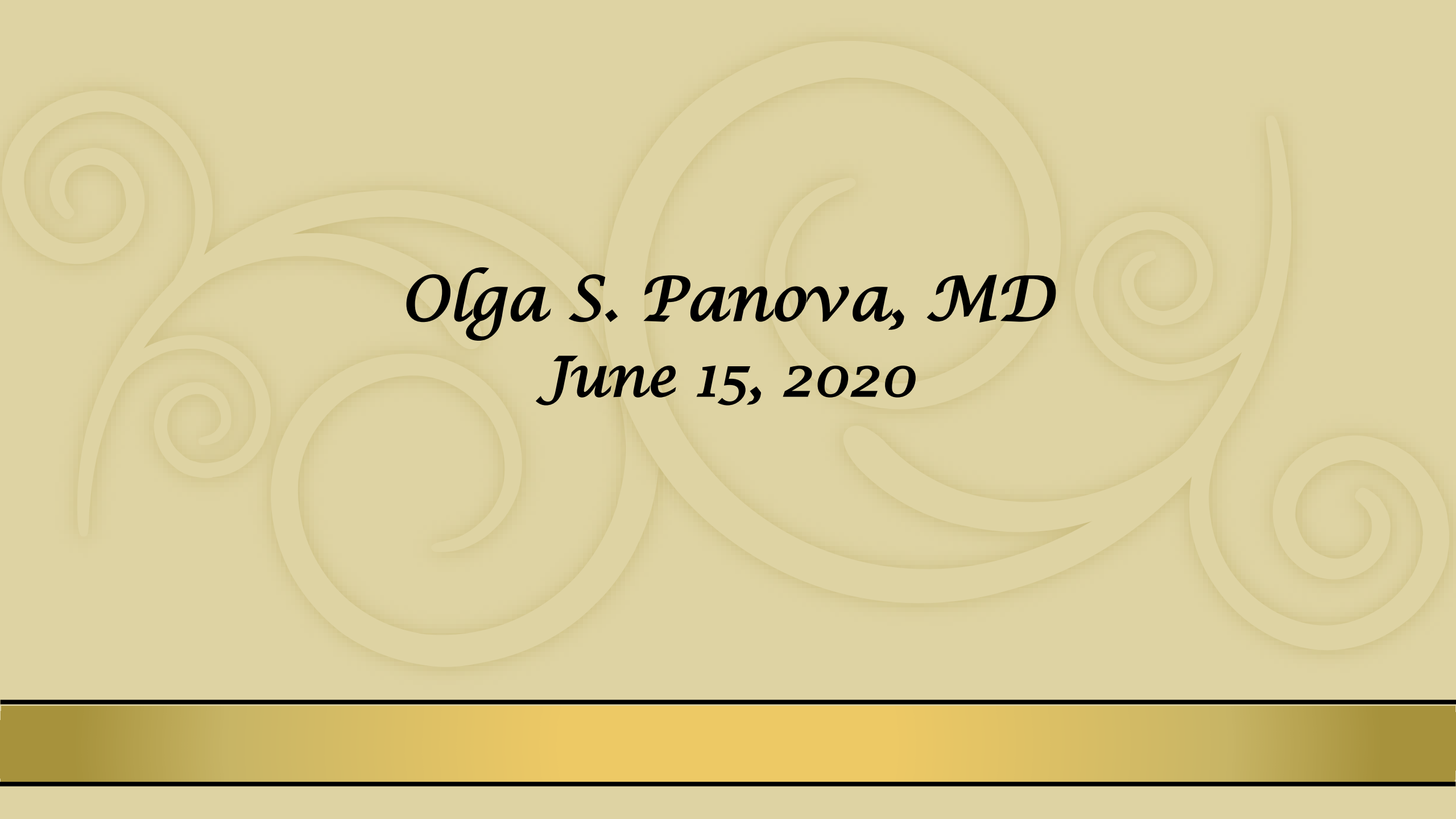

Olga S. Panova, MD
June 15, 2020

Edward S. Peterka, MD

November 26, 2019

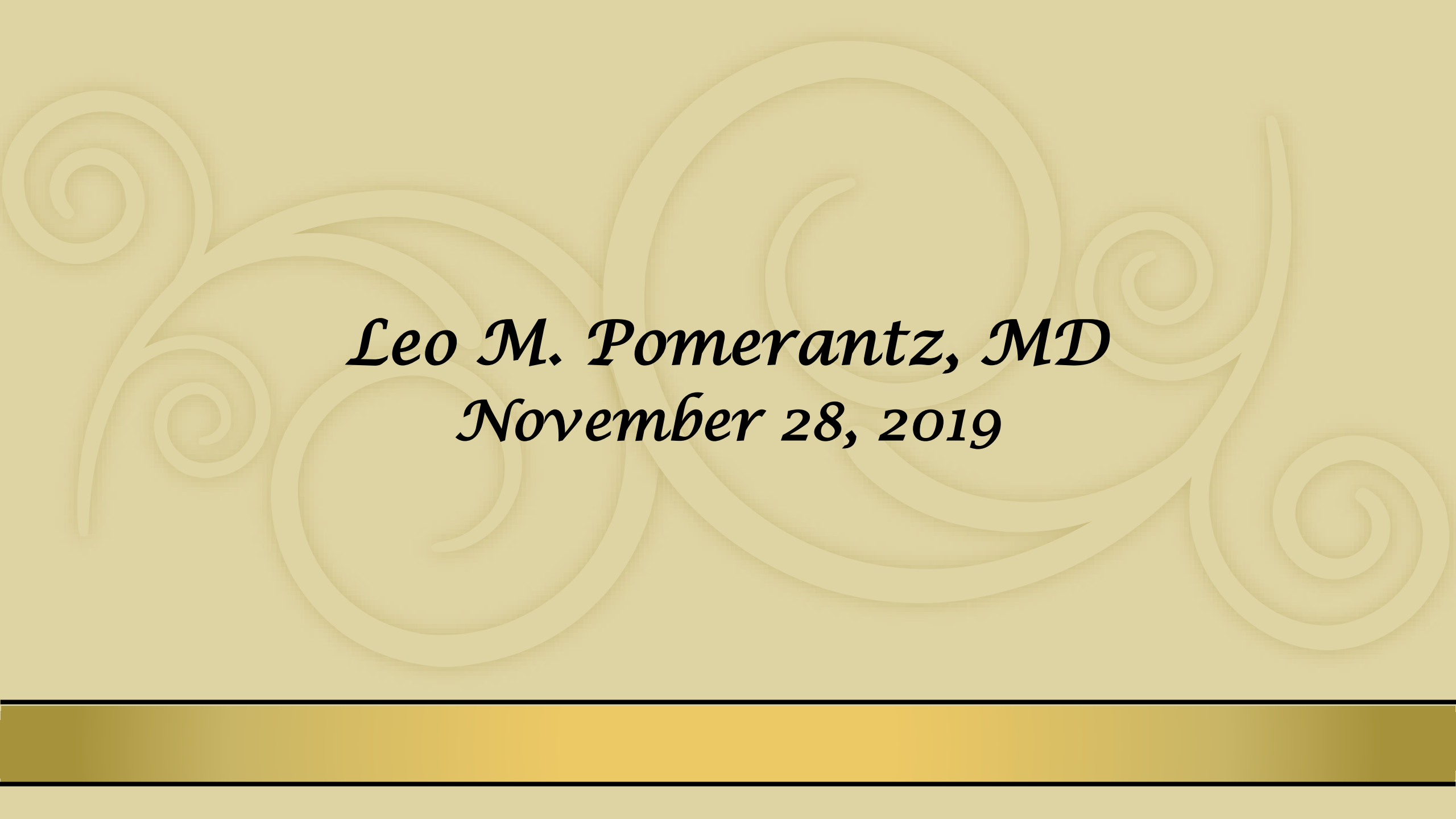

The background features a light beige color with large, faint, swirling decorative patterns. At the bottom, there is a solid horizontal bar with a gold-to-brown gradient.

Leo M. Pomerantz, MD
November 28, 2019



Hugh B. Praytor Jr., MD

February 23, 2019

Arthur W. Richardson, MD

June 22, 2019



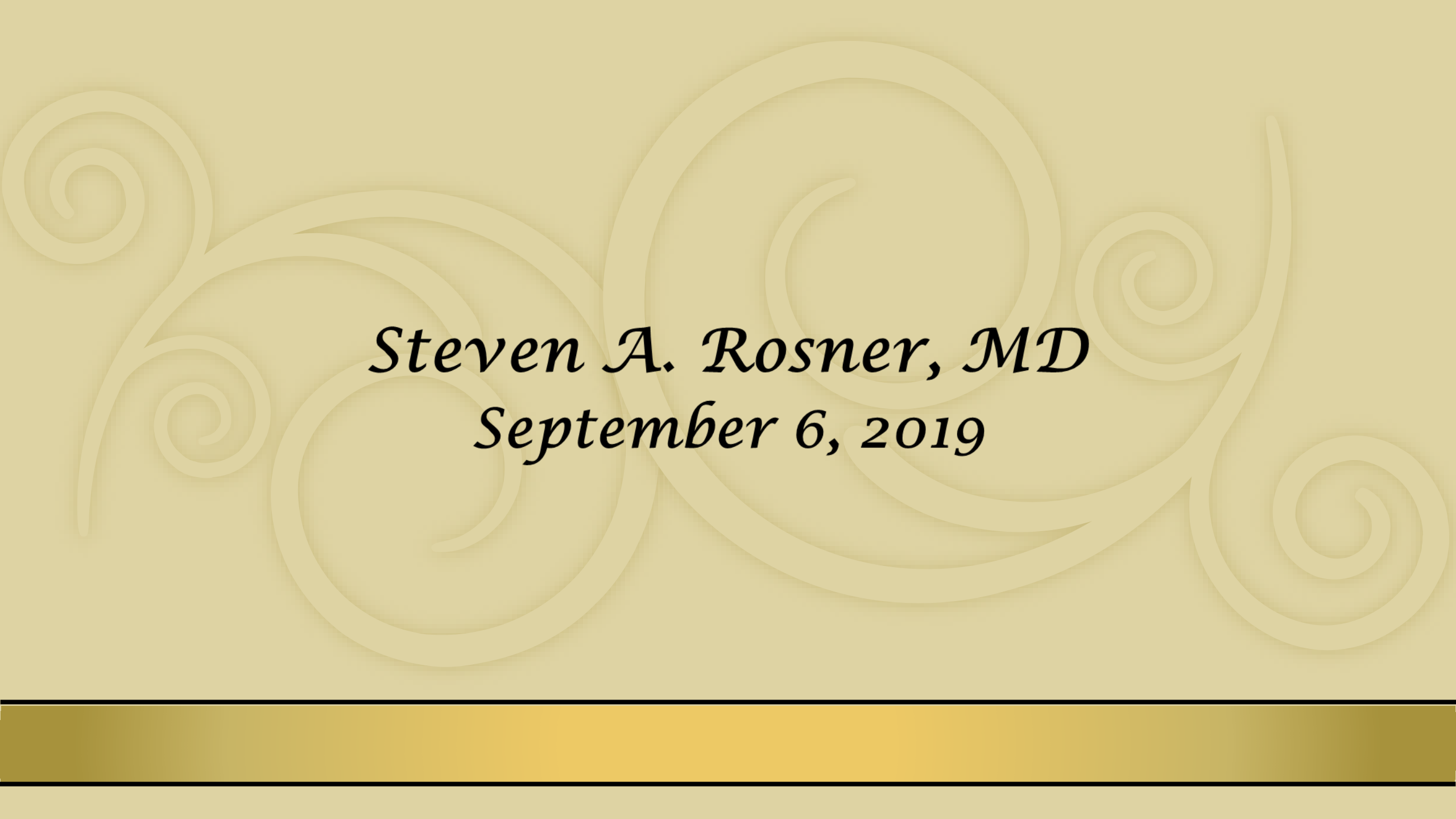

Steven A. Rosner, MD
September 6, 2019



Charles F. Safley Jr, MD

April 3, 2020



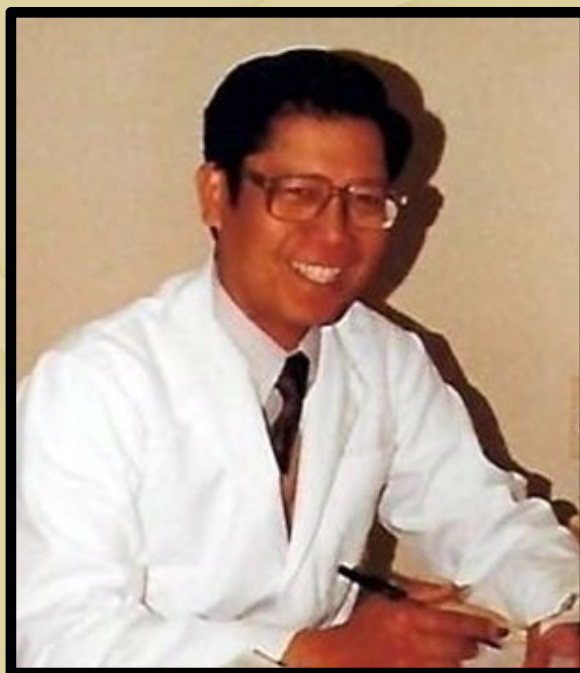

Angelito C. Saqueton, MD

January 31, 2019



Robert H. Schosser, MD

April 4, 2020



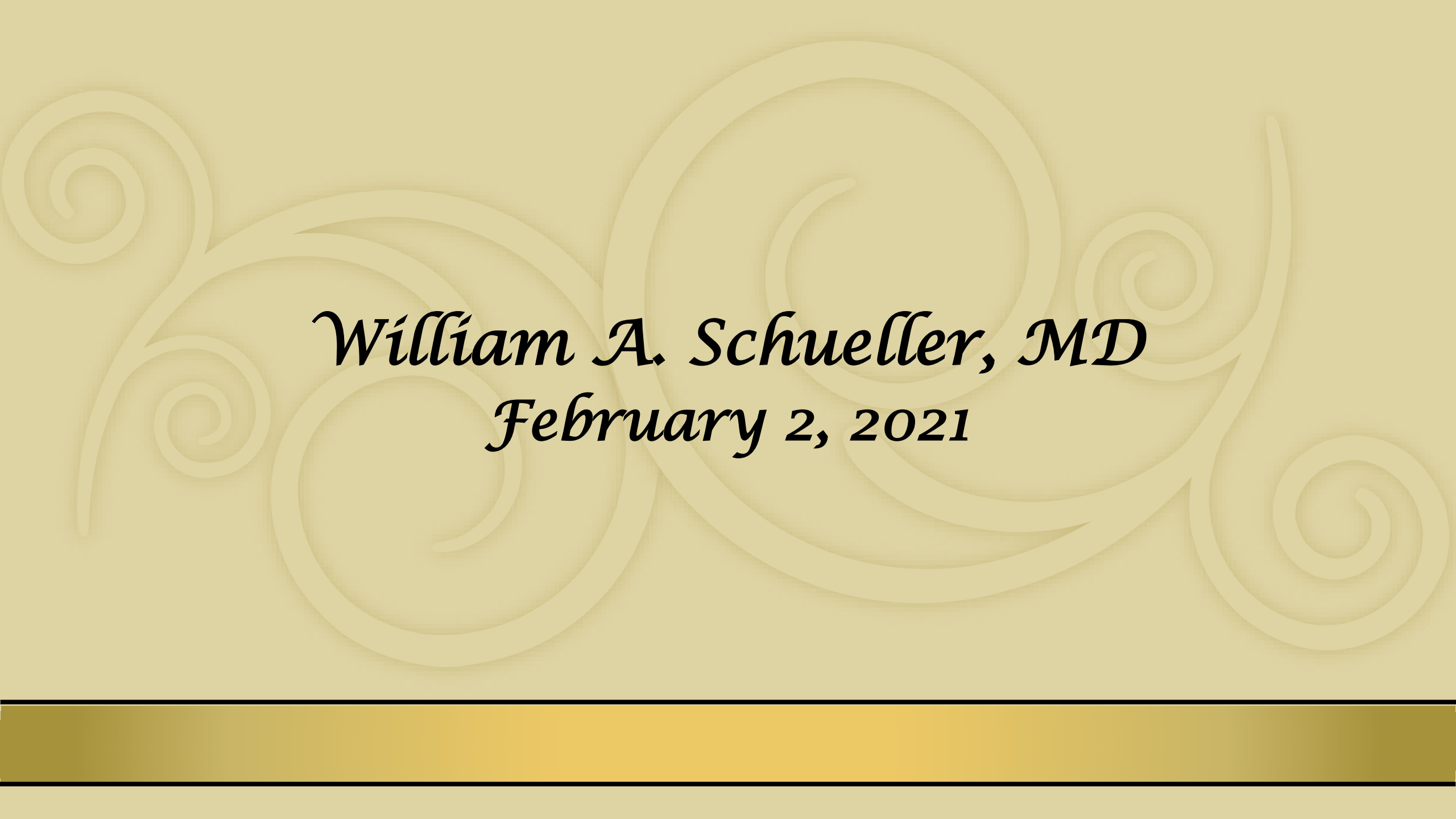

William A. Schueller, MD
February 2, 2021



Donald S. Schuster, MD

March 7, 2020



Catherine H. Steele, MD

December 26, 2019

Wolfram Sterry, MD
September 19, 2020

John F. Strahan, MD

July 12, 2020



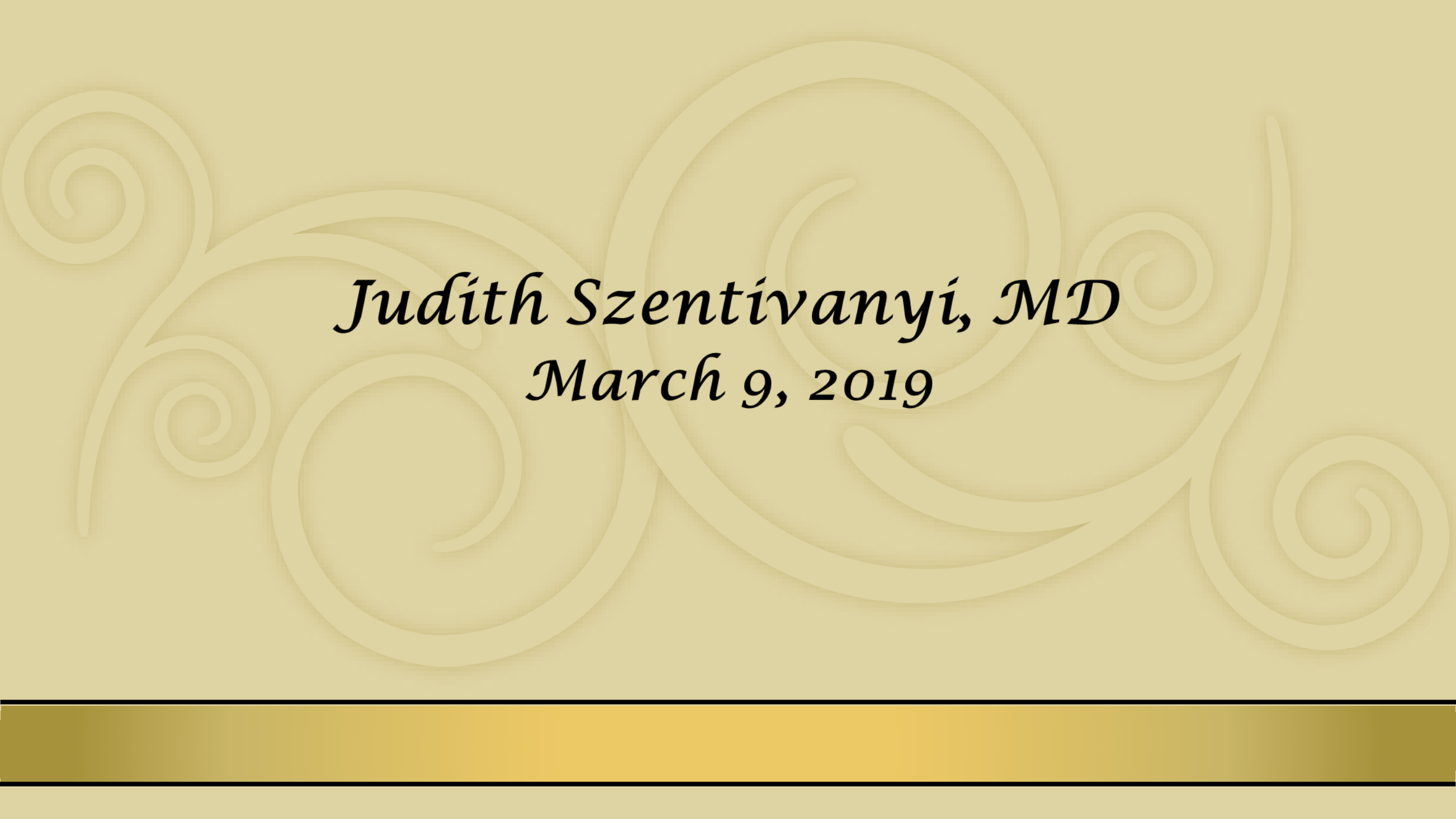

Judith Szentivanyi, MD
March 9, 2019

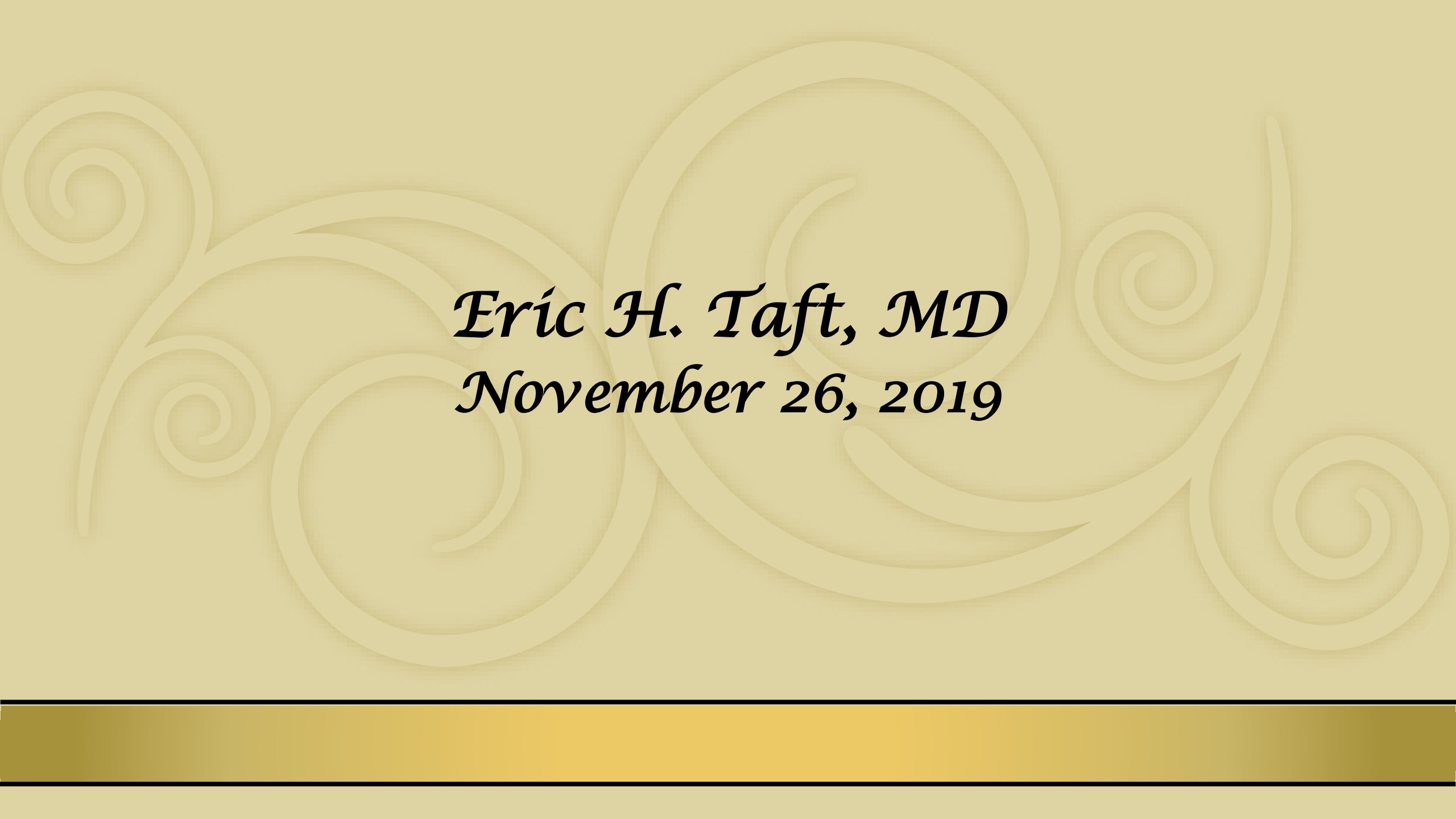

Eric H. Taft, MD
November 26, 2019



Robert S. Tausend

December 4, 2020



Thomas E. Taylor, MD

February 24, 2020



Patrick J. Tobin, MD

September 27, 2019

Bhanushanker Verma, MD, PhD

March 24, 2020



Lee J. Vesper, MD
November 28, 2020



George Woolf, MD

March 29, 2020



William C. Ziebell, MD

December 6, 2020