## **HEMOABDOMEN**

Elizabeth A. Rozanski, DVM, DACVIM (Small Animal), DACVECC Sarah E. Cudney, DVM

Cummings School of Veterinary Medicine at Tufts University



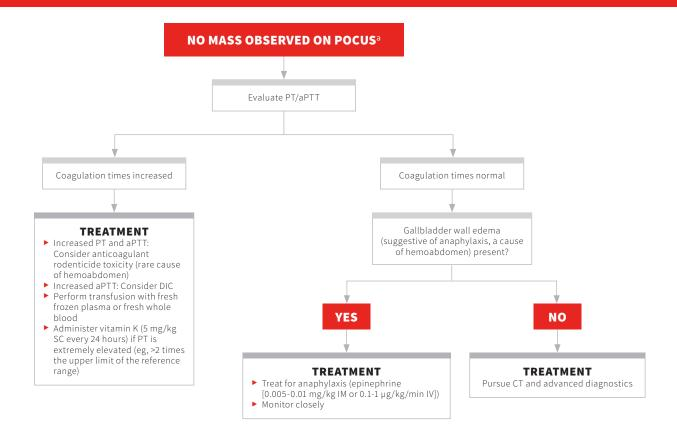

POCUS<sup>a</sup> = point-of-care ultrasonography (abdomen)