Neck Emergencies: an anatomical approach



Fausto Labruto
Associate Professor
Director of Emergency Radiology



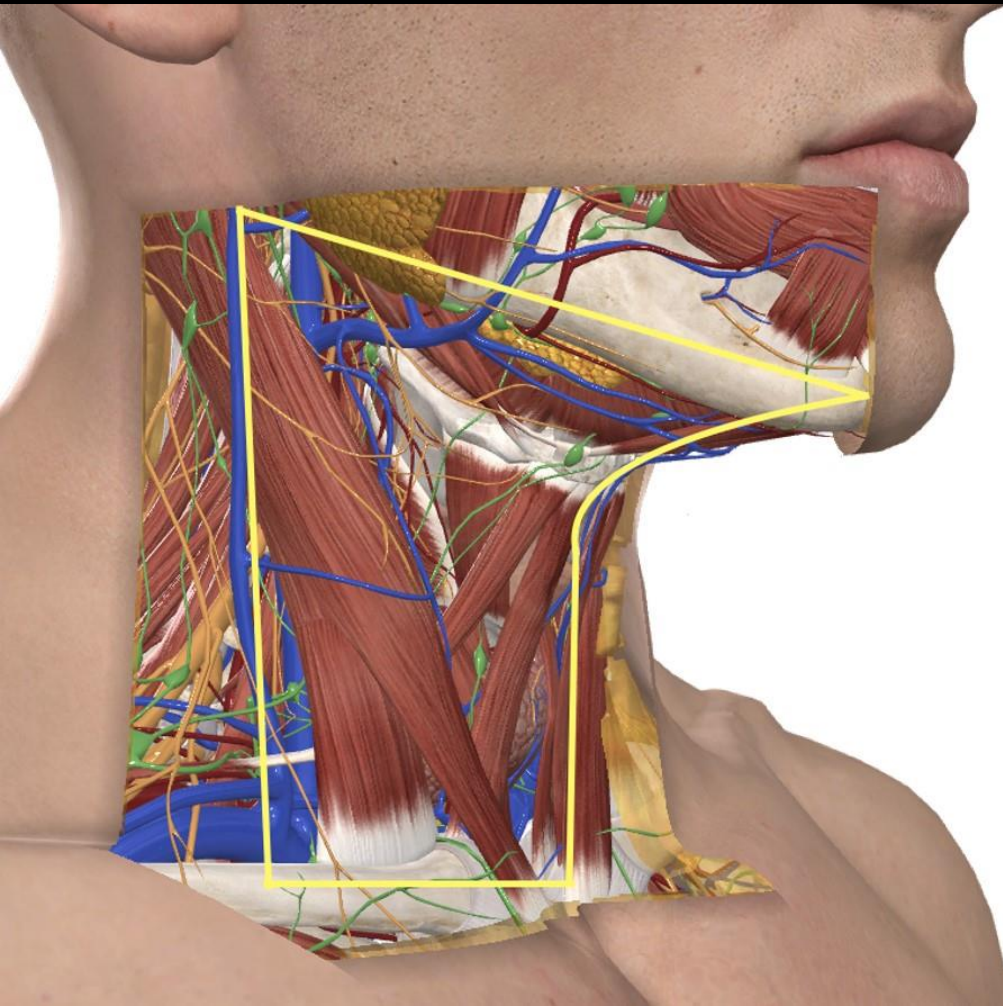

Fausto Labruto, MD, PhD Regional Anatomy of the Neck

LectureId : 736 | Released On : 08/20/2011 | Time : 33 min

Topics Covered: Introduction, Memorial Sloan Kettering Cancer Center Classifications of Neck Lymph Node Levels, Region 1, Neck schematic/sonographic examples of normal

labruto neck



Fausto Labruto, MD, PhD

Regional Anatomy of the Neck

Radiology Video - radiology made easy
82K subscribers

Join Subscribe

- All Related
- 40:0
- 49:1
- 0:4
- 50:2

Contents

- **The mucosal layer of the pharynx**
 - **Tonsils**
 - **Epiglottis, ary-epiglottic folds**
- **The parapharyngeal space**
- **The retropharyngeal space**
- **The prevertebral space**
- **The masticator space**
- **The submandibular space**

Pharynx



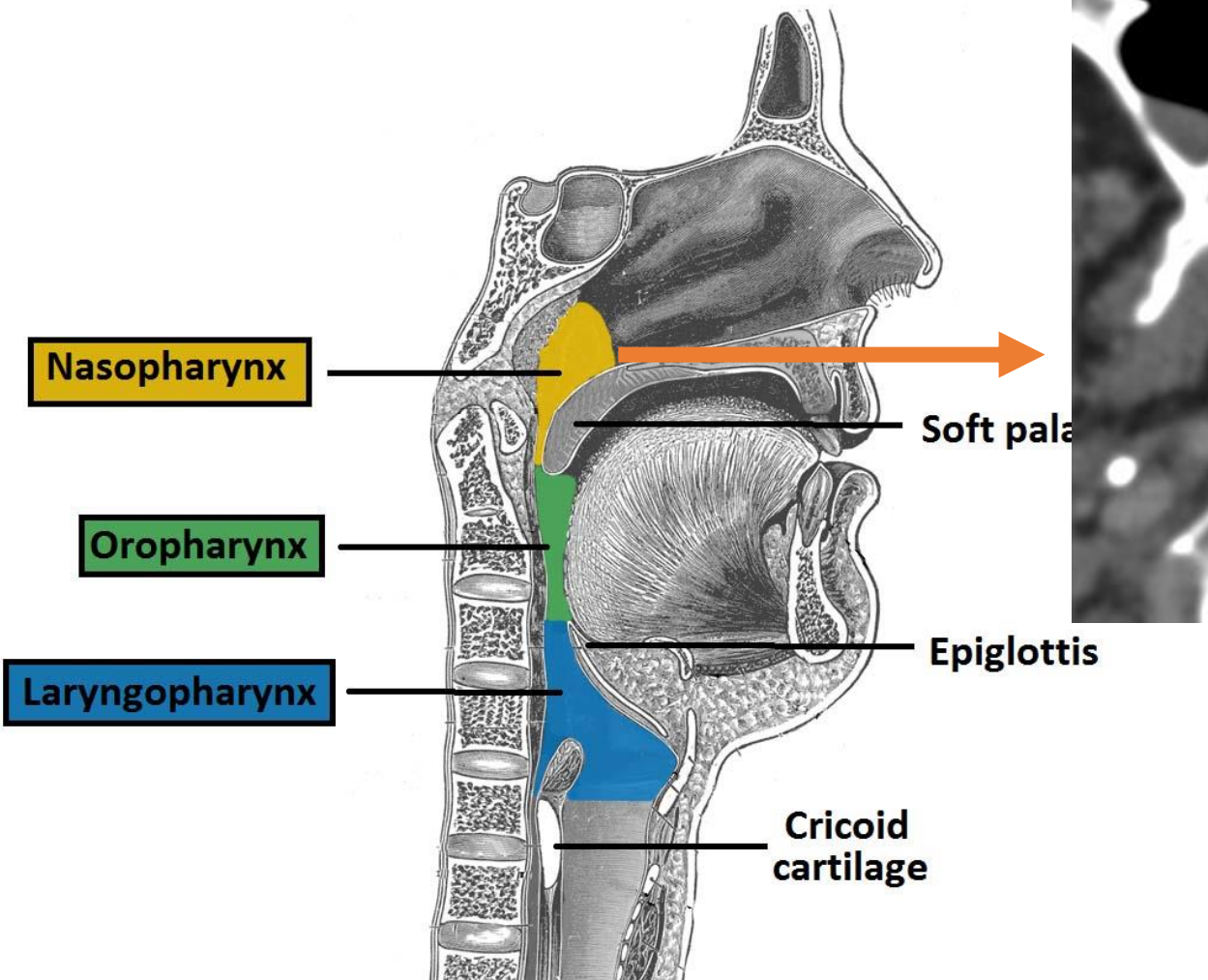

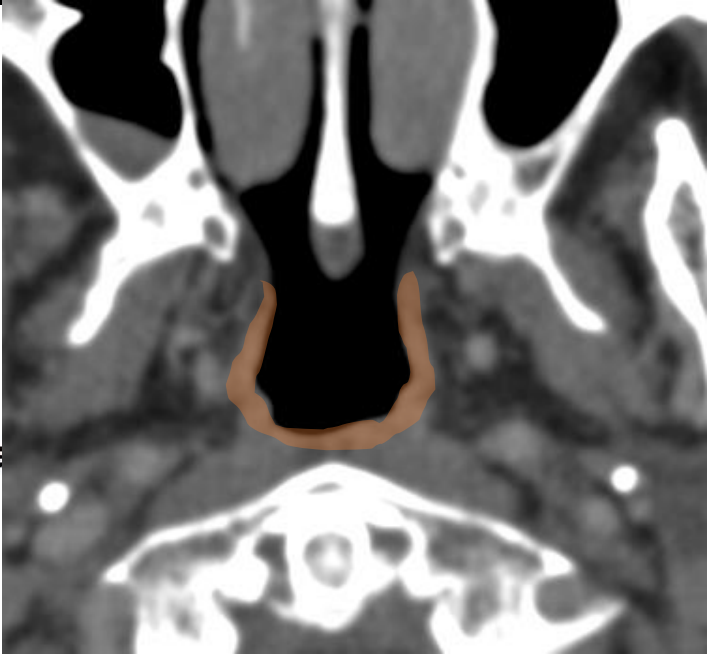

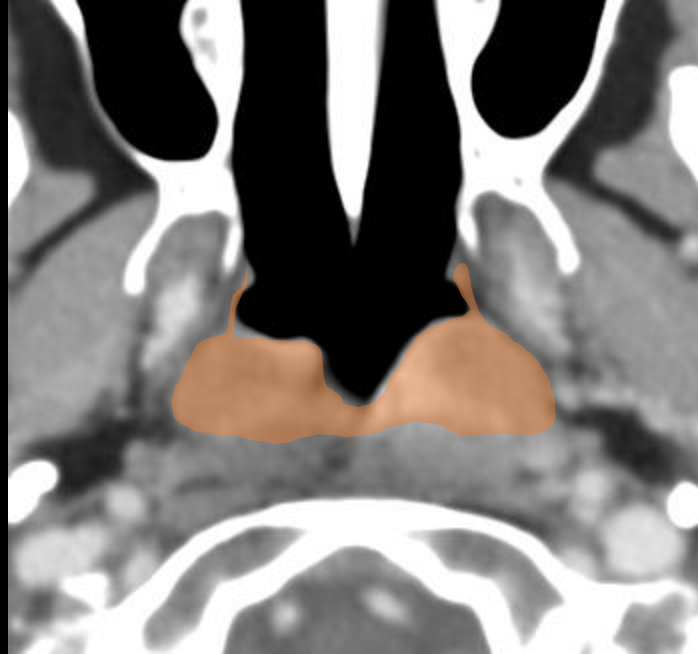

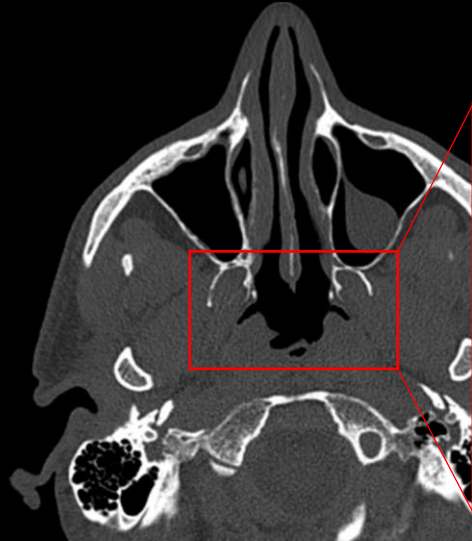

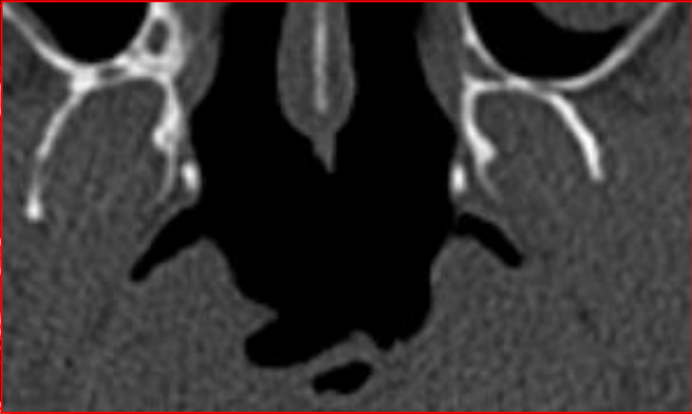

Pharynx



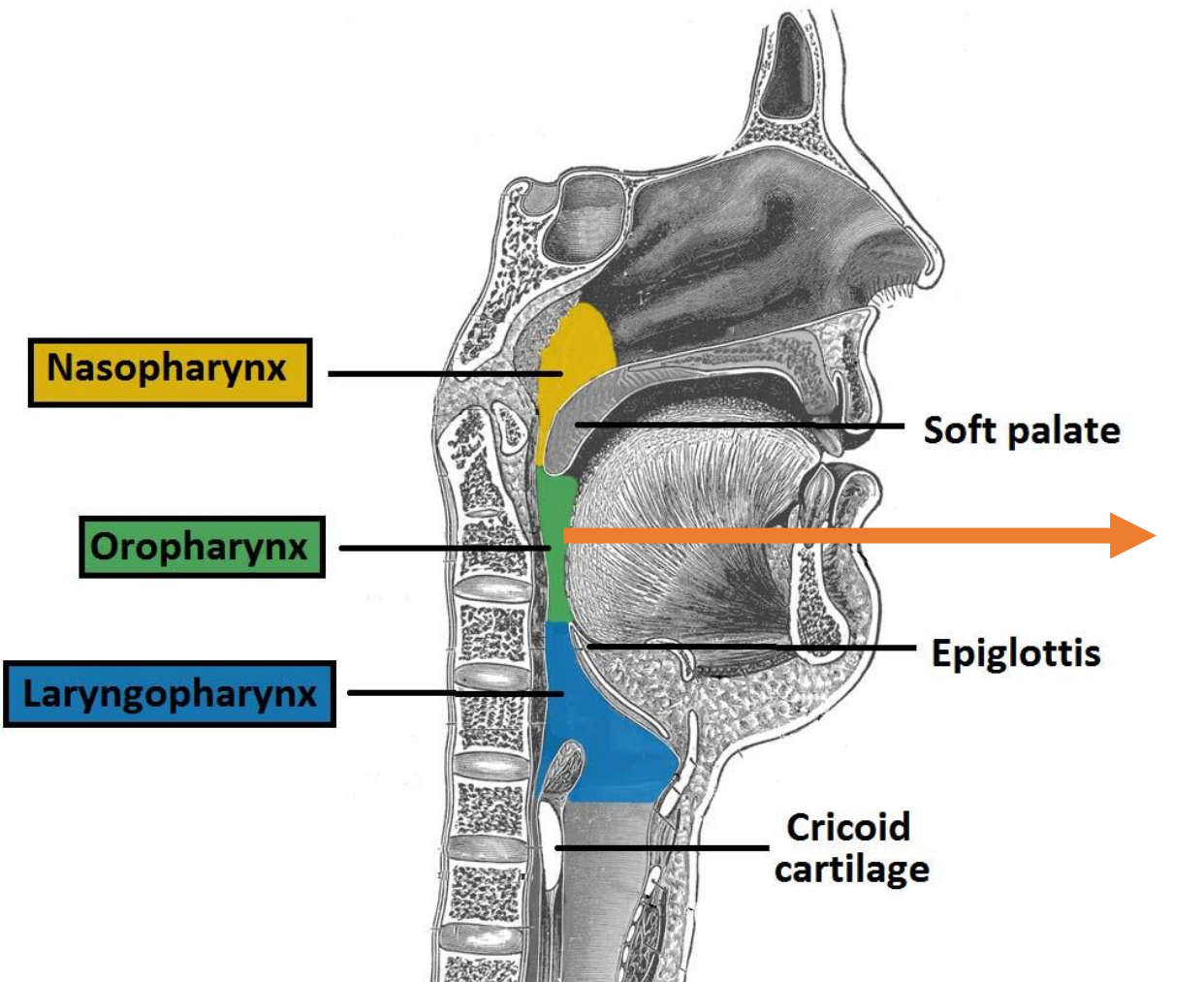

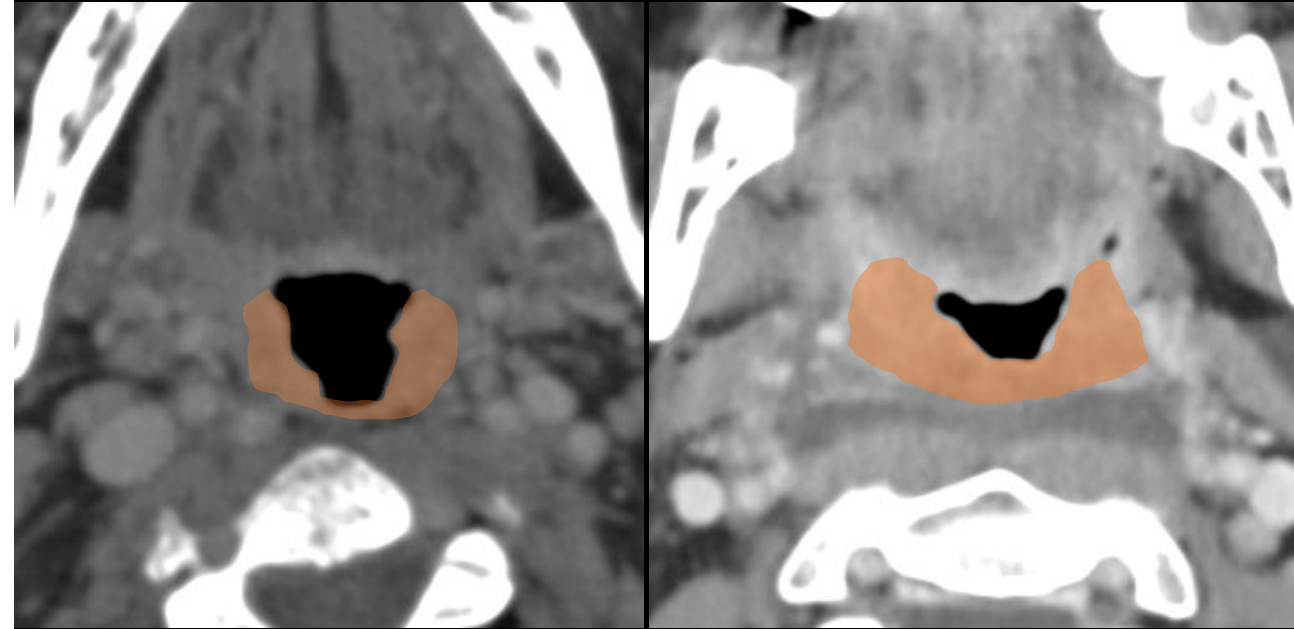

Tonsils



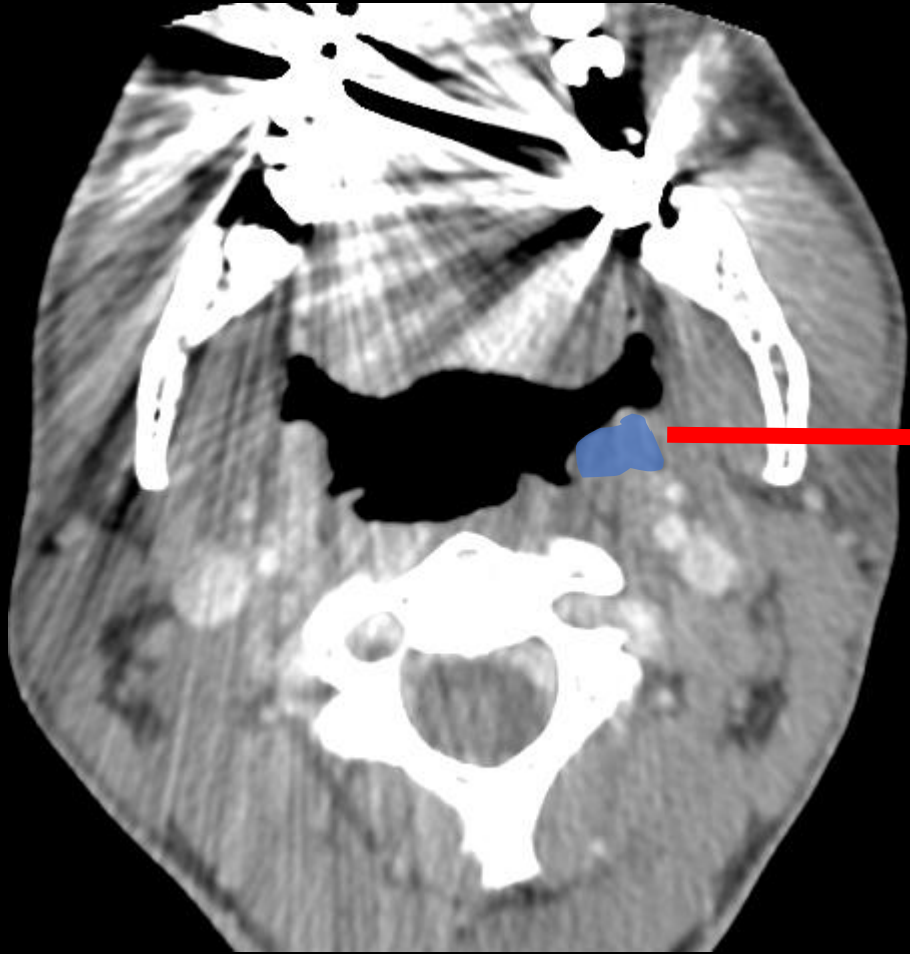

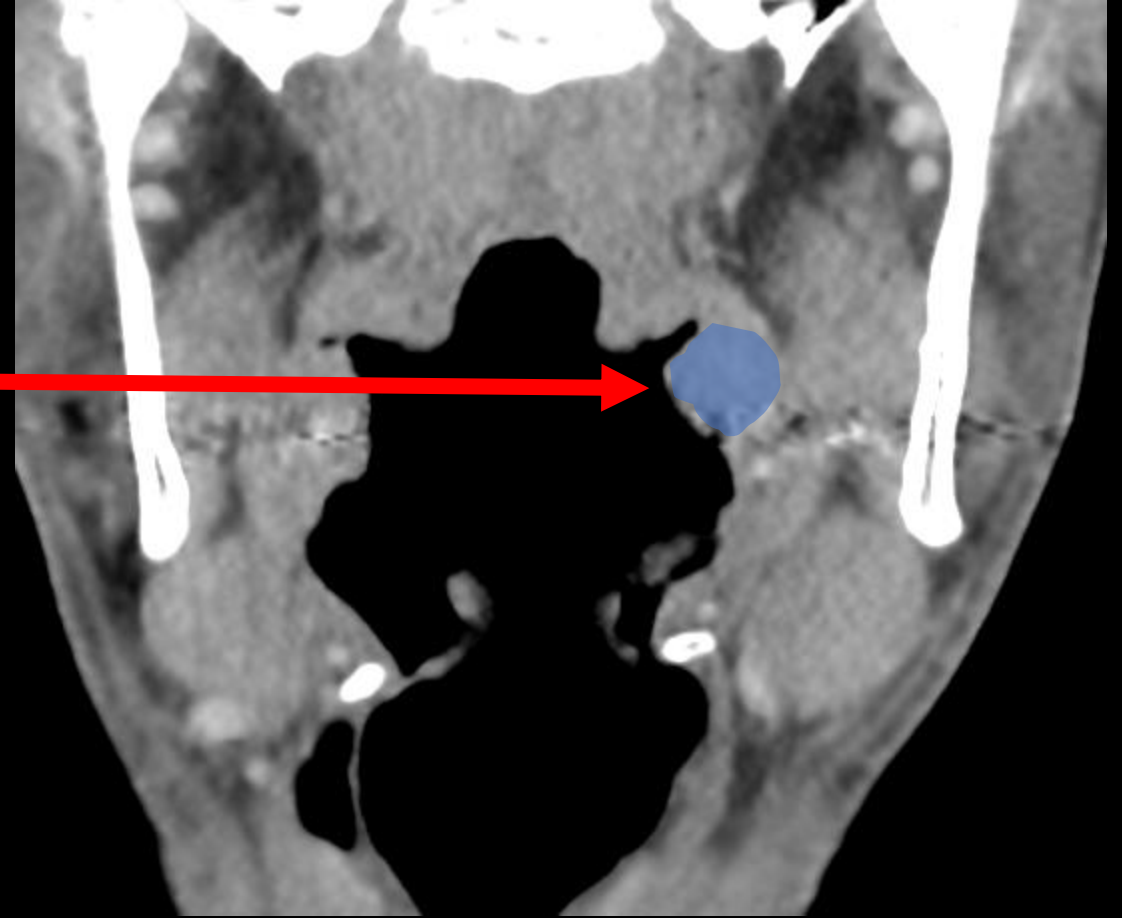

Tonsils



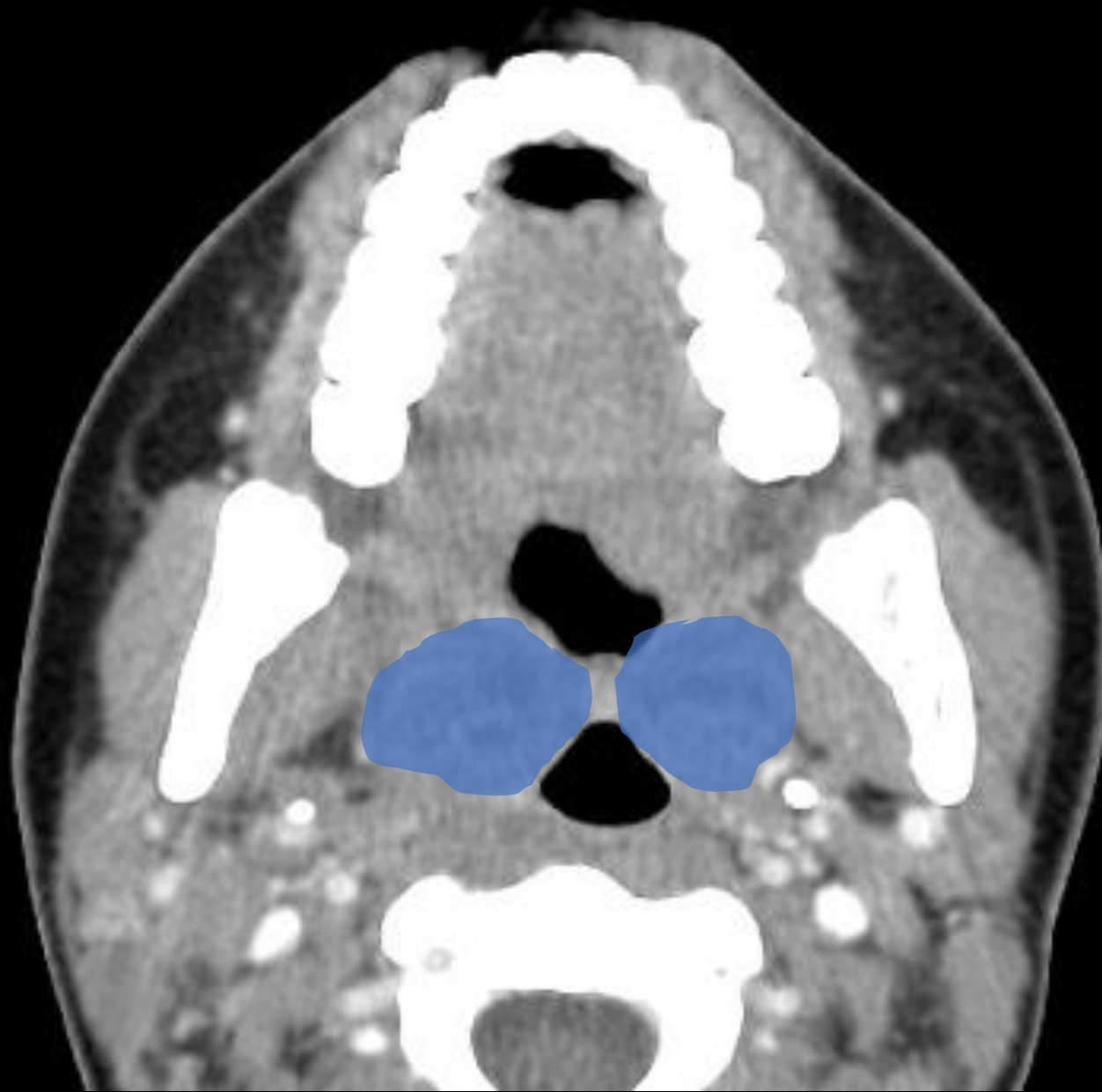

Peritonsillar Abscess



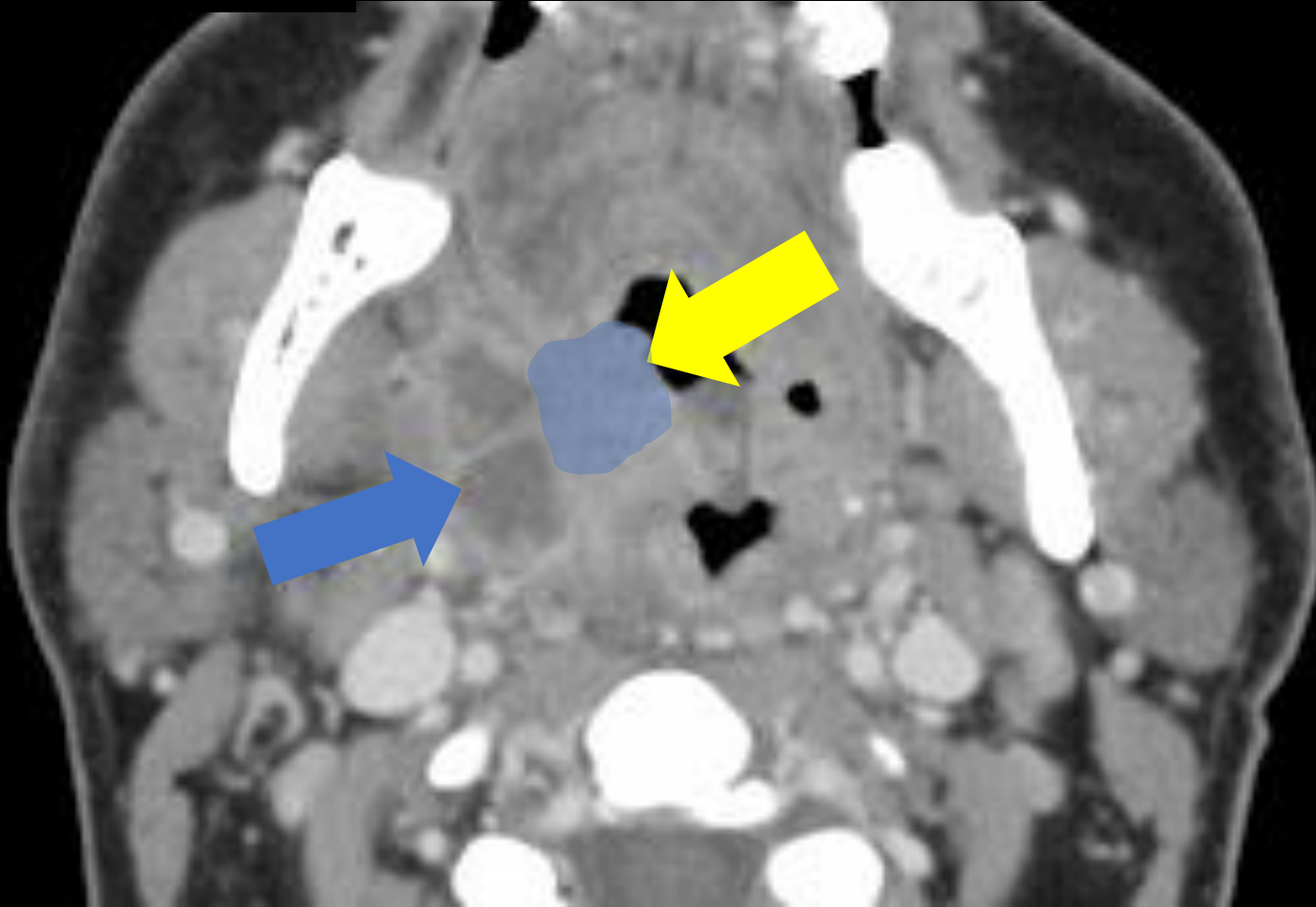

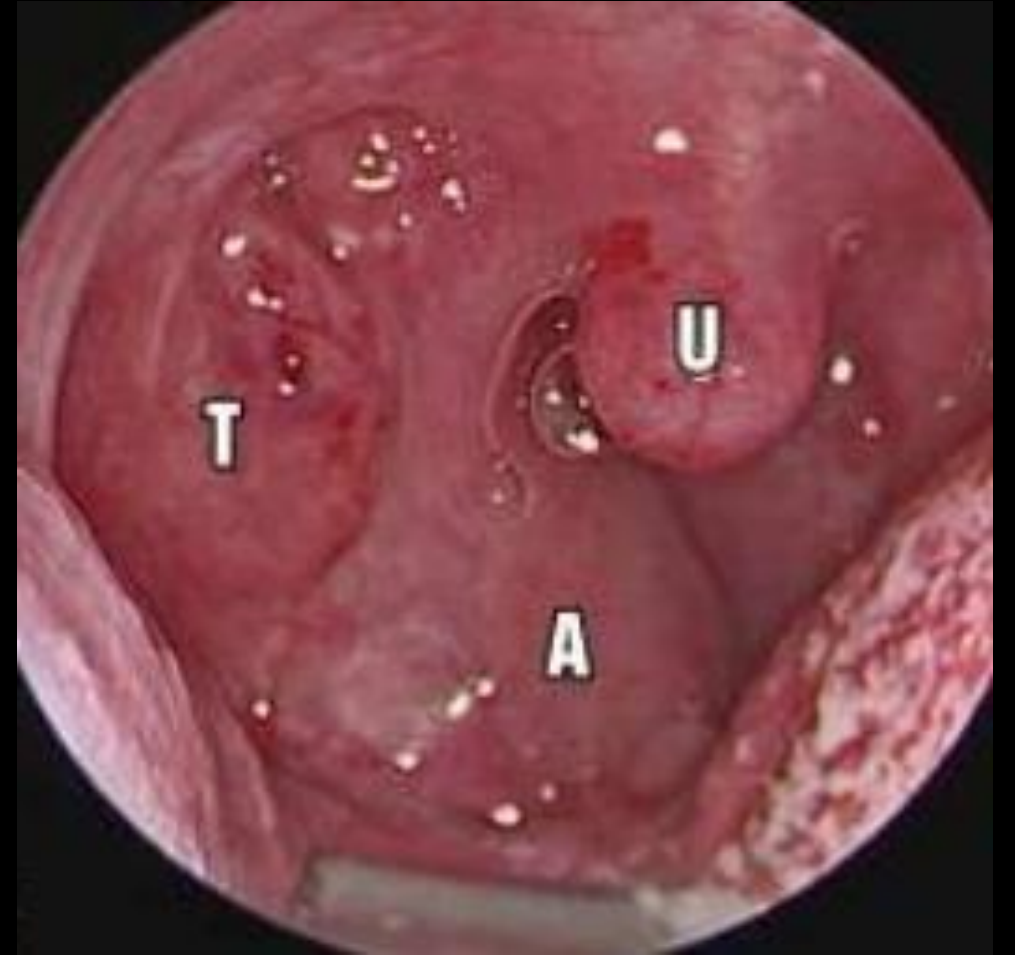

Tonsillar Abscess



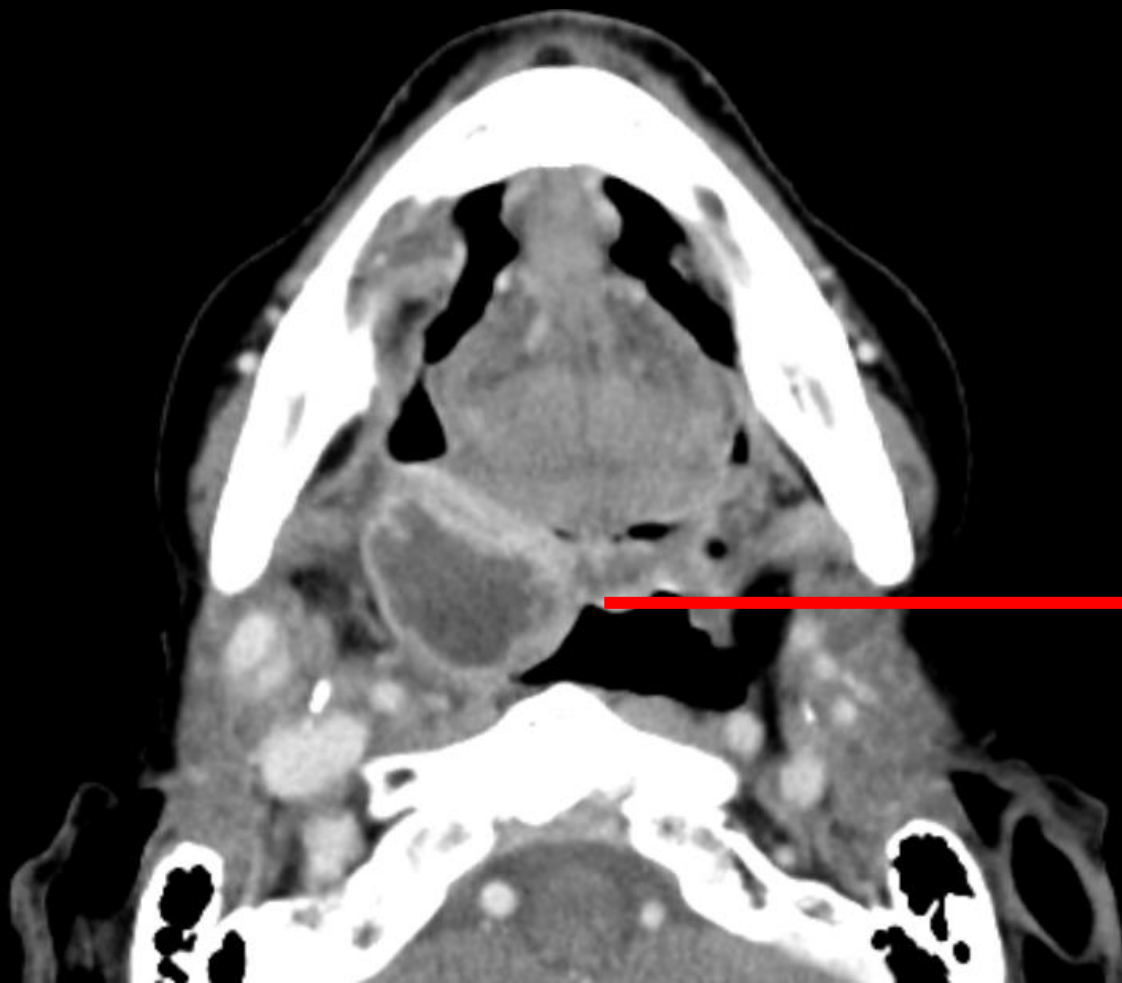

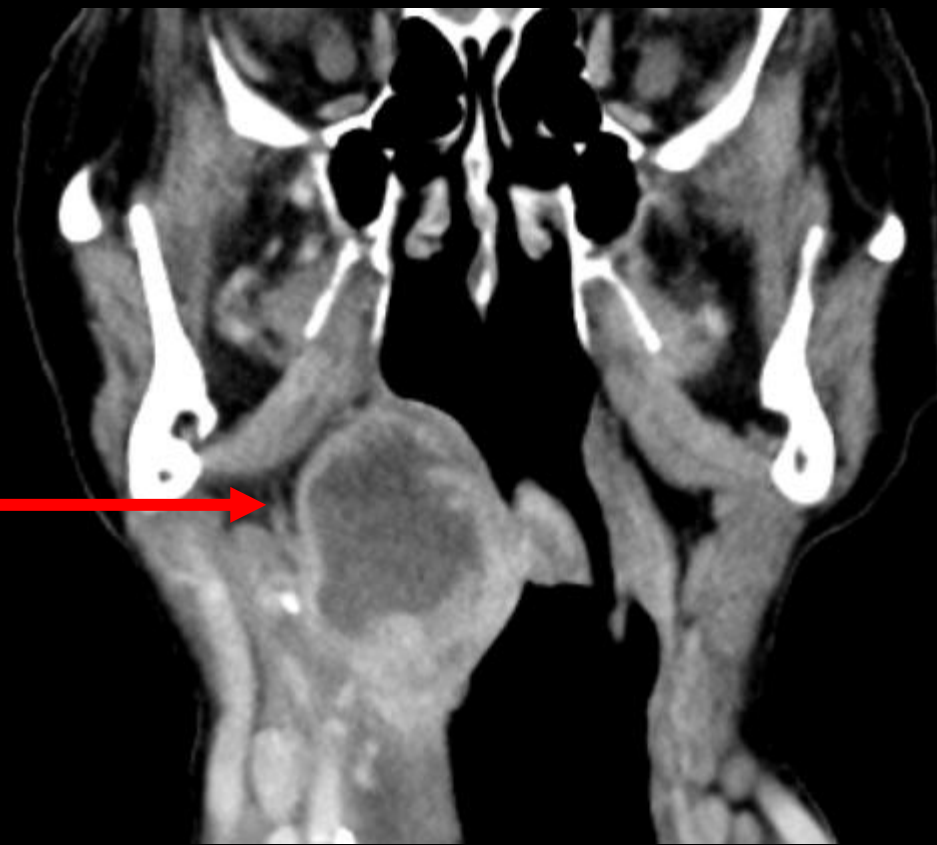

Carotid Artery



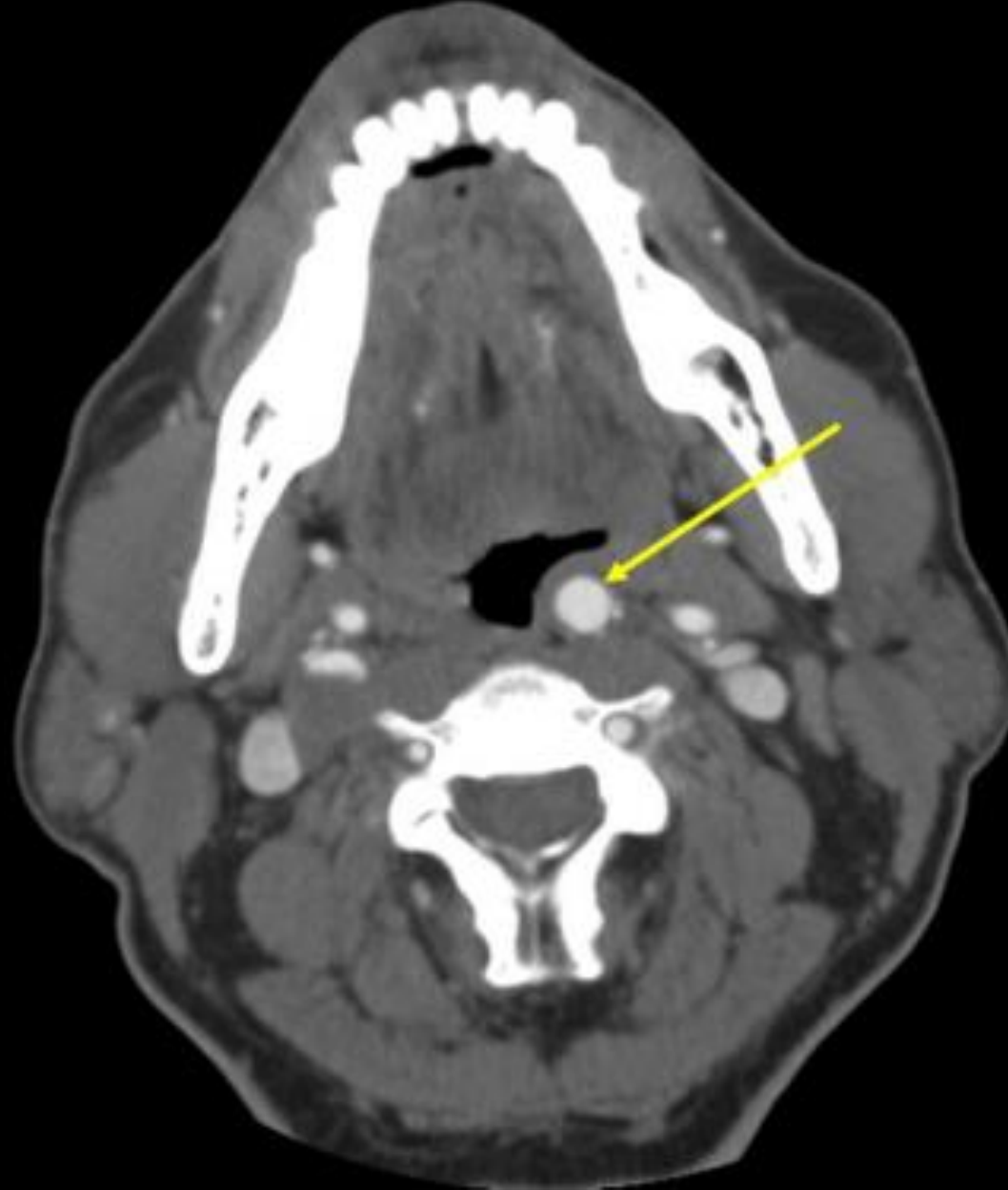

"Kissing Carotids"



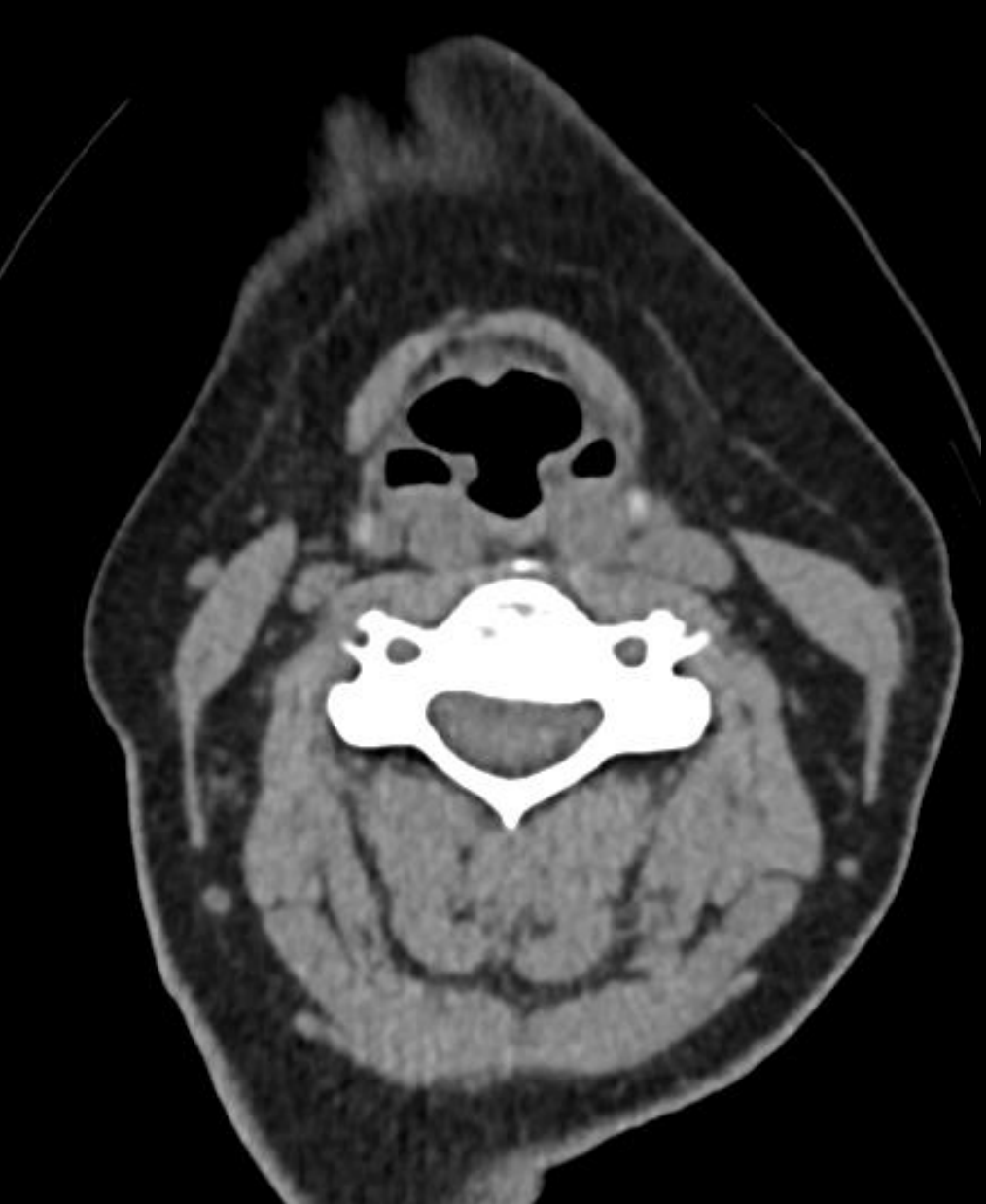

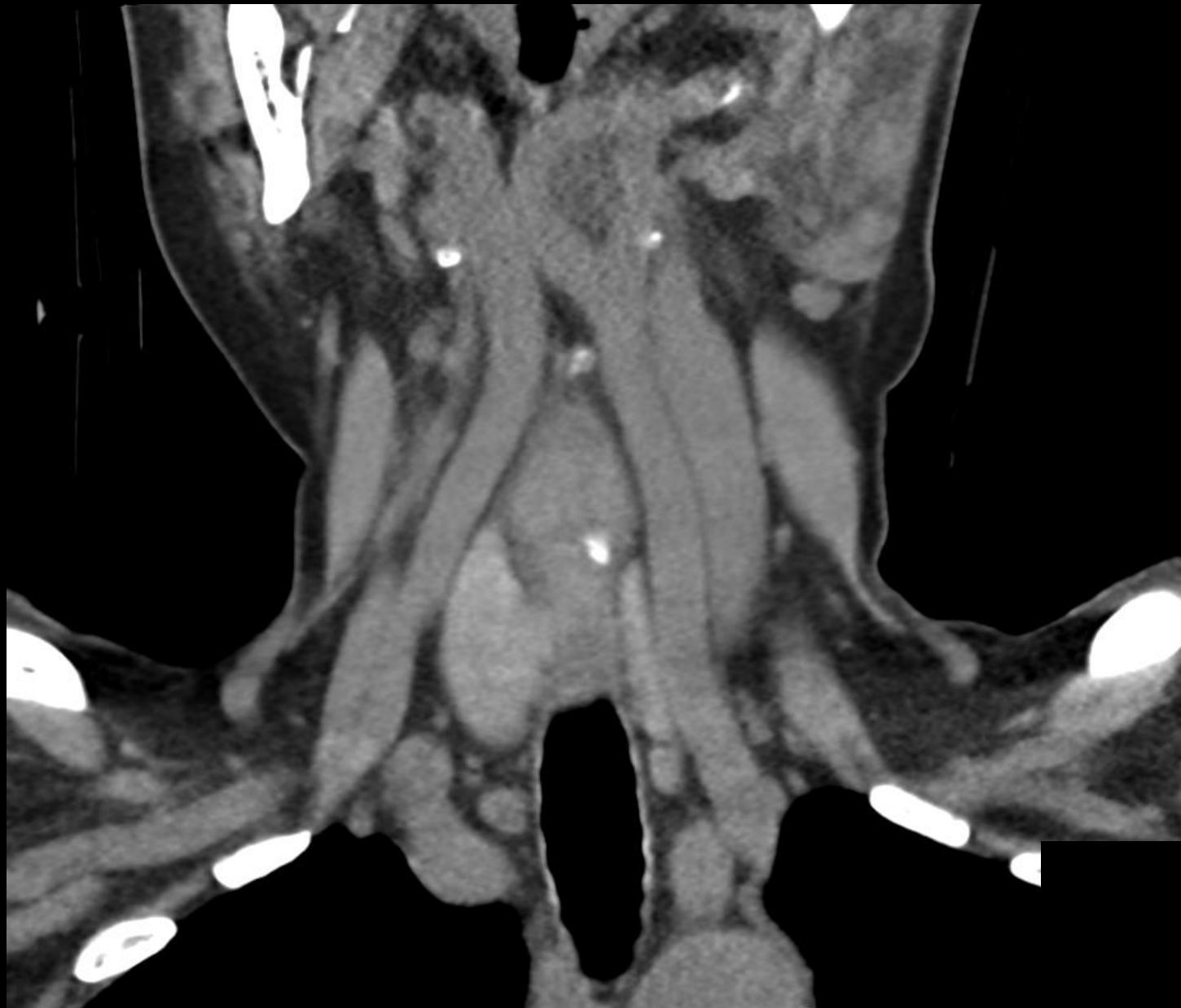

Pharynx



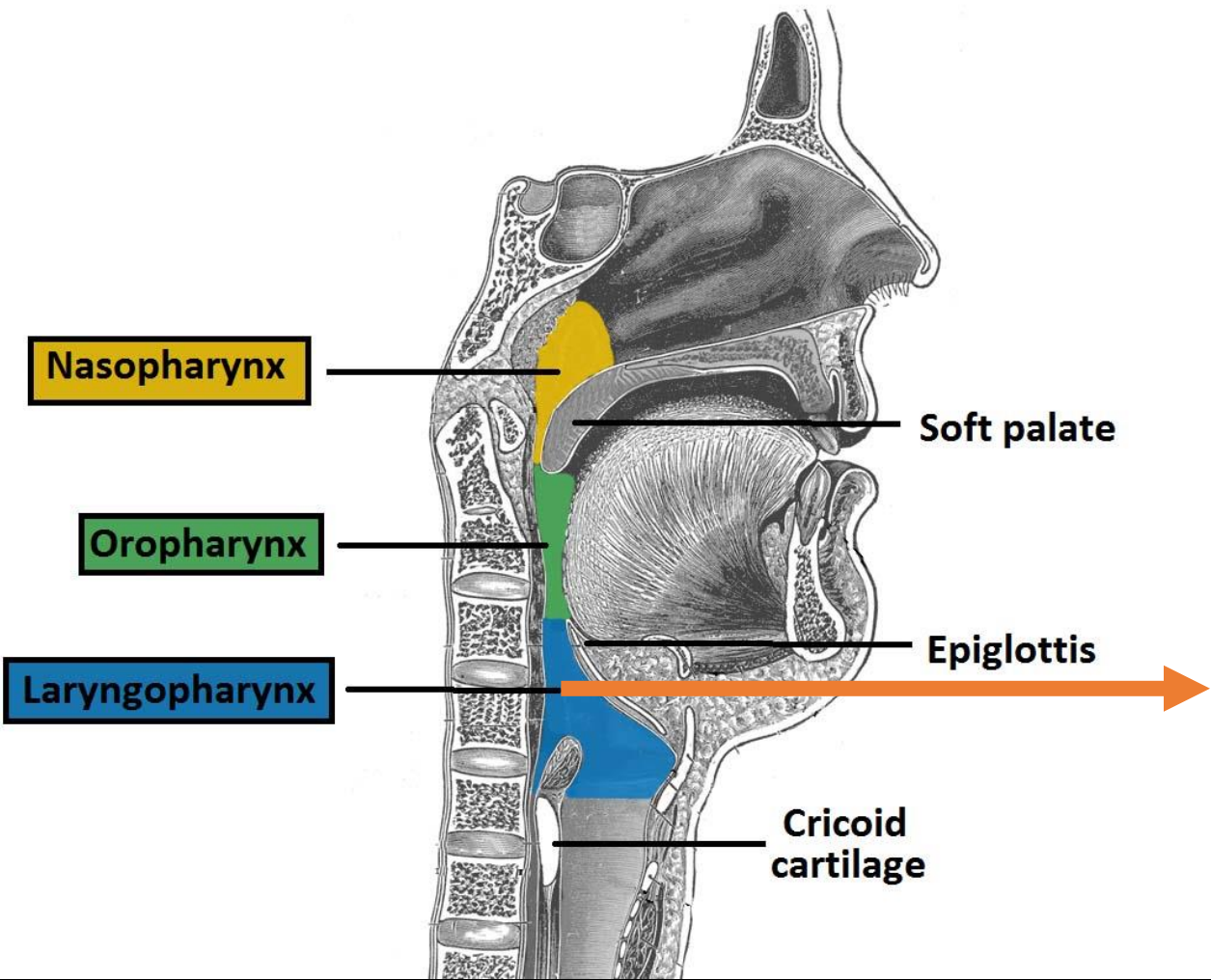

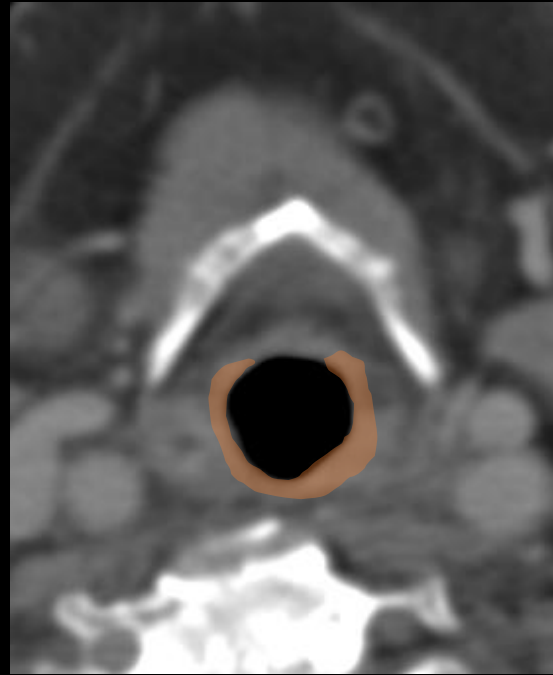

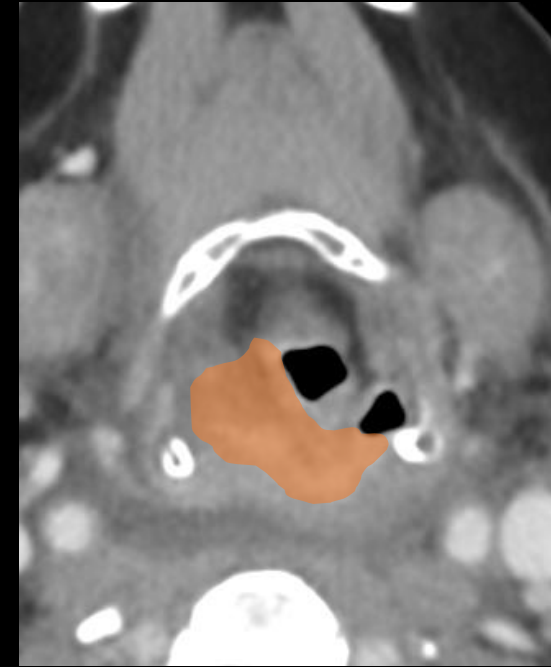

Epiglottitis



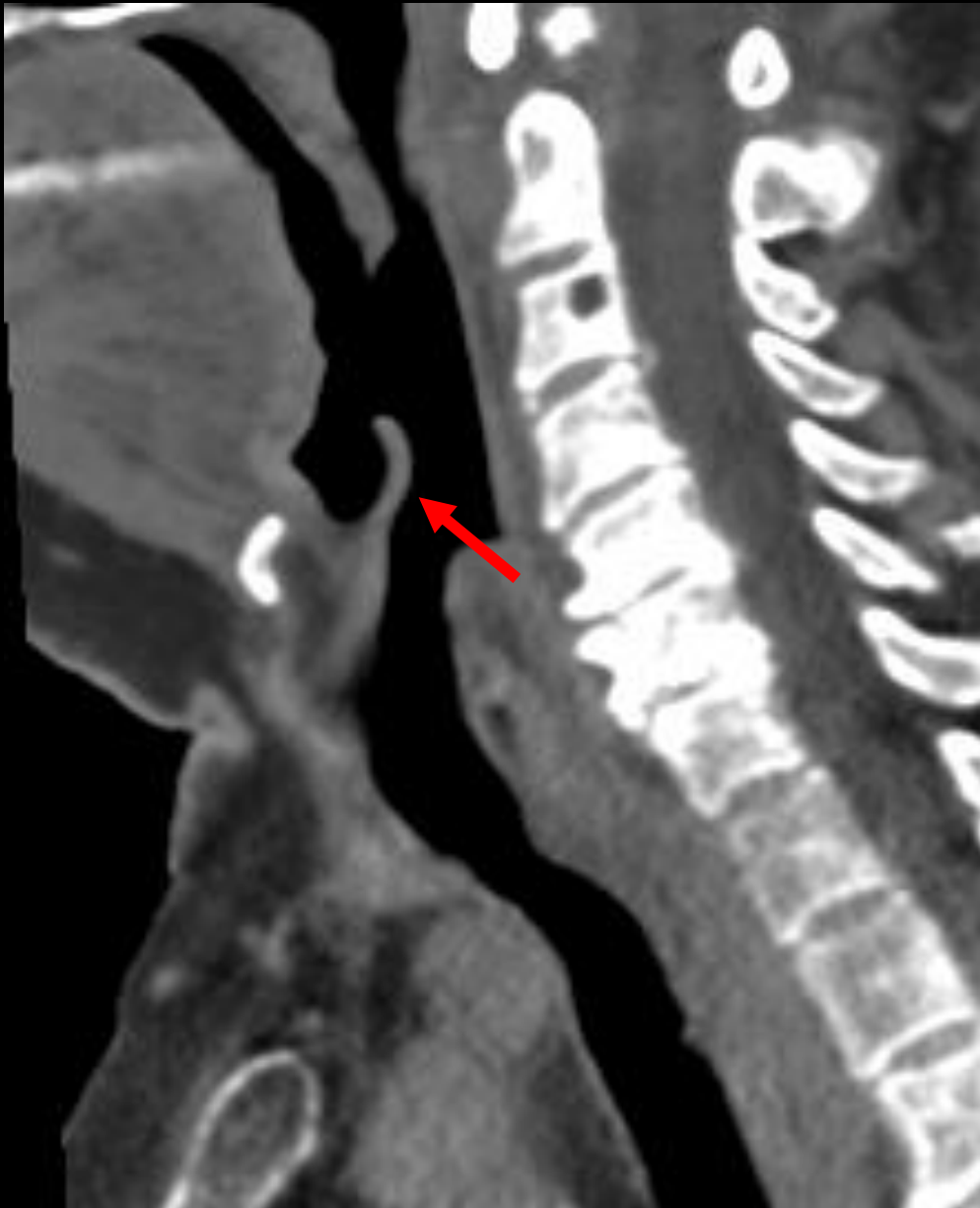

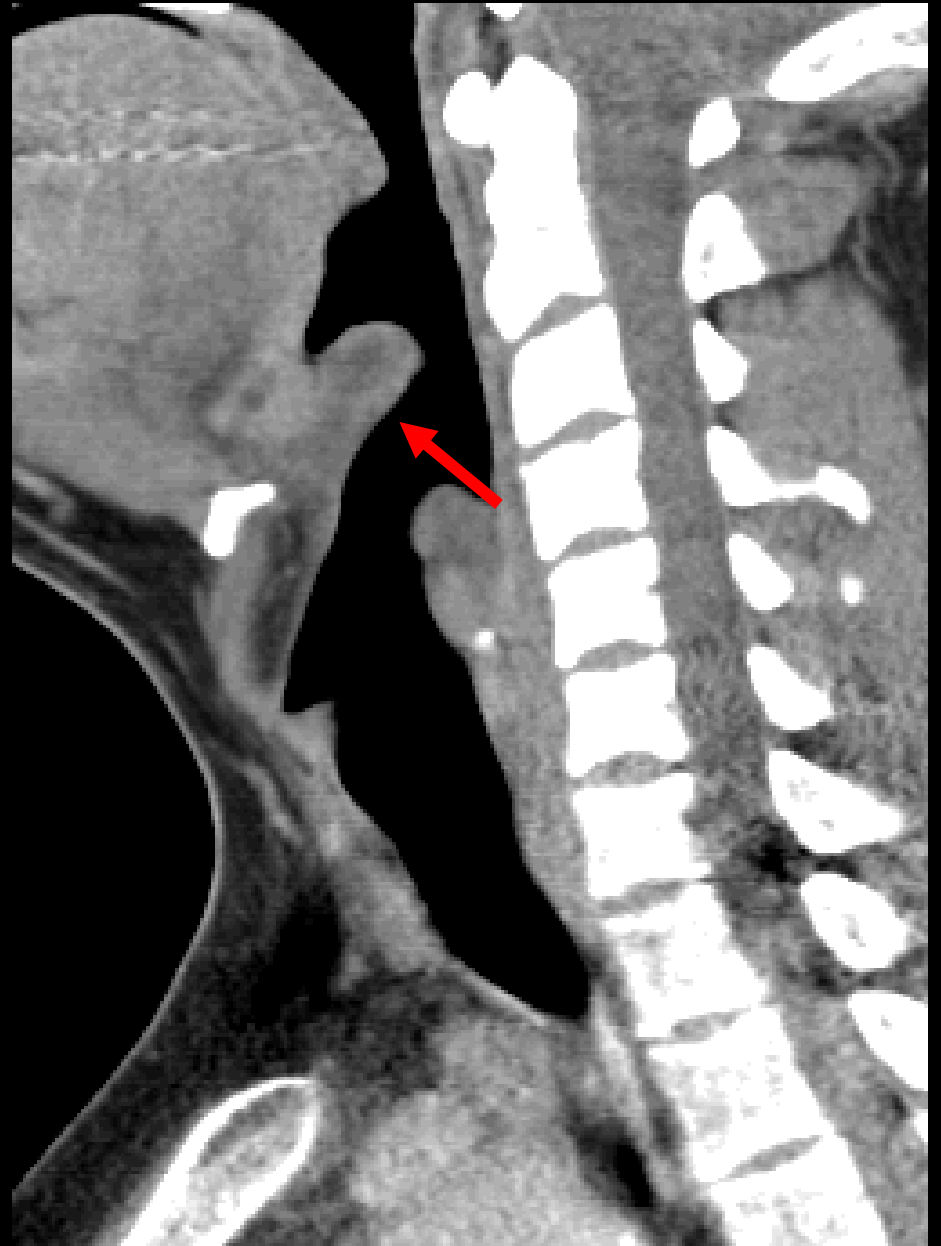

Epiglottitis



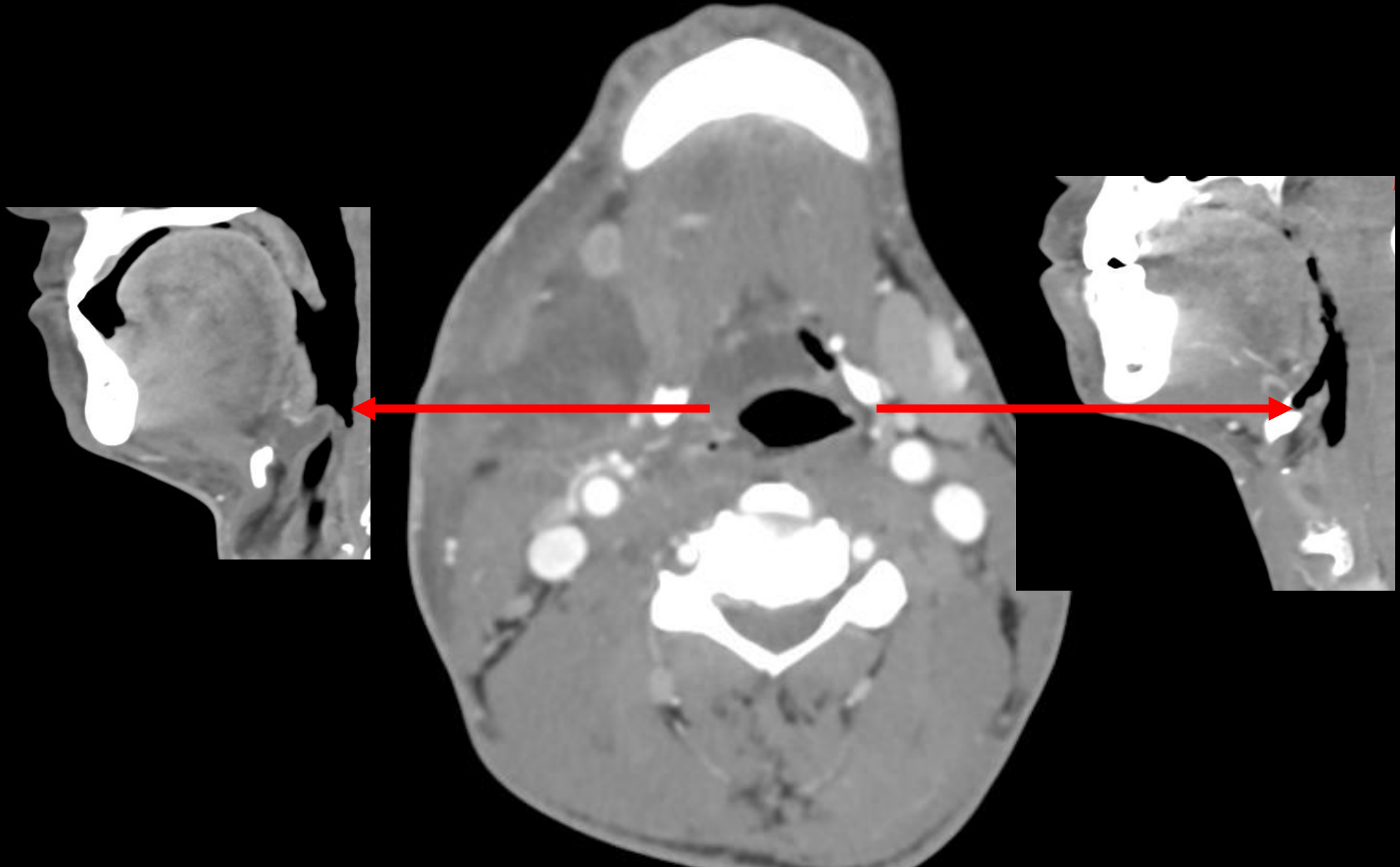

Aryepiglottic Fold



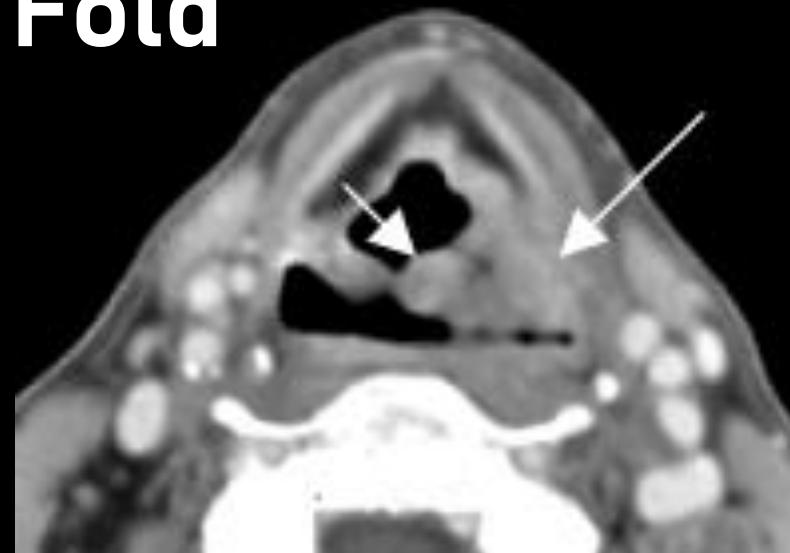

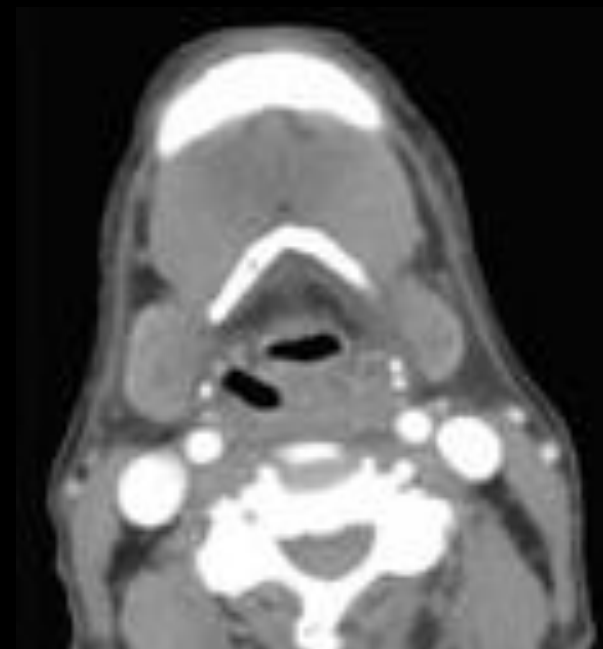

Aryepiglottic fold

Pyriform sinus

b



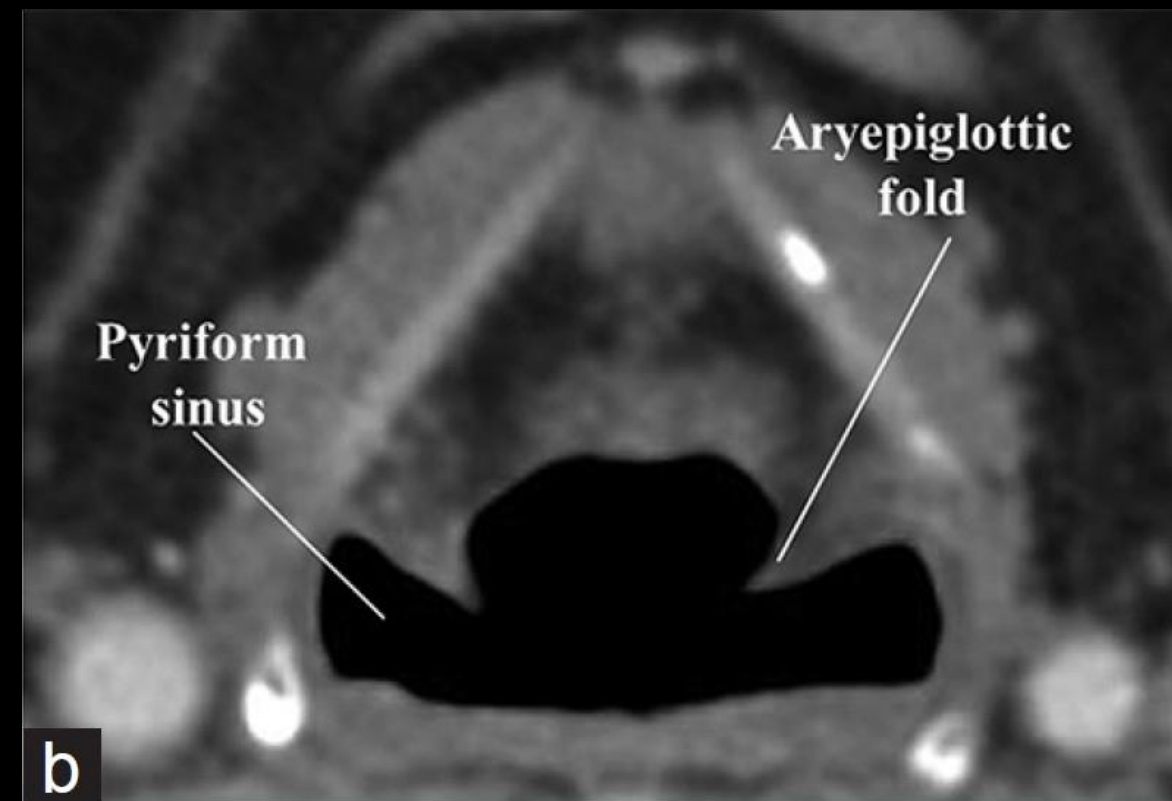

Parapharyngeal Space



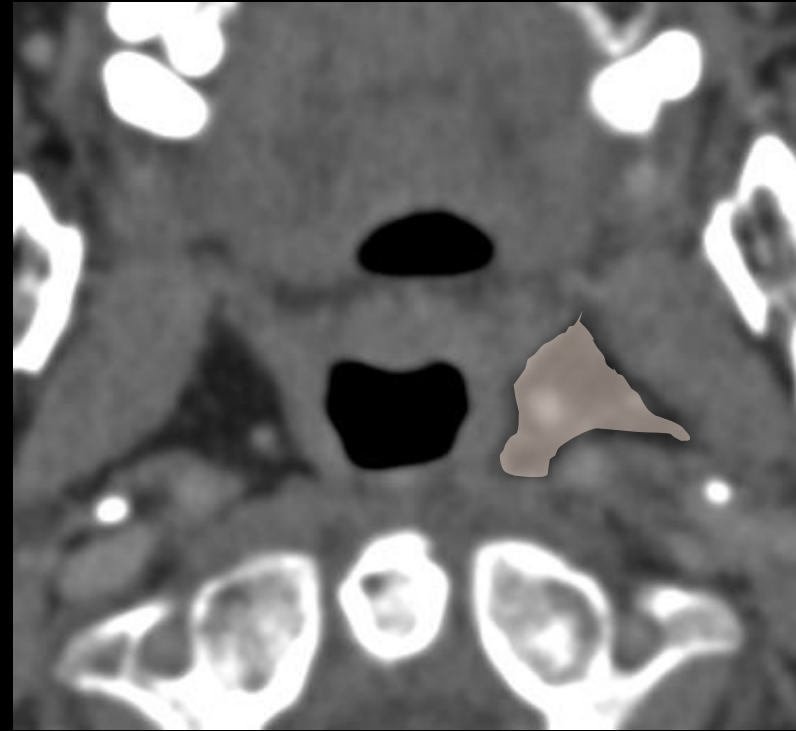

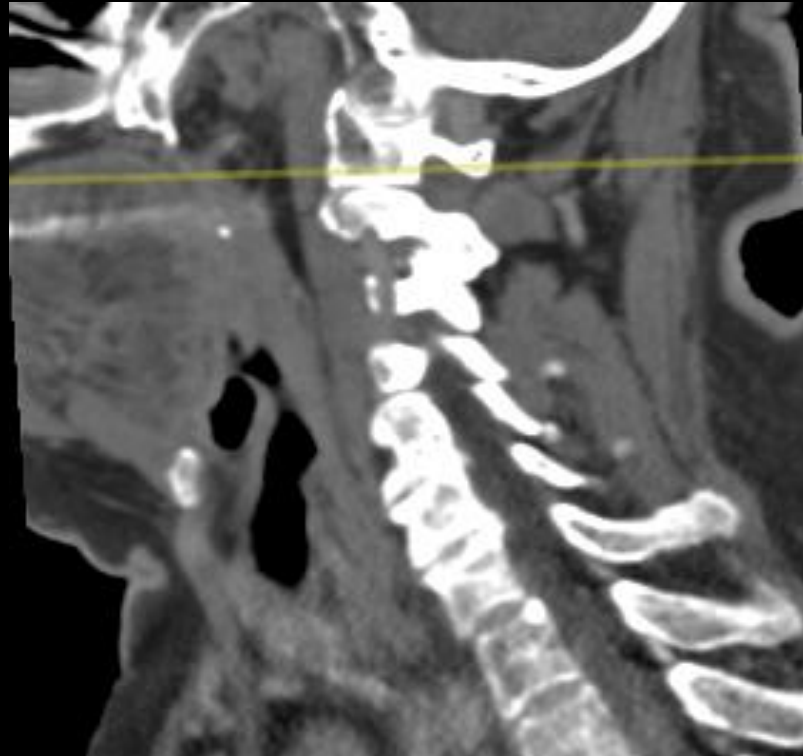

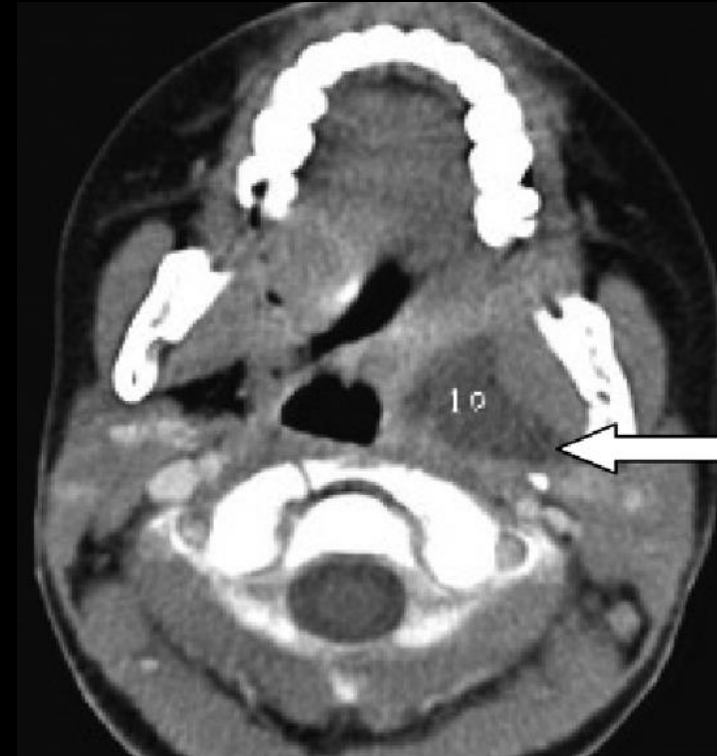

Retropharyngeal Space



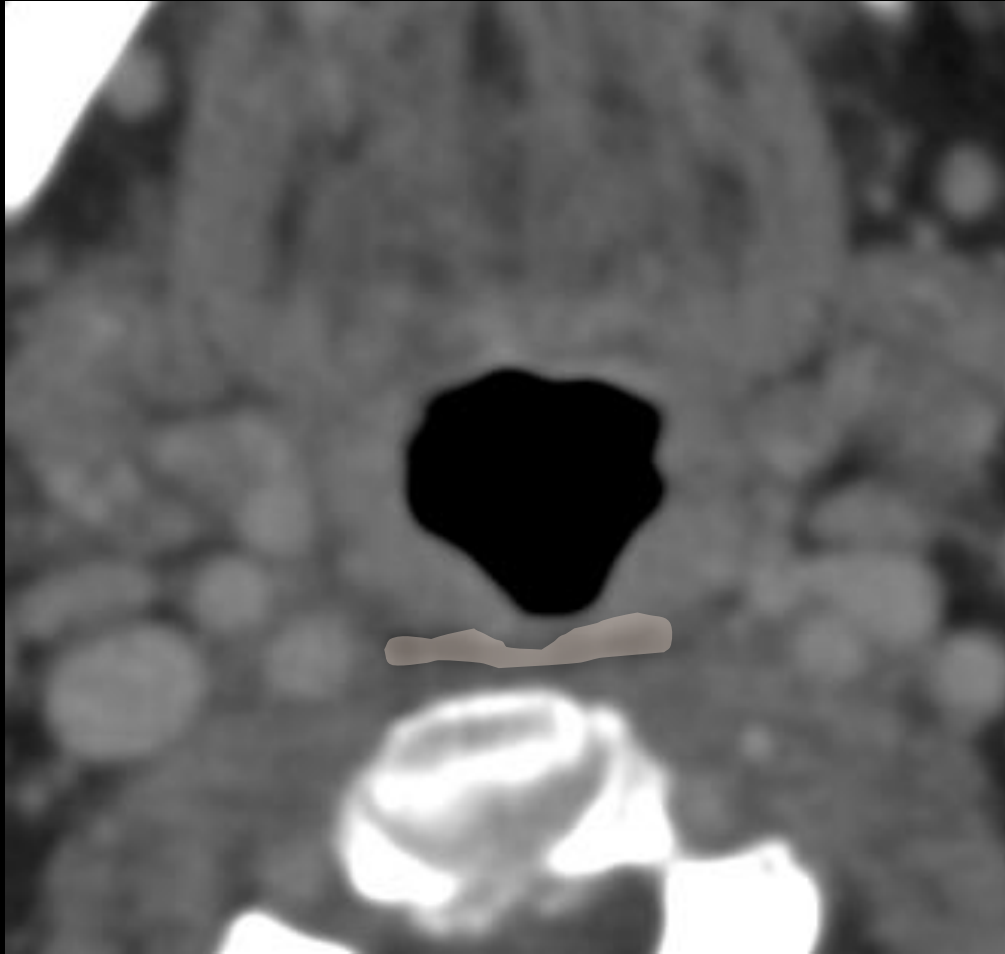

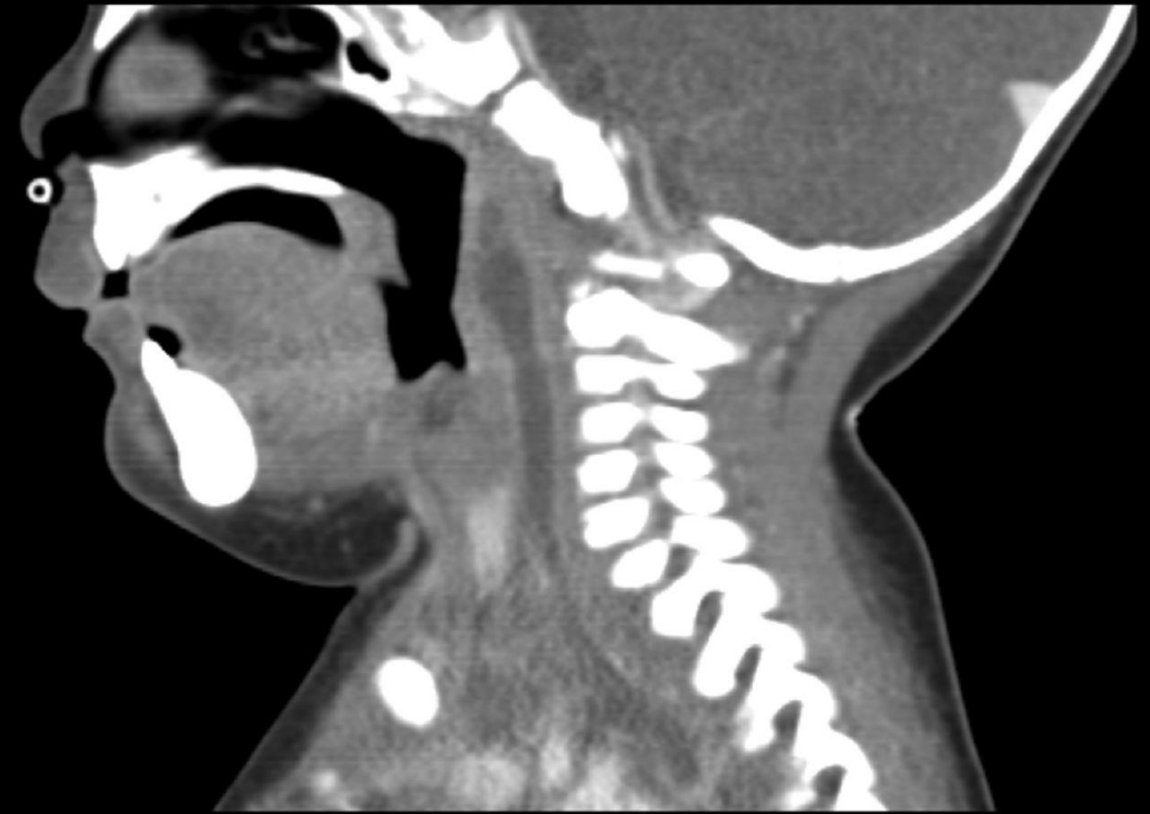

Retropharyngeal Abscess



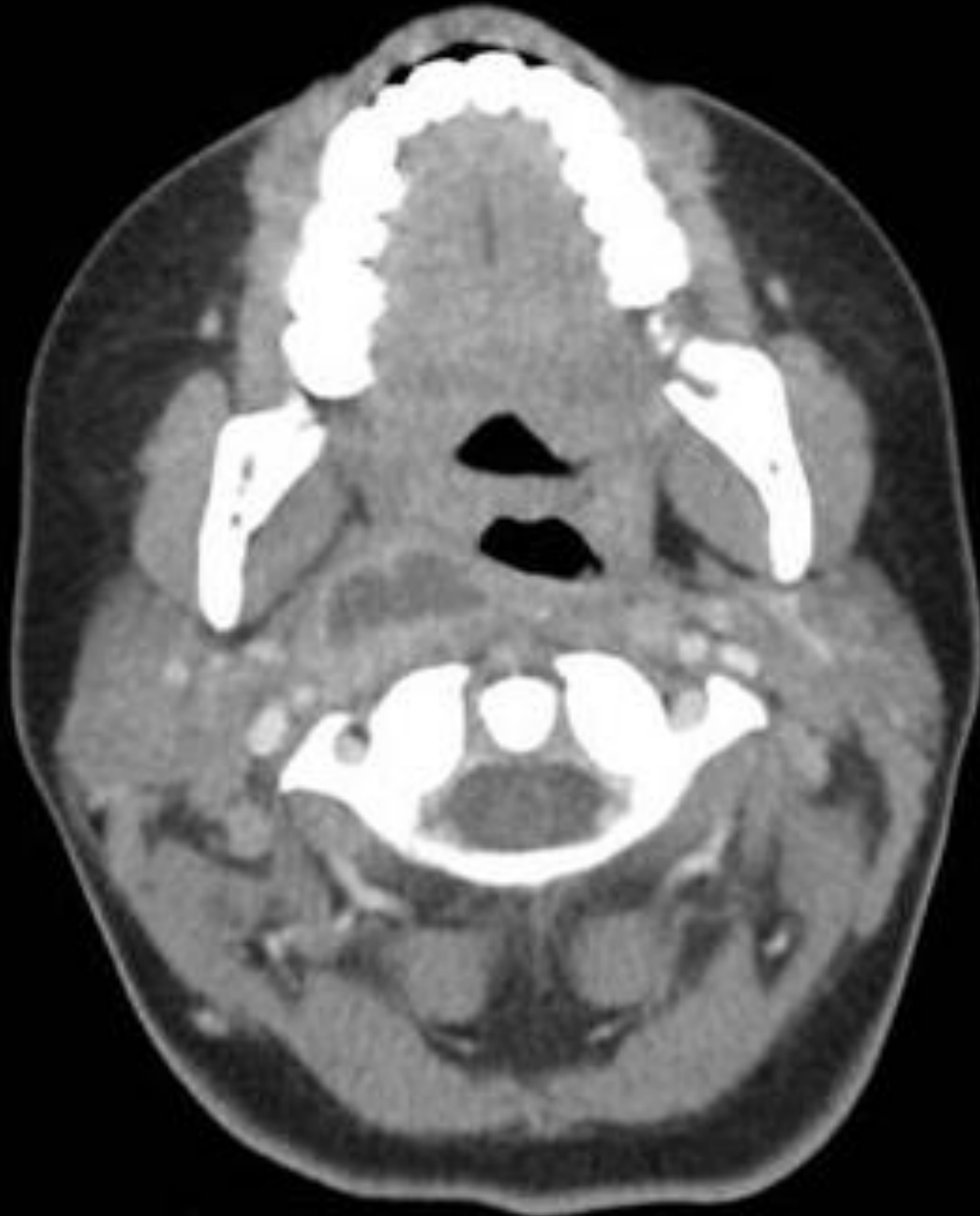

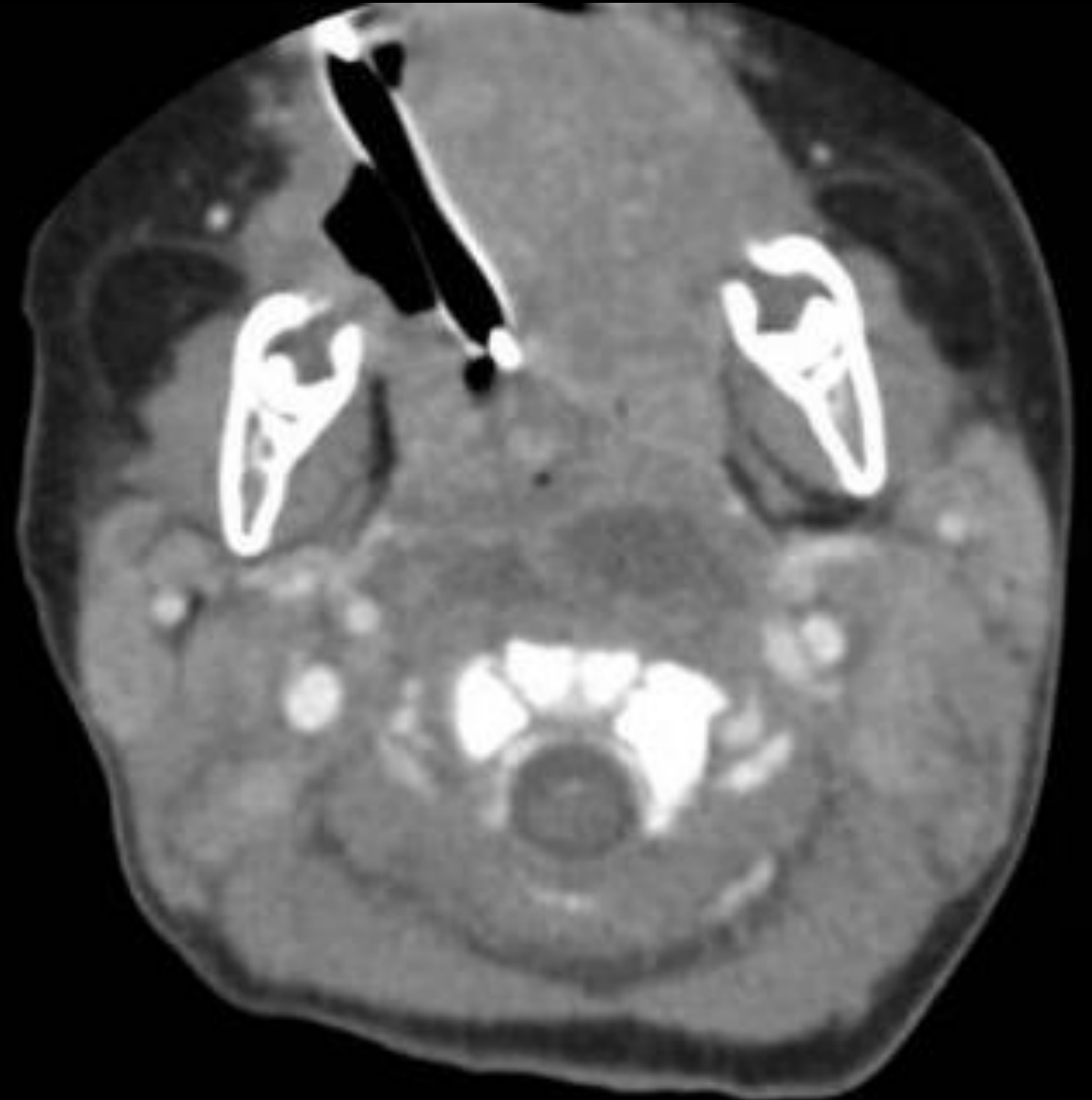

Prevertebral Space



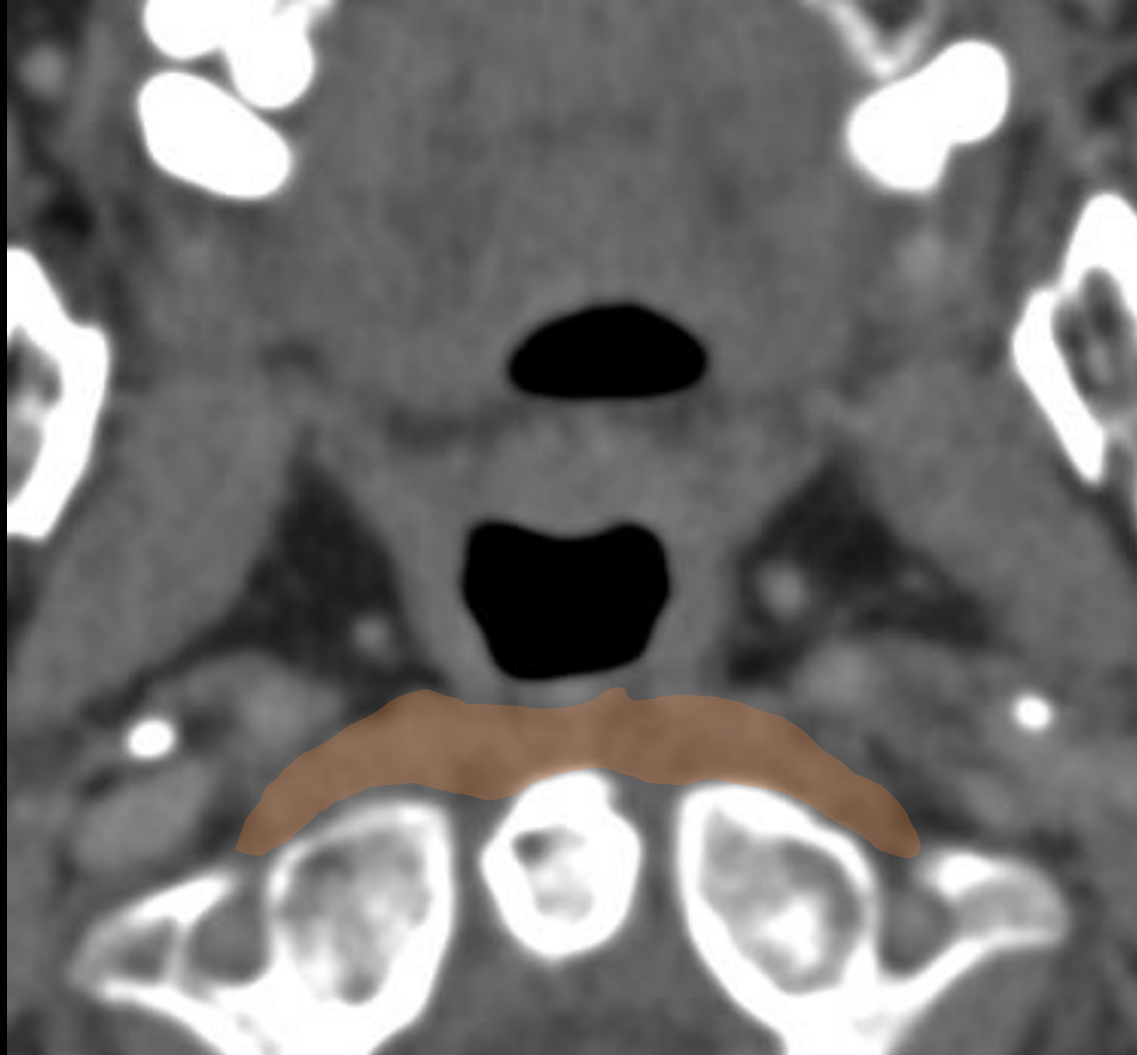

Prevertebral Haematomas



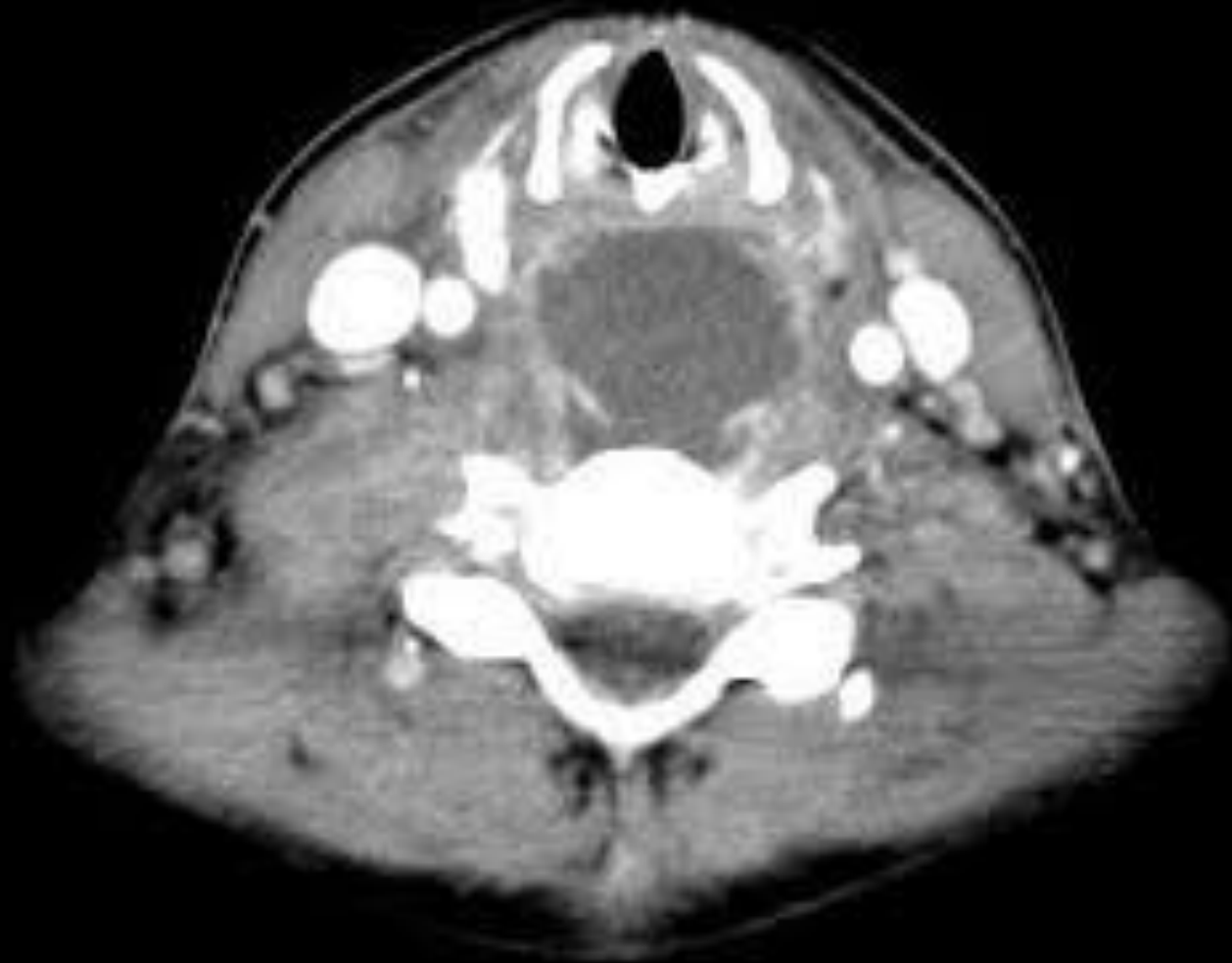

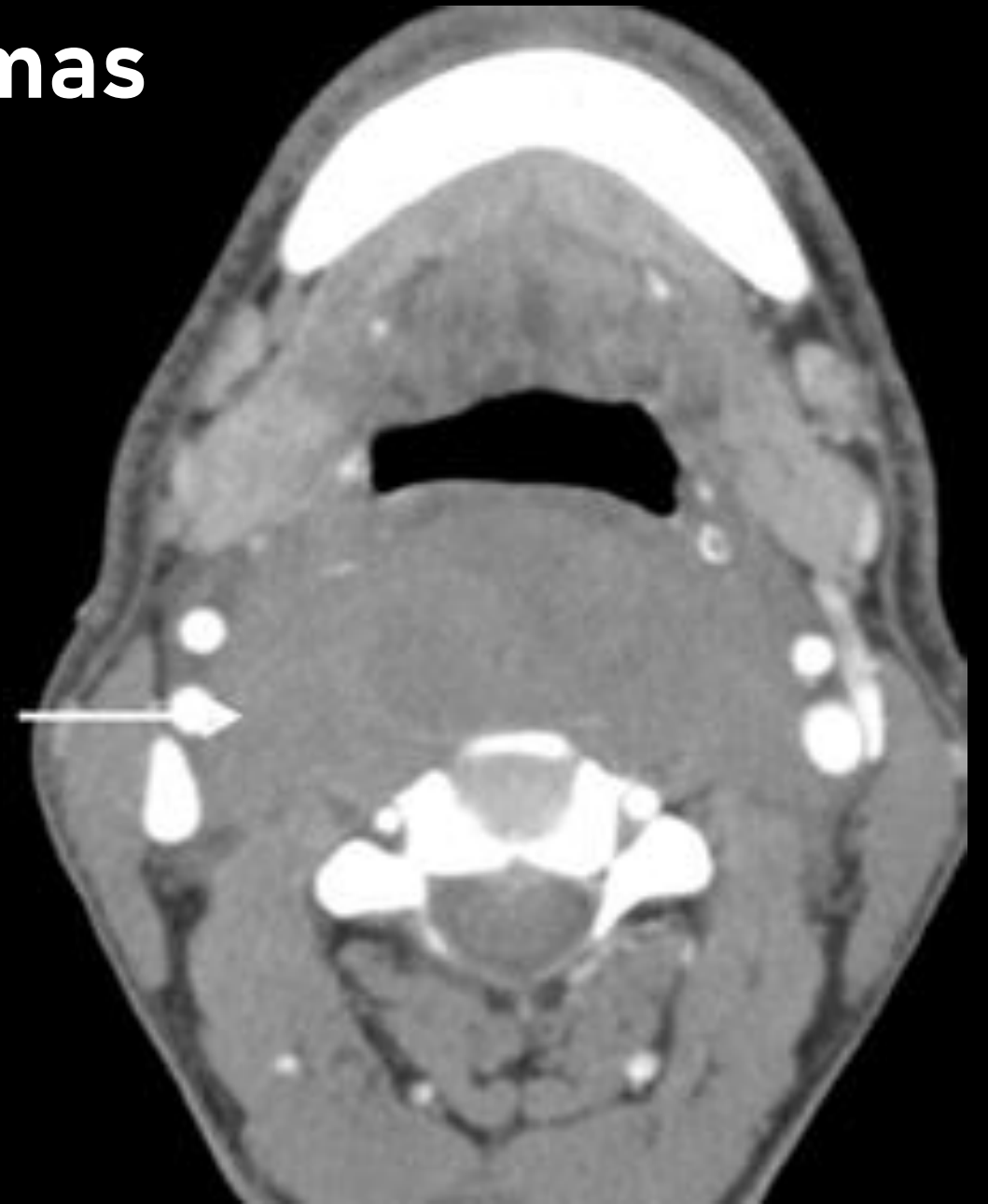

Masticator Space



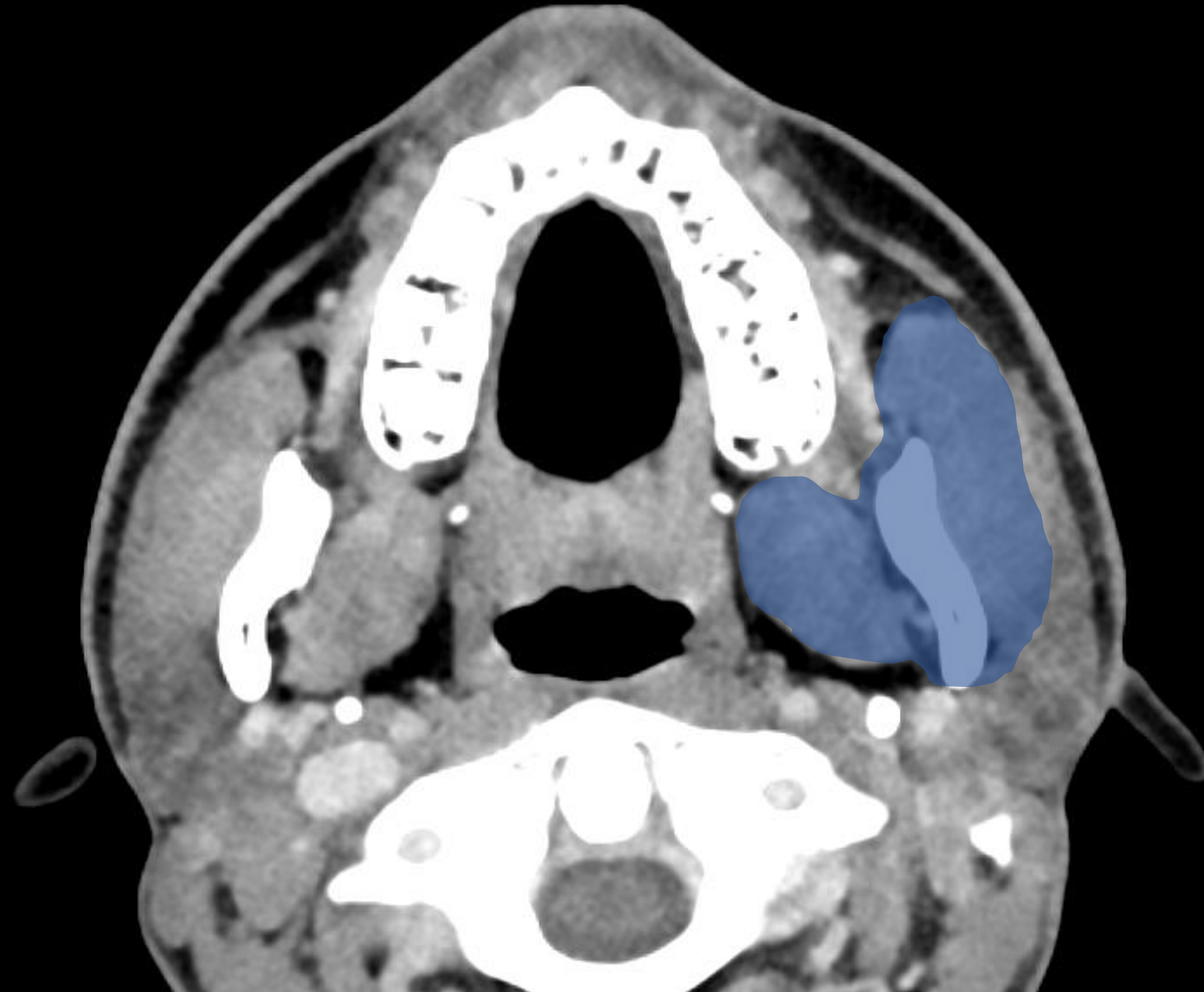

Masticator Space Abscesses



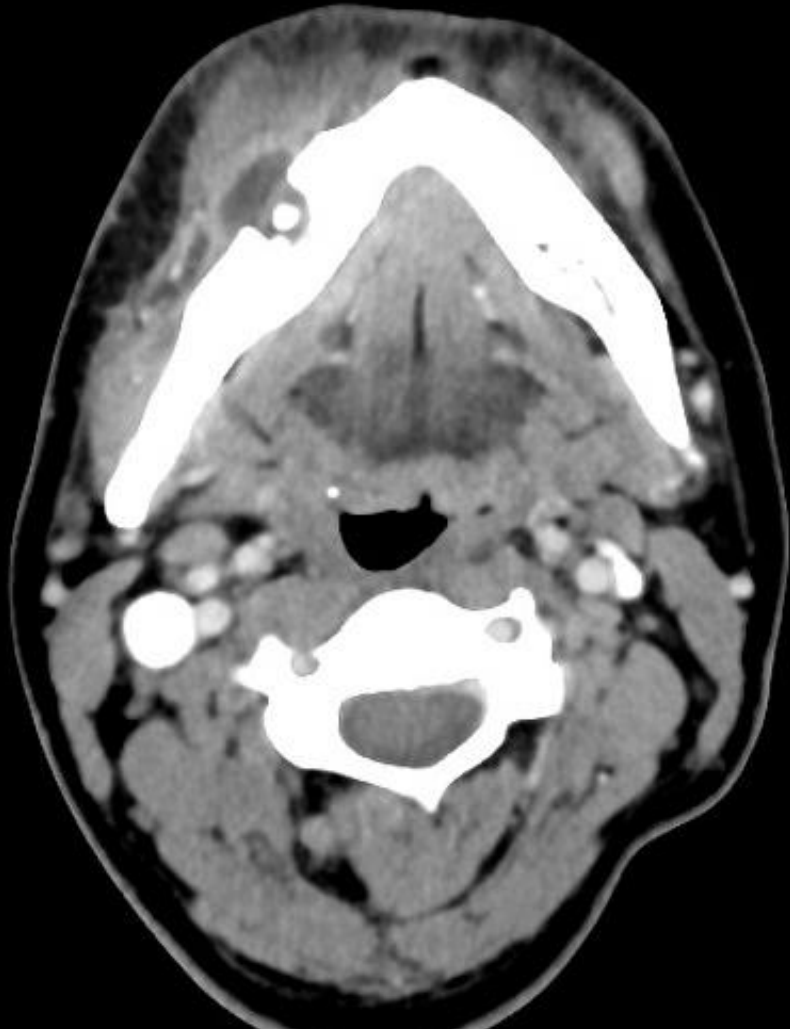

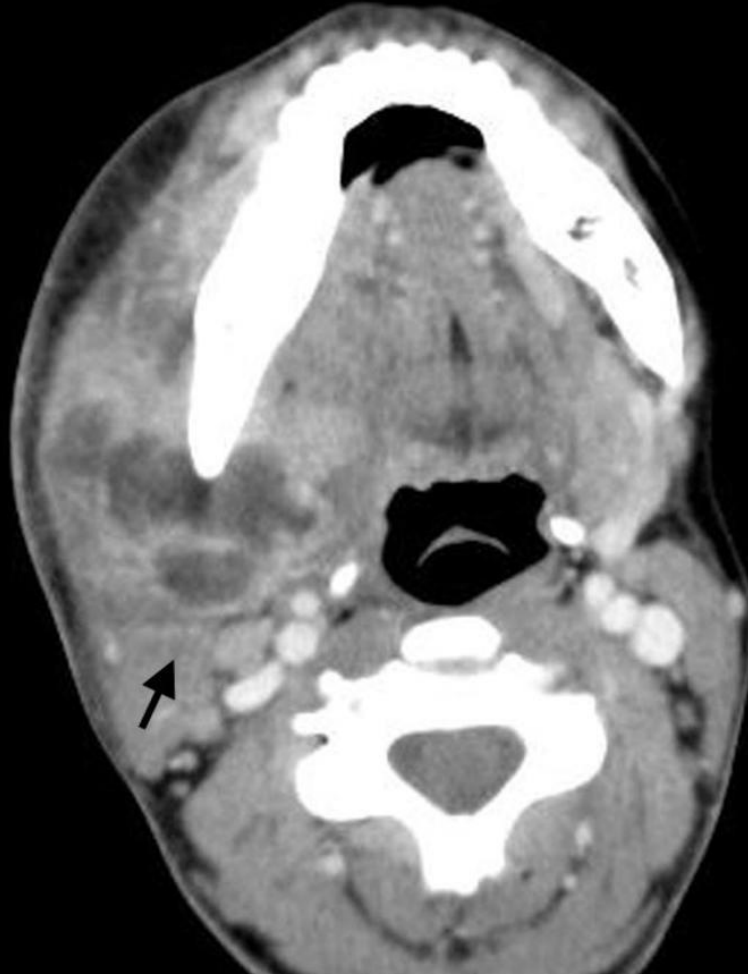

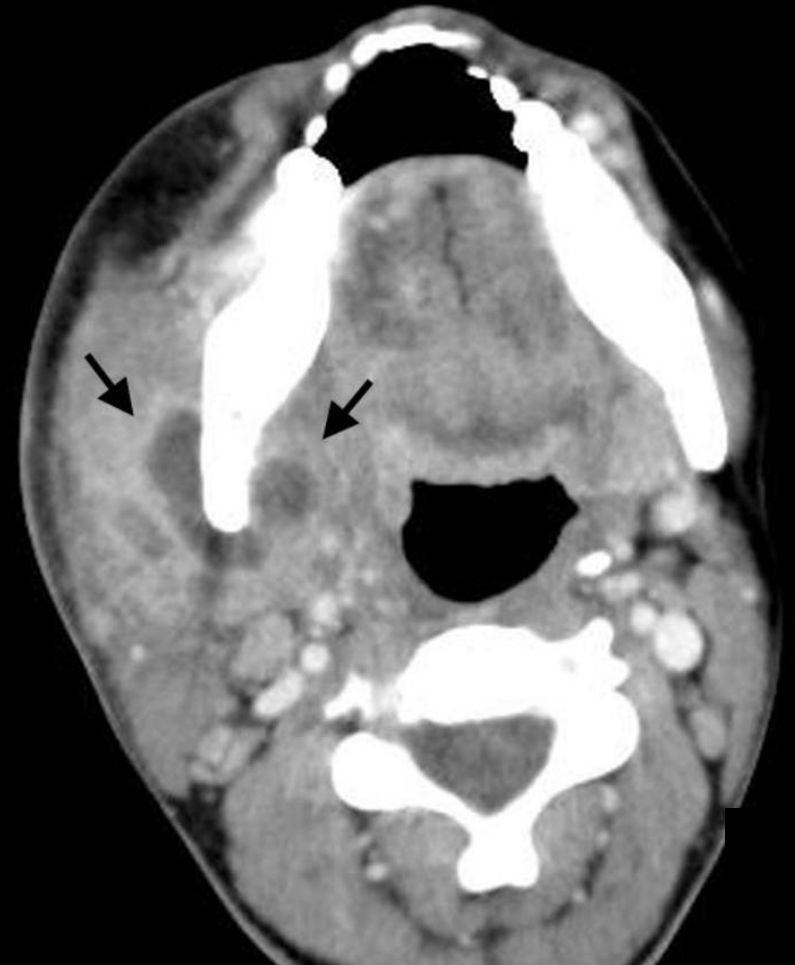

Parotid Space



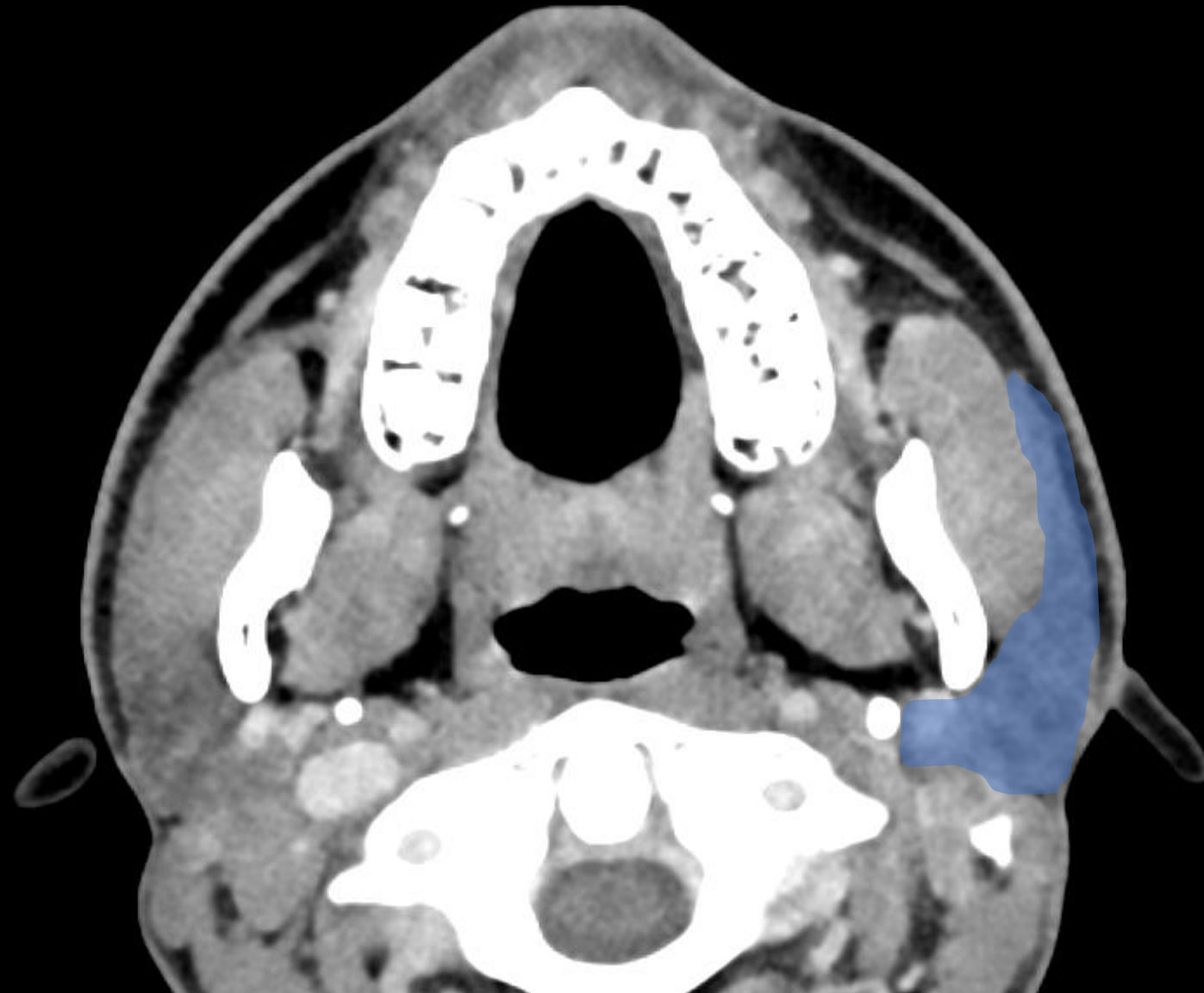

Submandibular Space



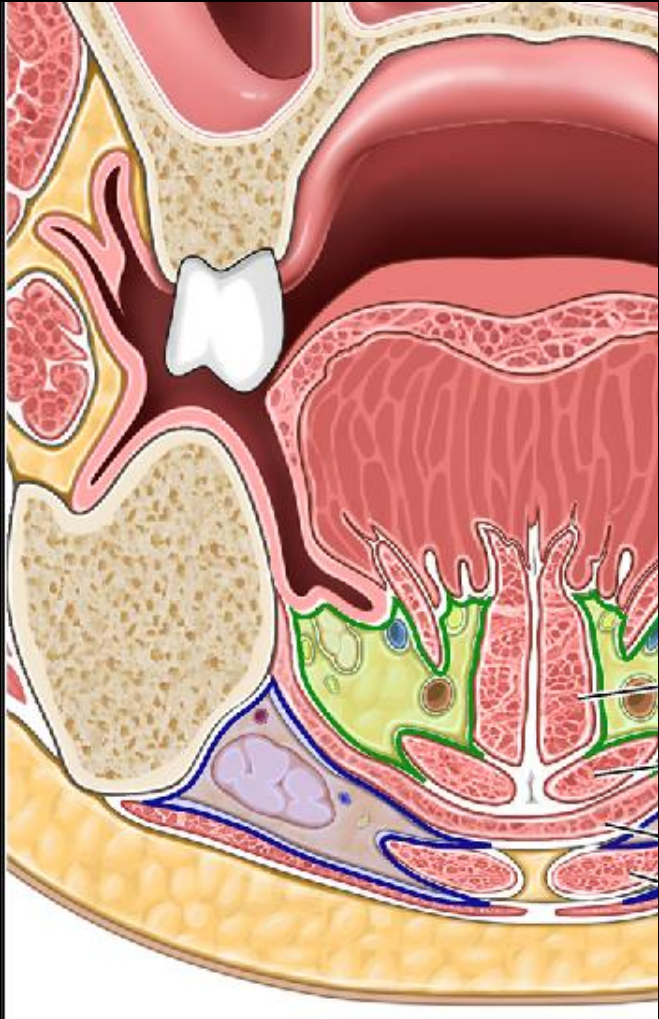

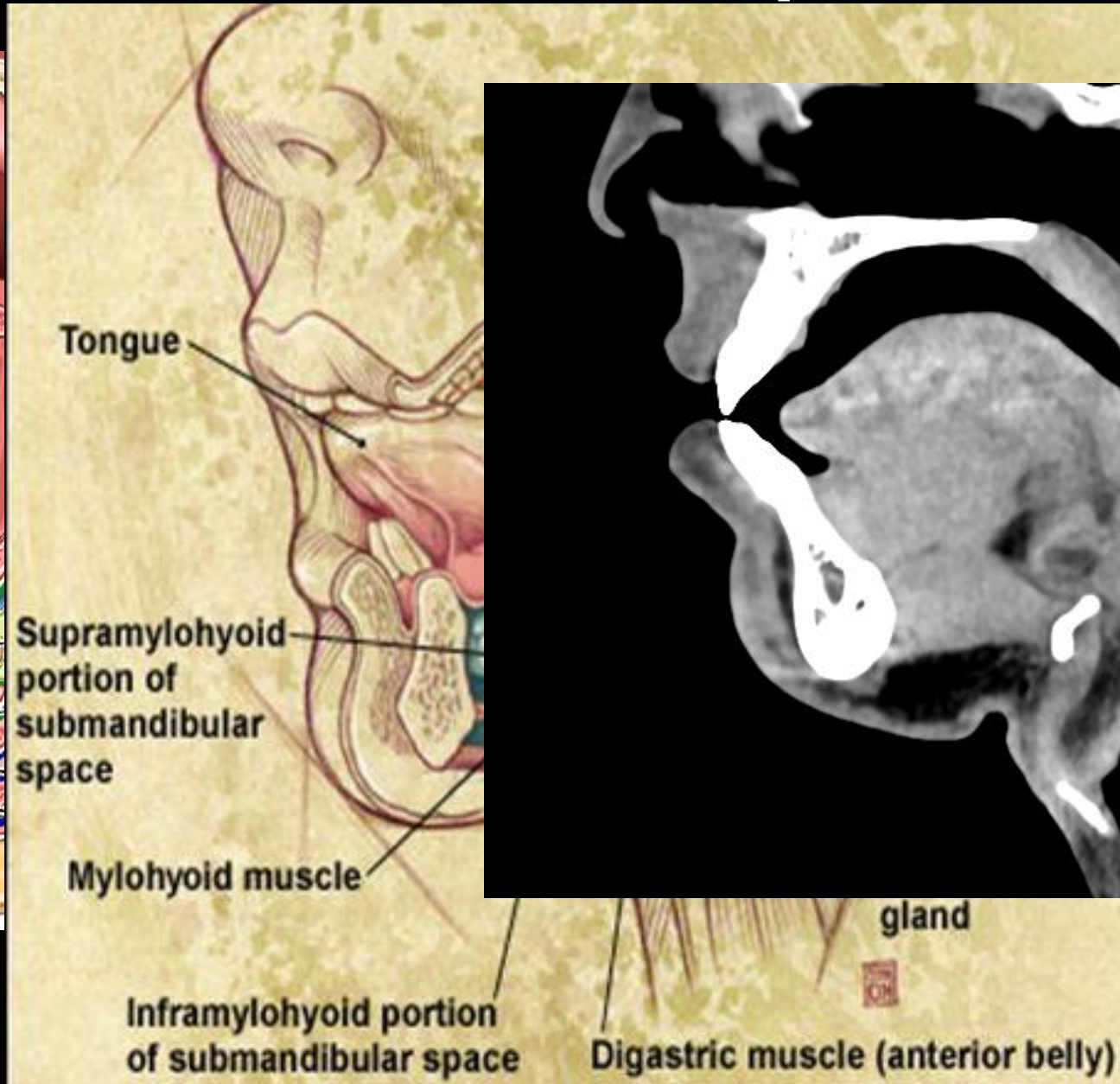

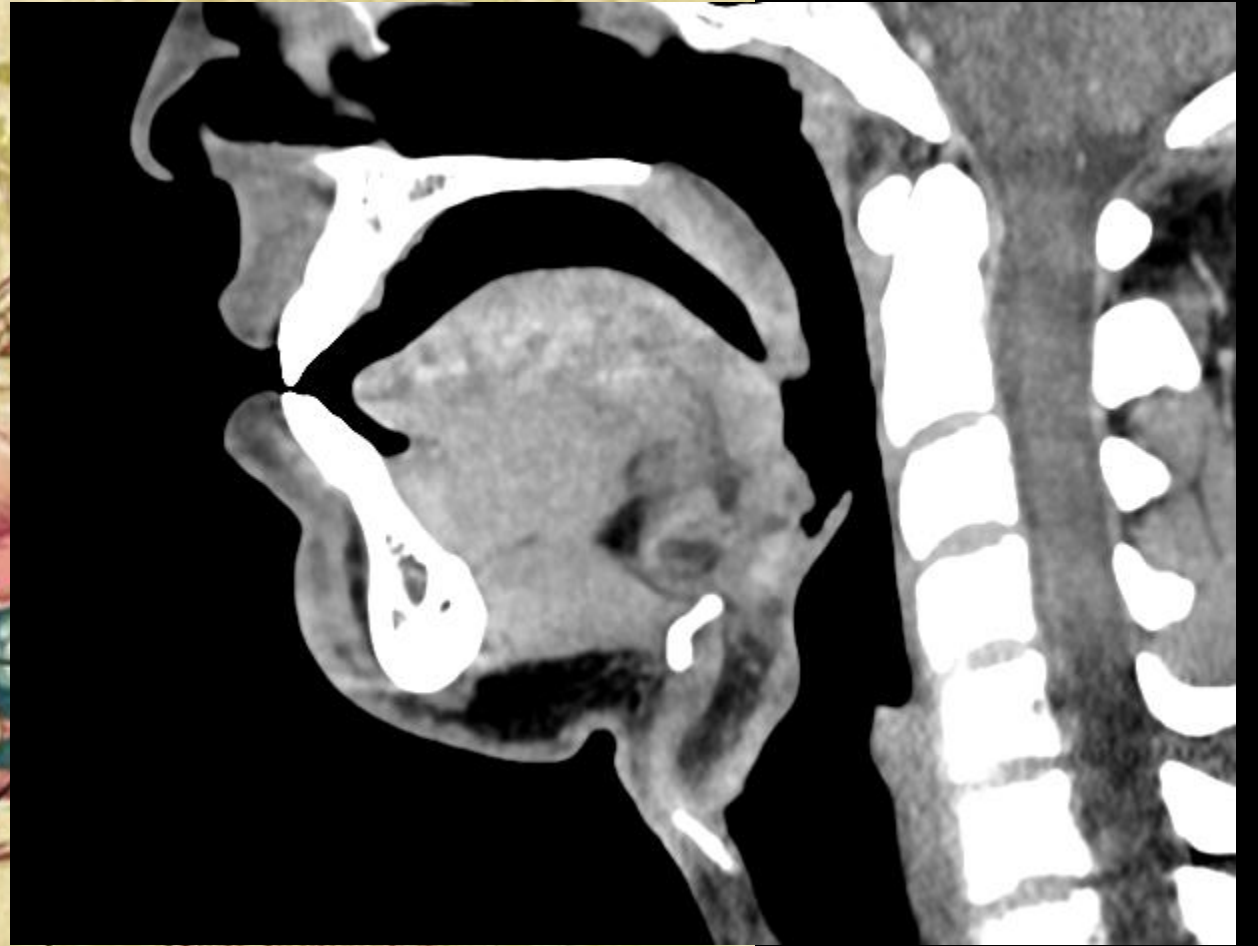

Ludwig's Angina



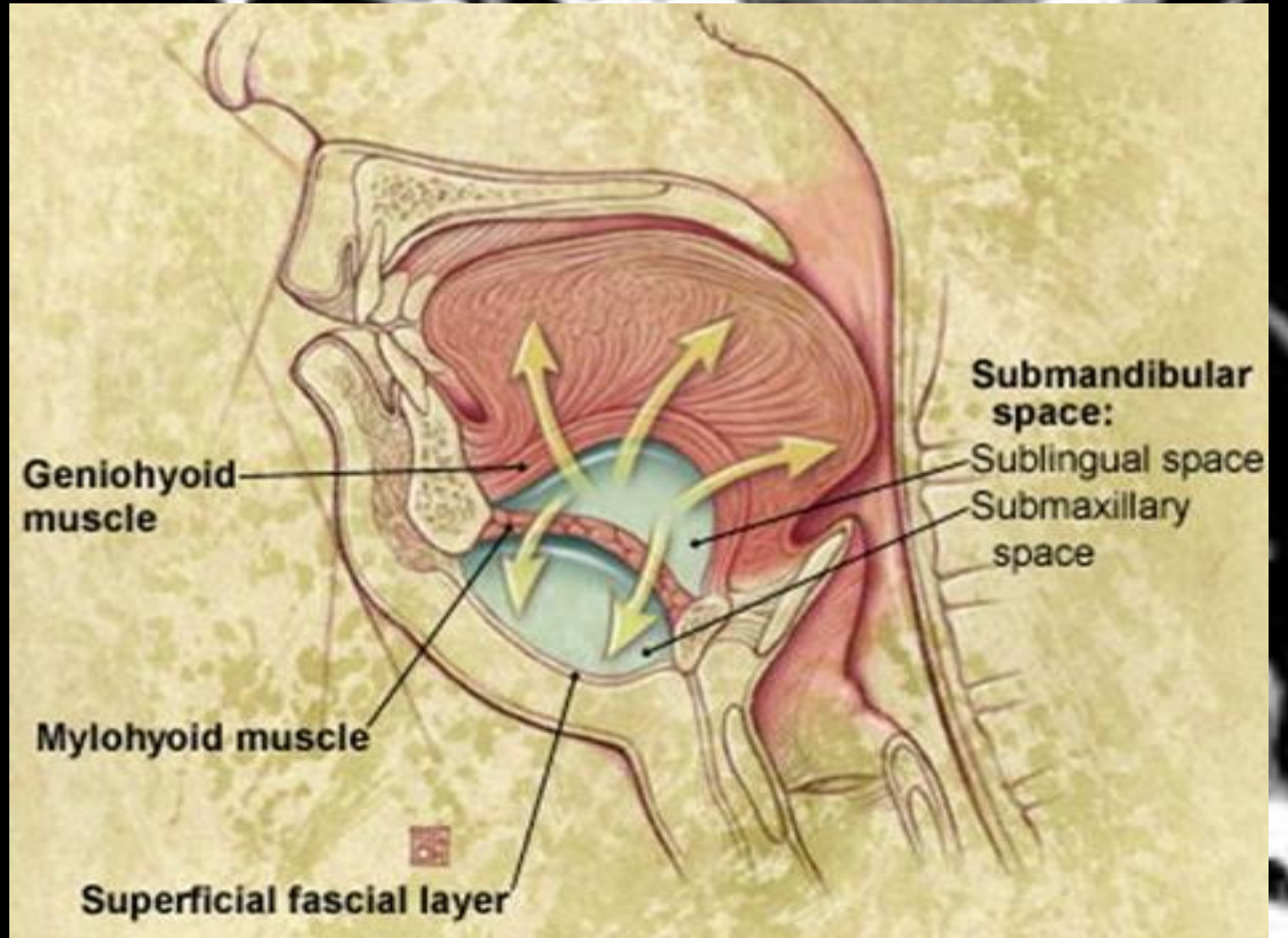

Origin of Submandibular Abscess



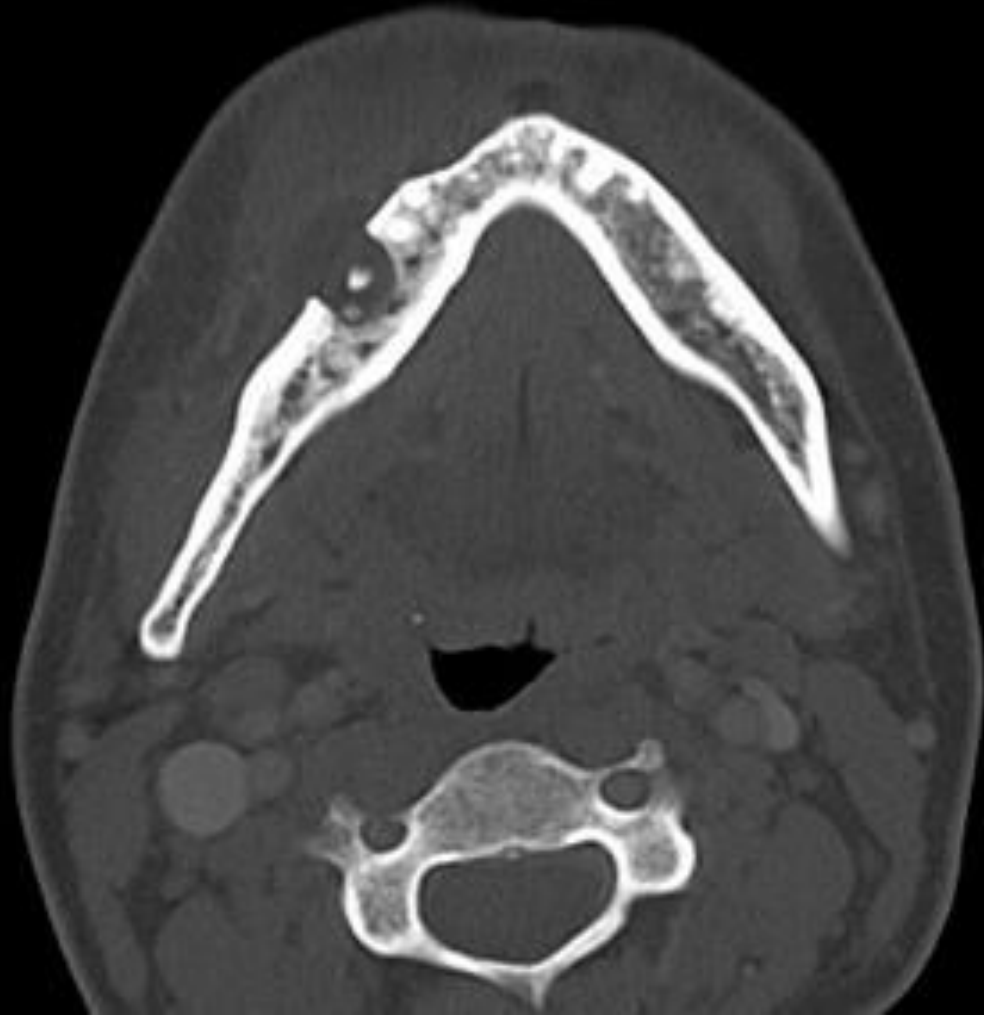

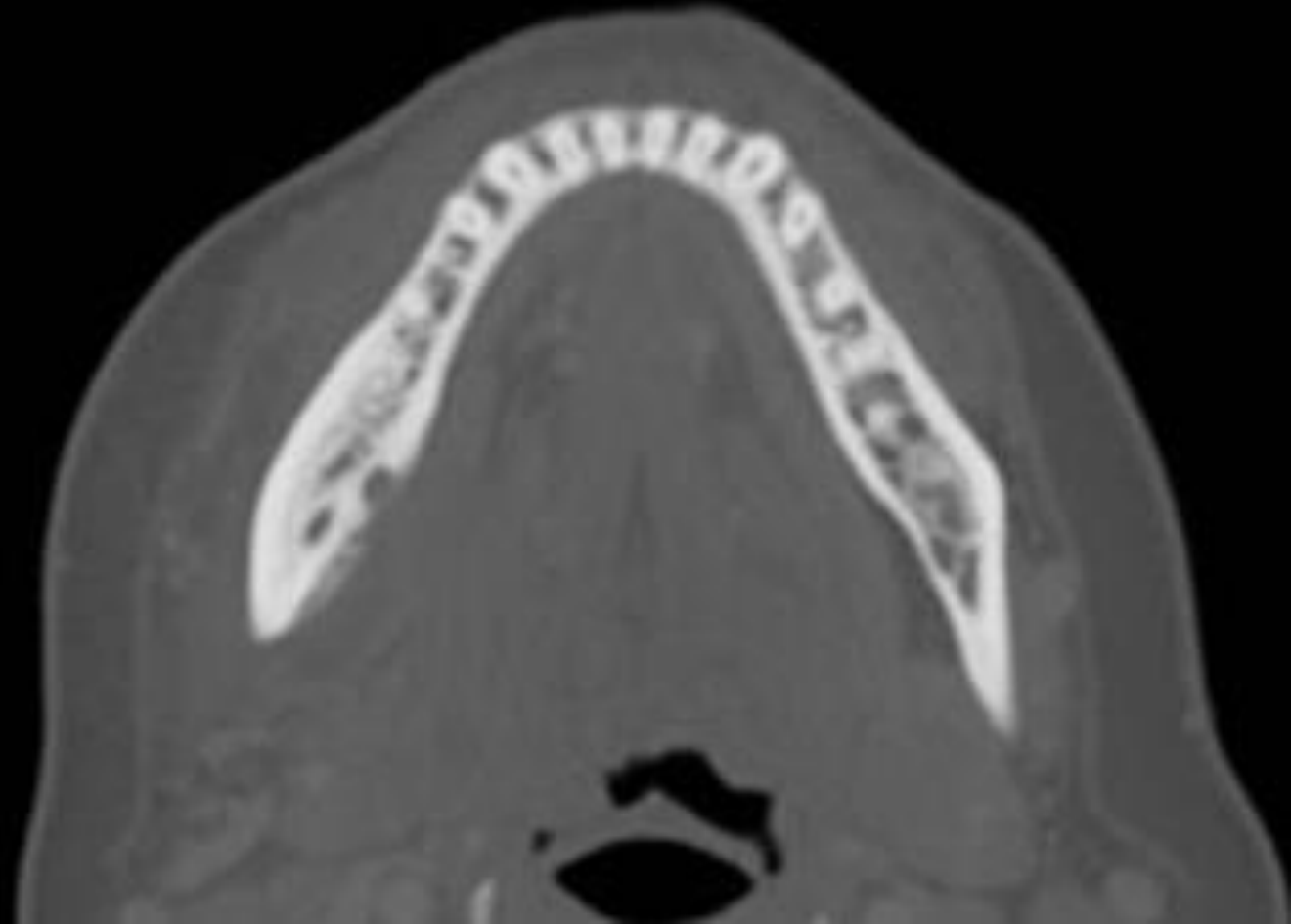

Sialoadenitis



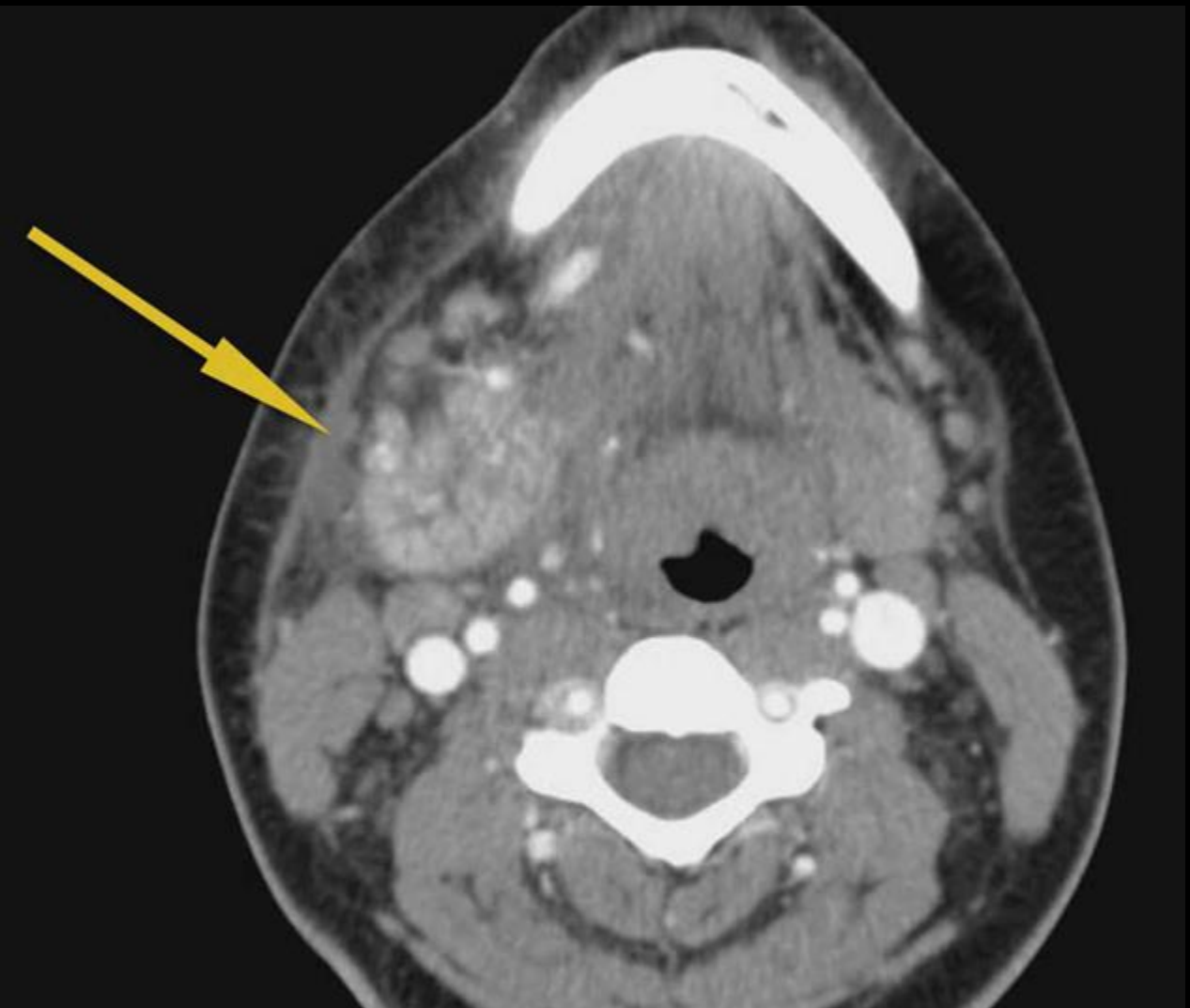

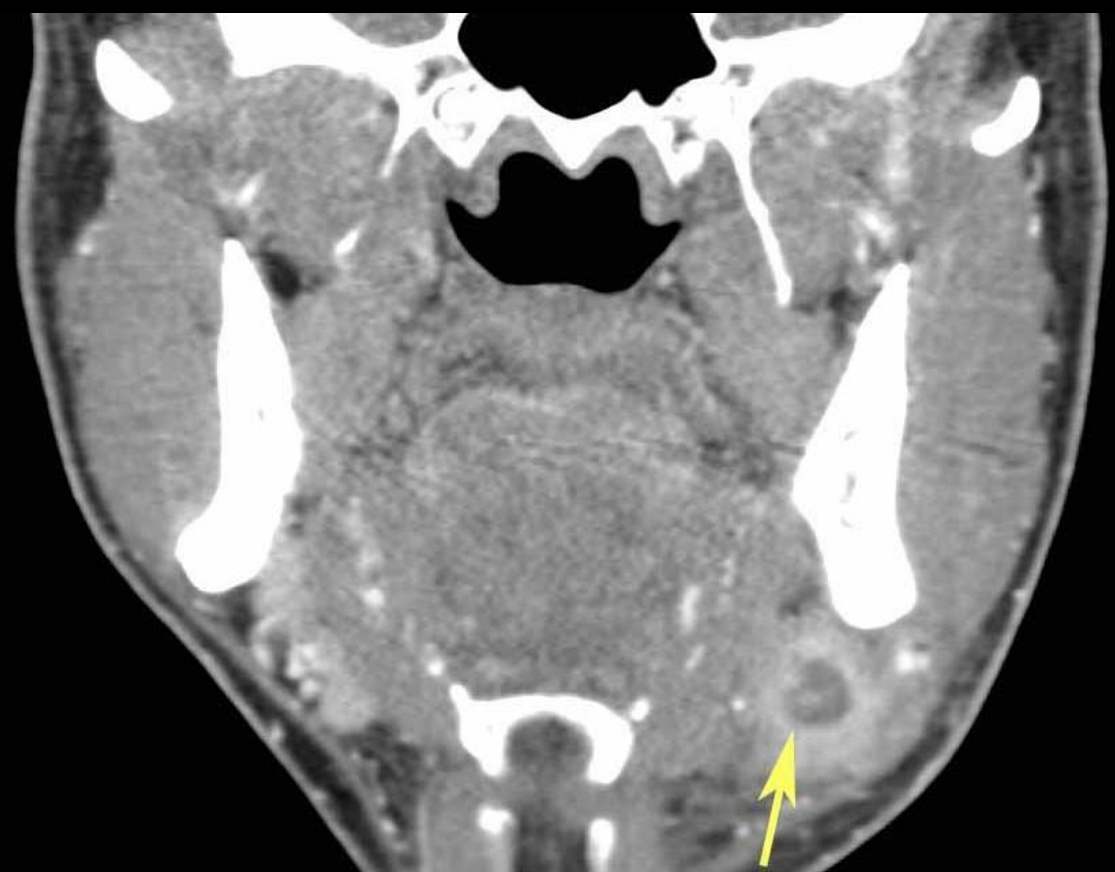

Sialoadenitis



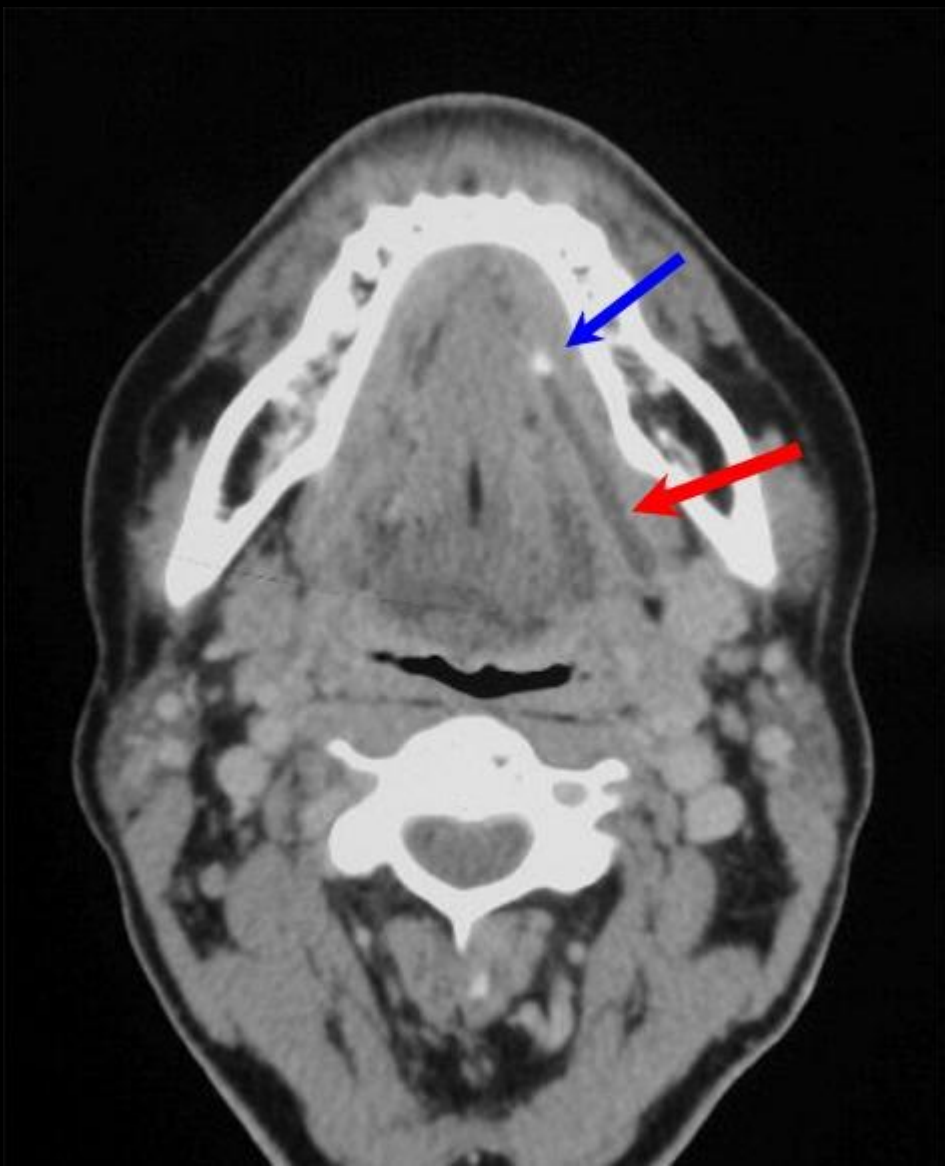

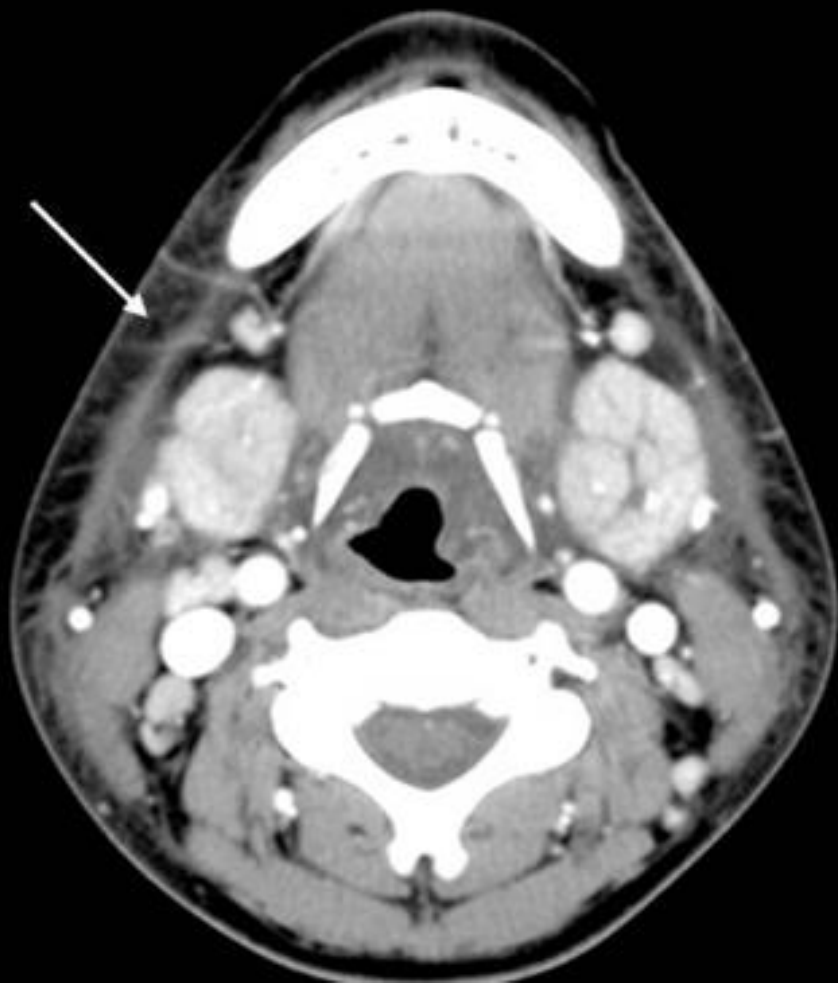

Ranula



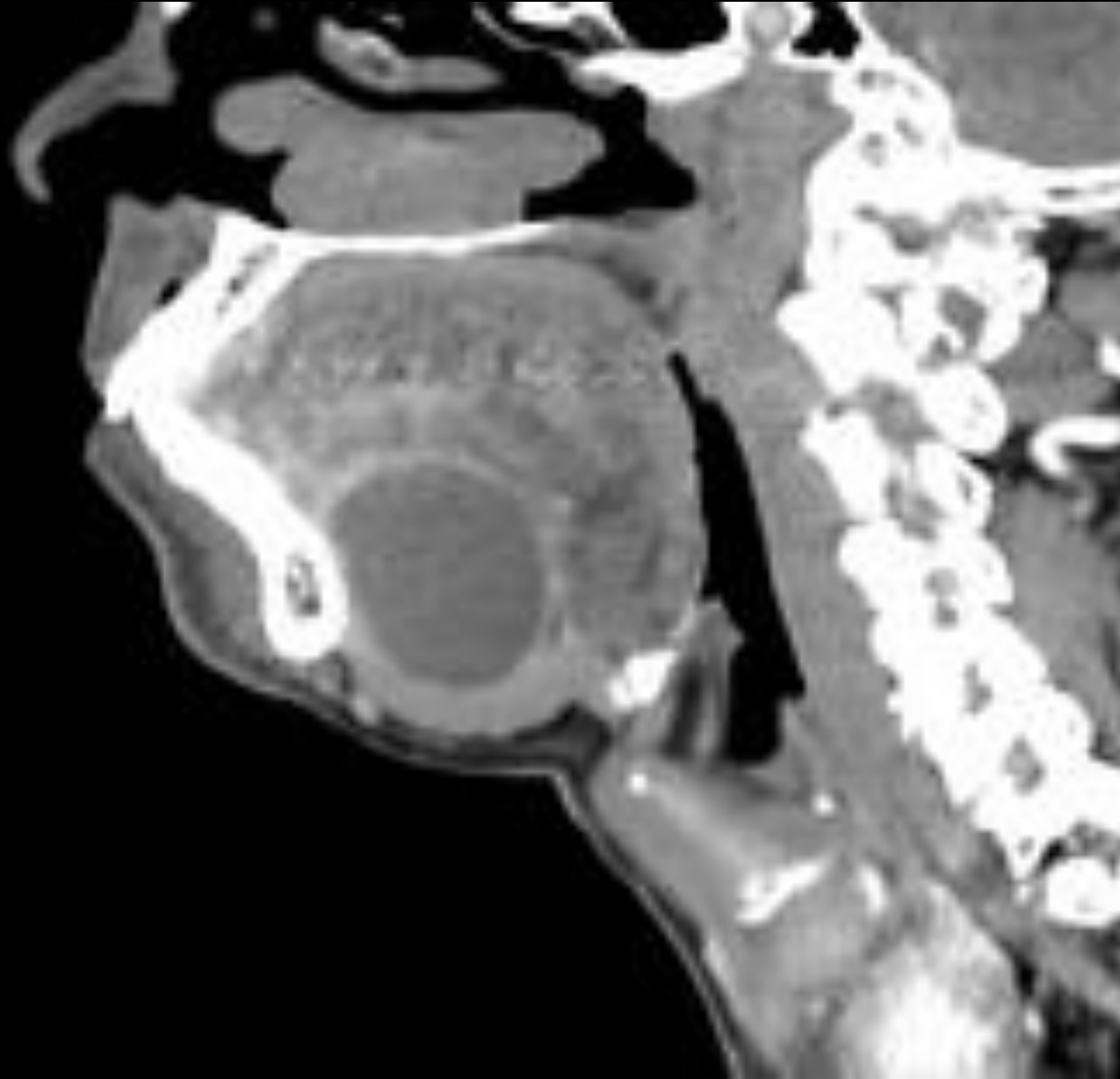

TGD Cyst



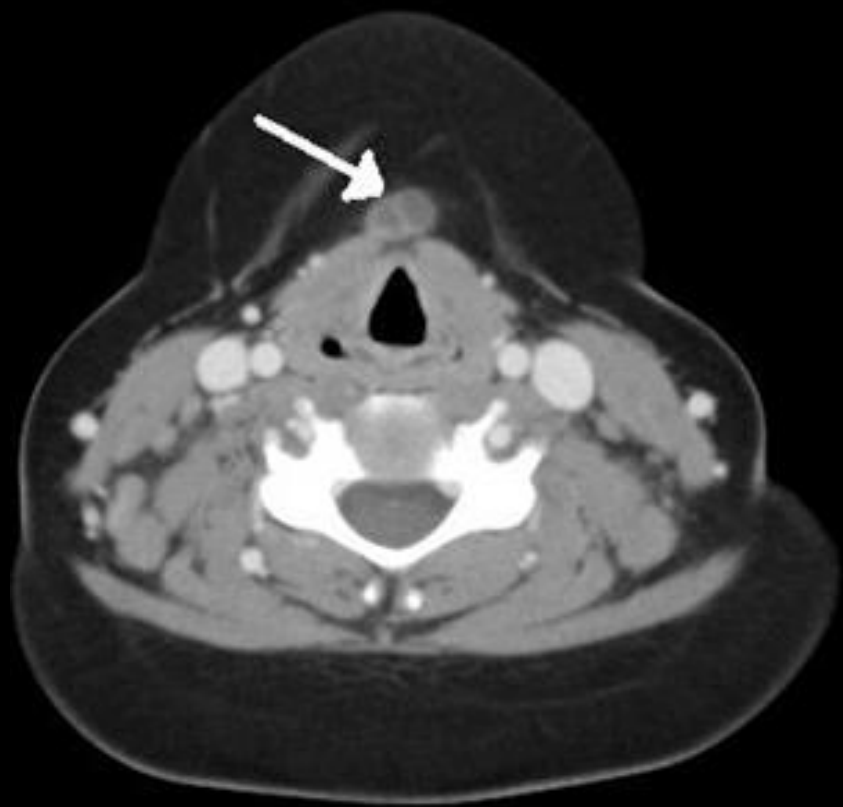

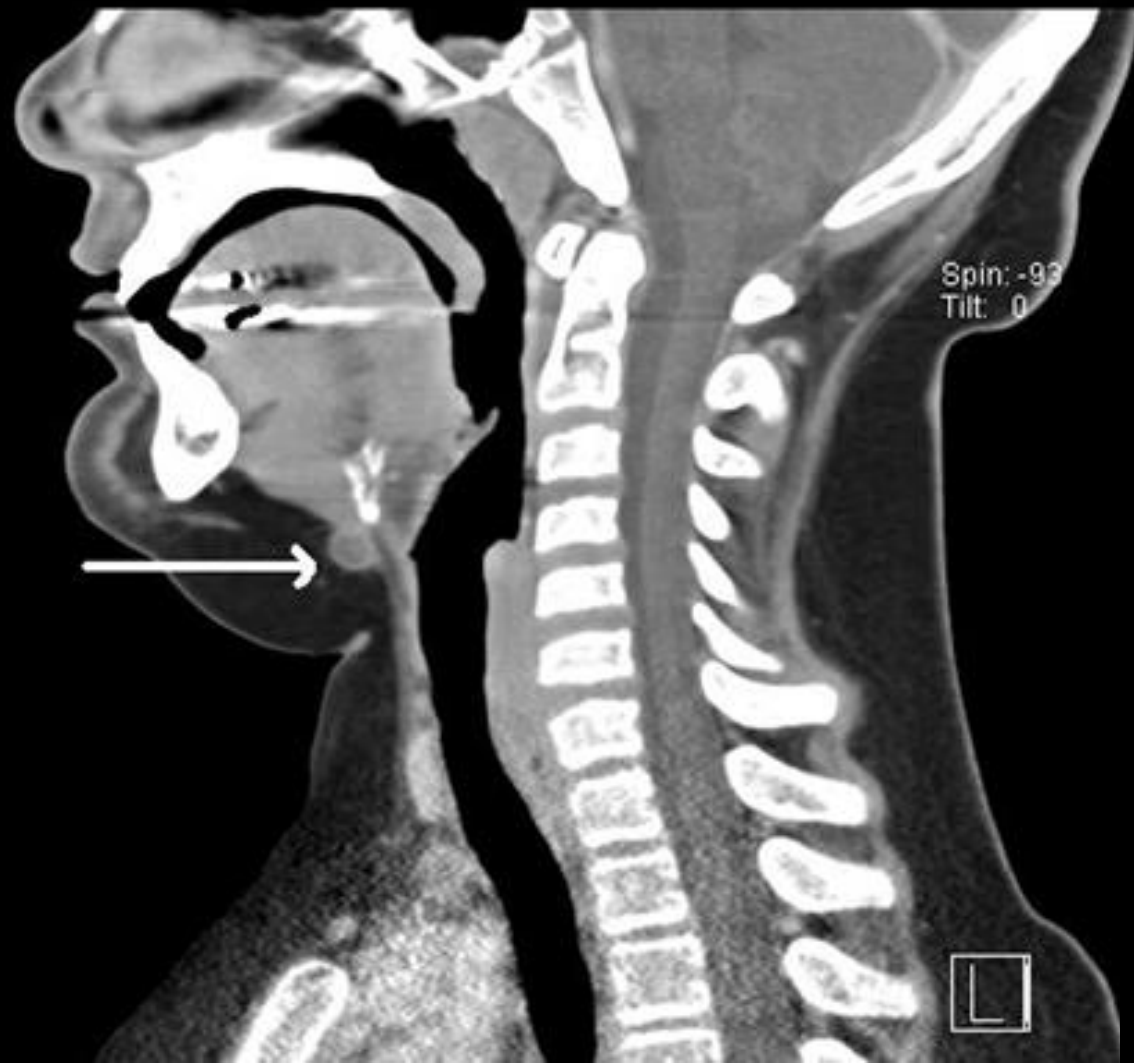

TGD Cyst



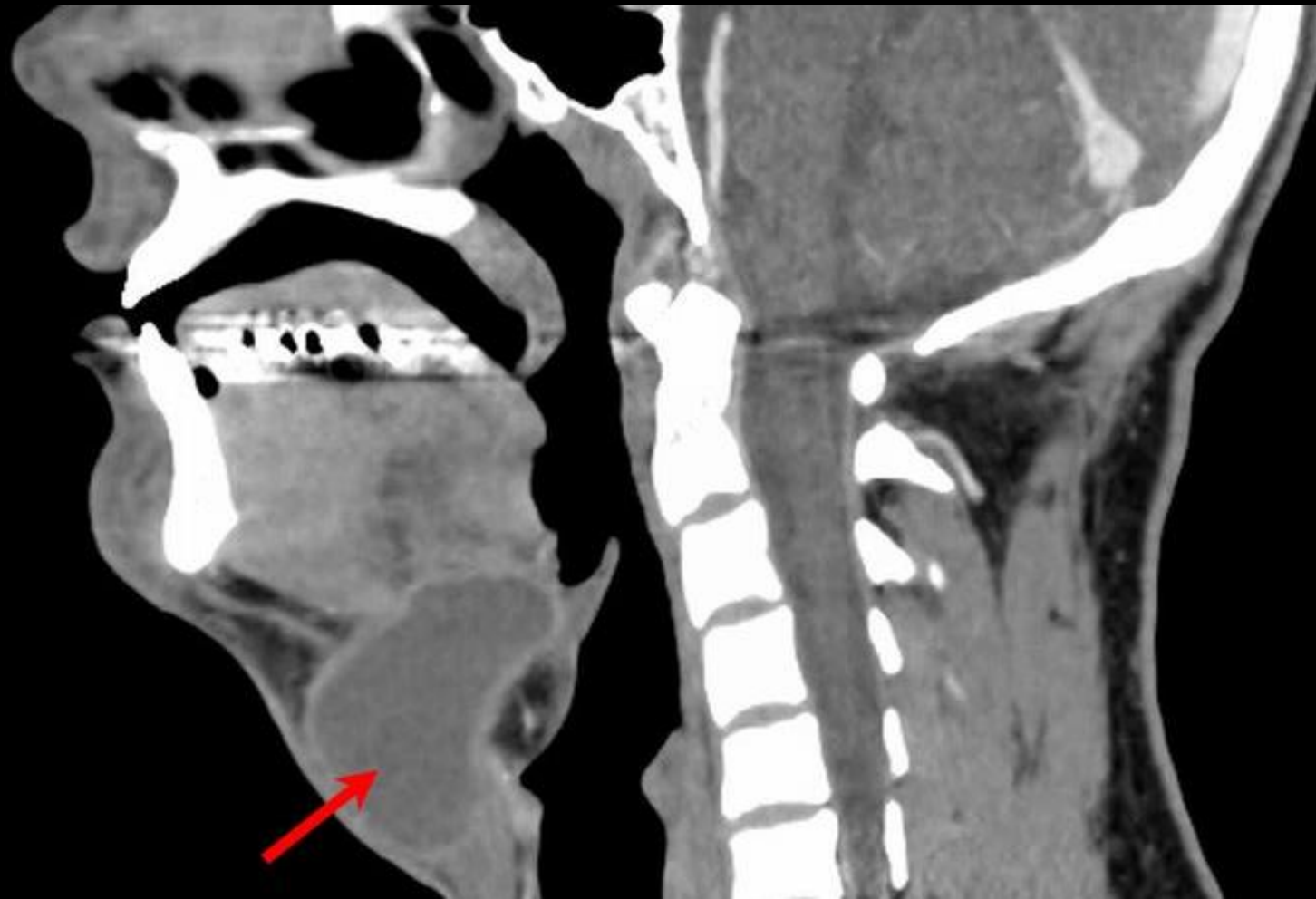

Thank you!



fausto.labruto@unilabs.com