Superficial muscles of the neck, anterior view



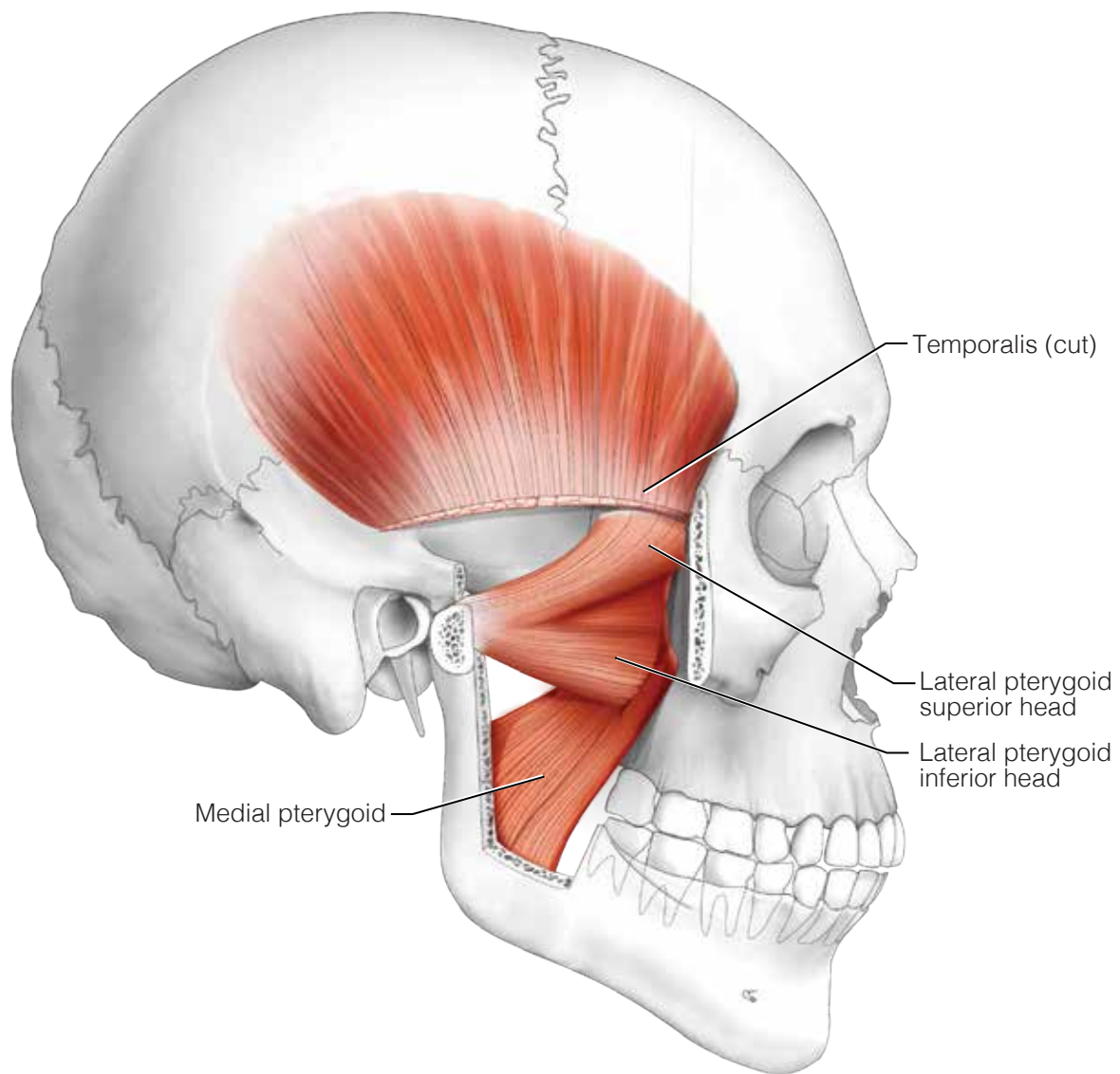

Deep jaw muscles, lateral view



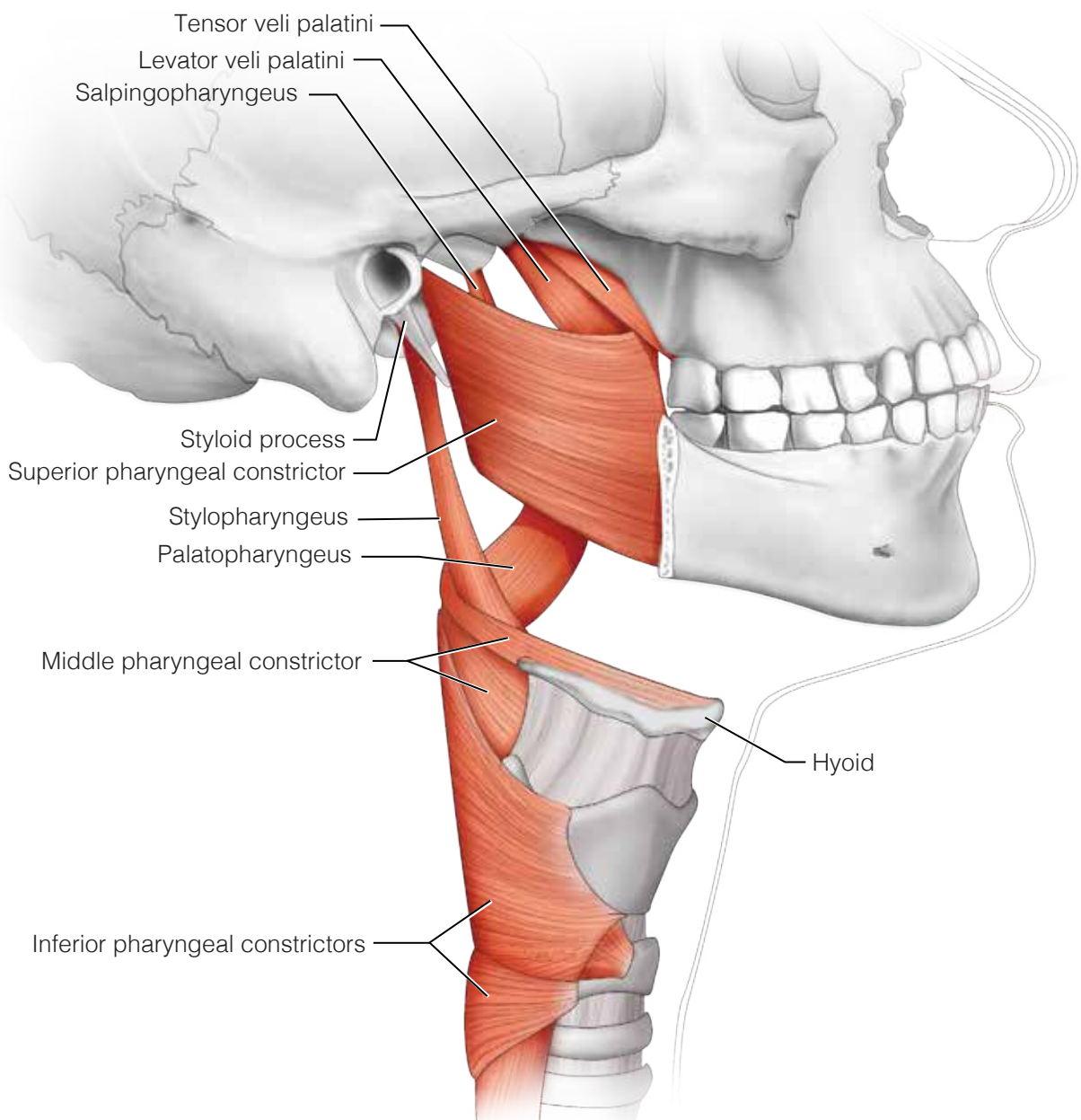

Pharyngeal muscles, lateral view



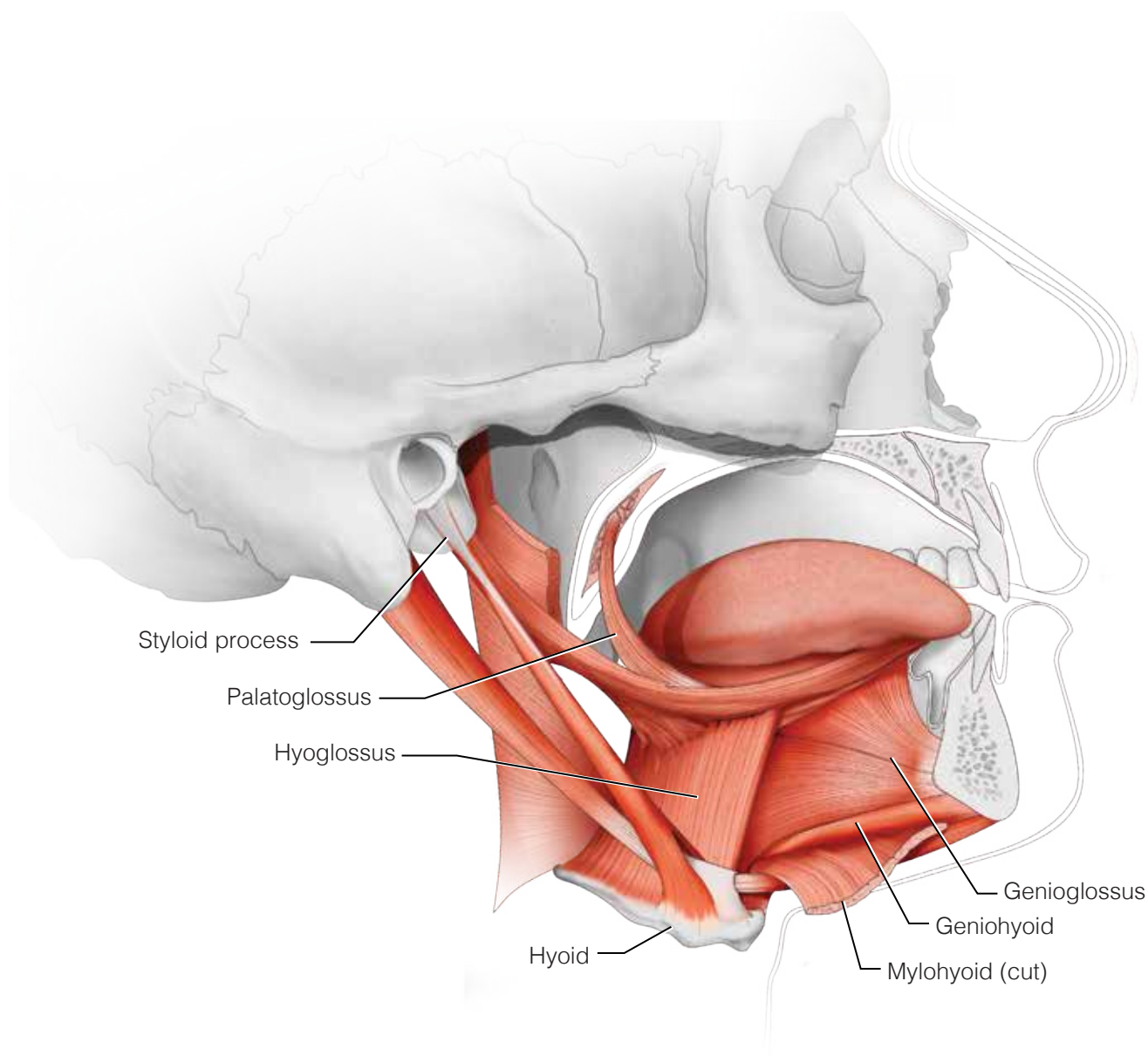

Extrinsic tongue muscles, lateral view



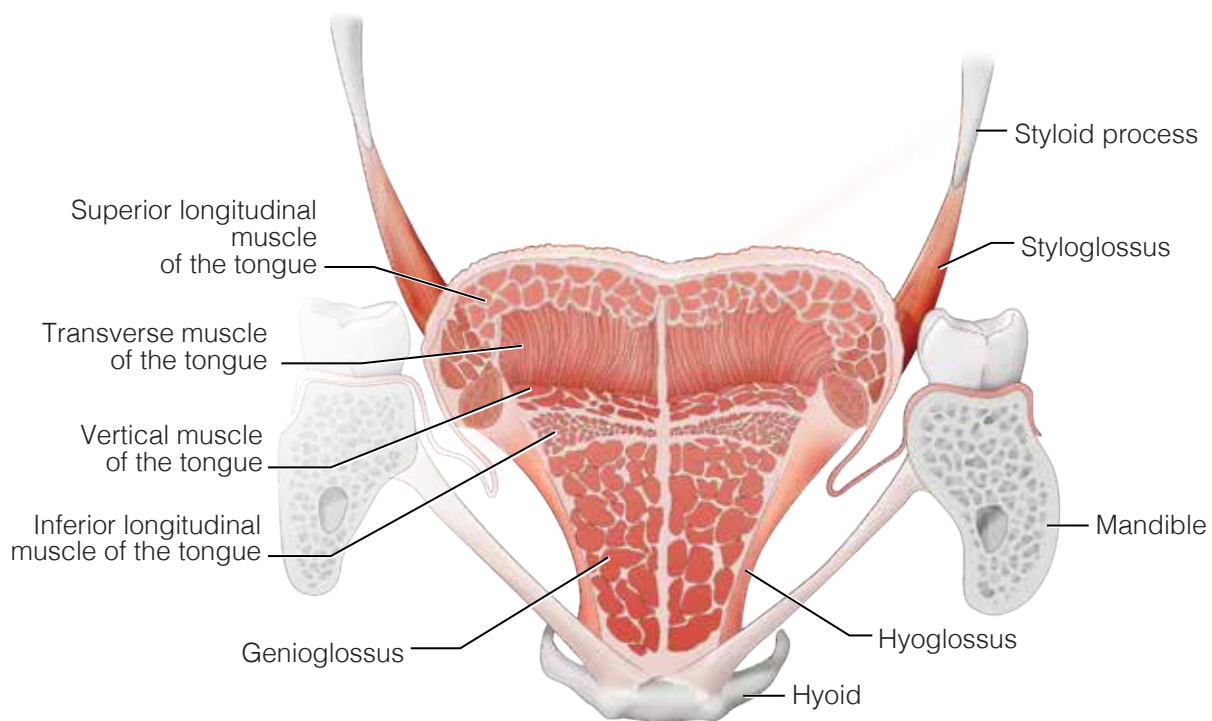

Intrinsic tongue muscles, anterior view



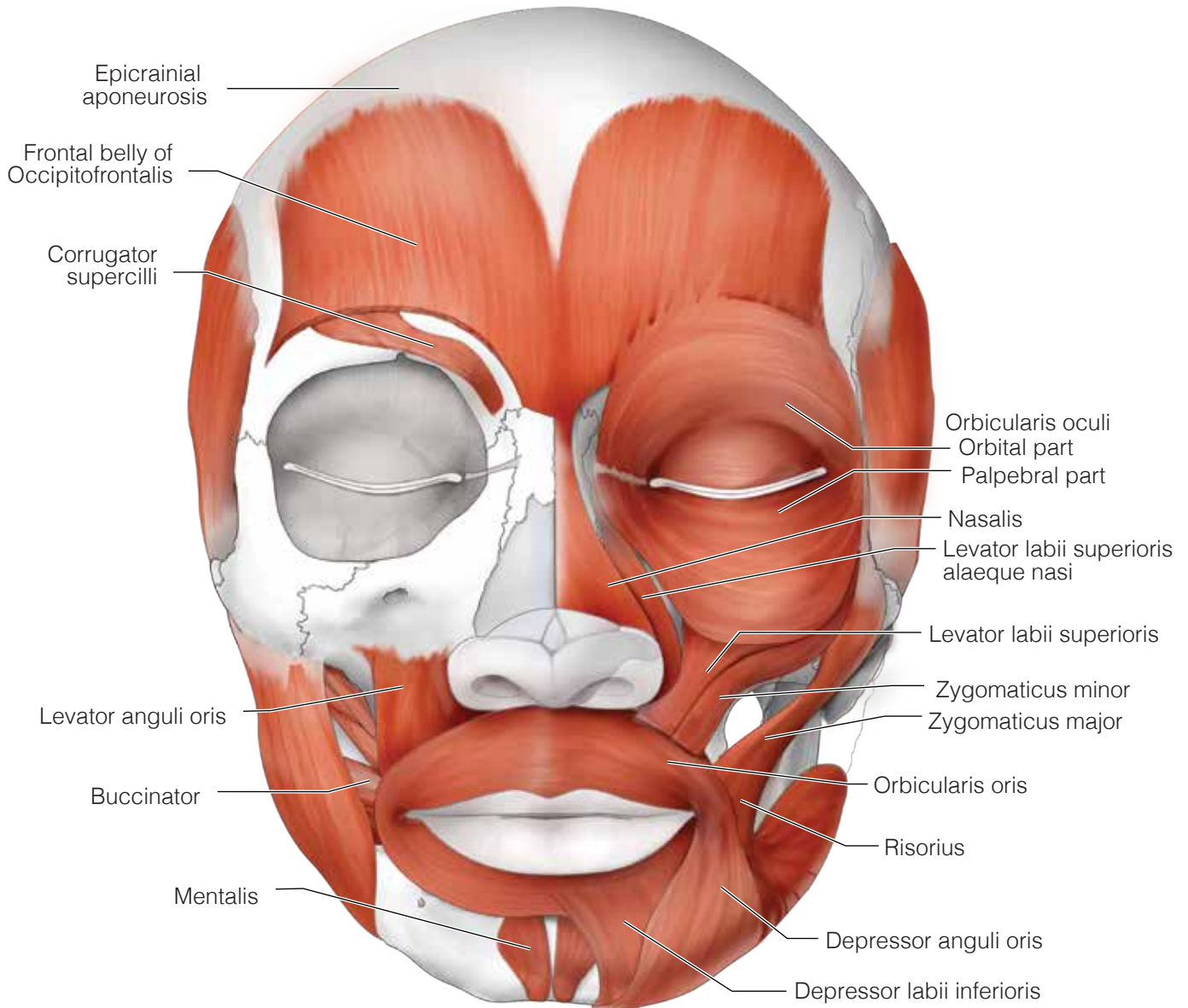

Facial muscles, anterior view



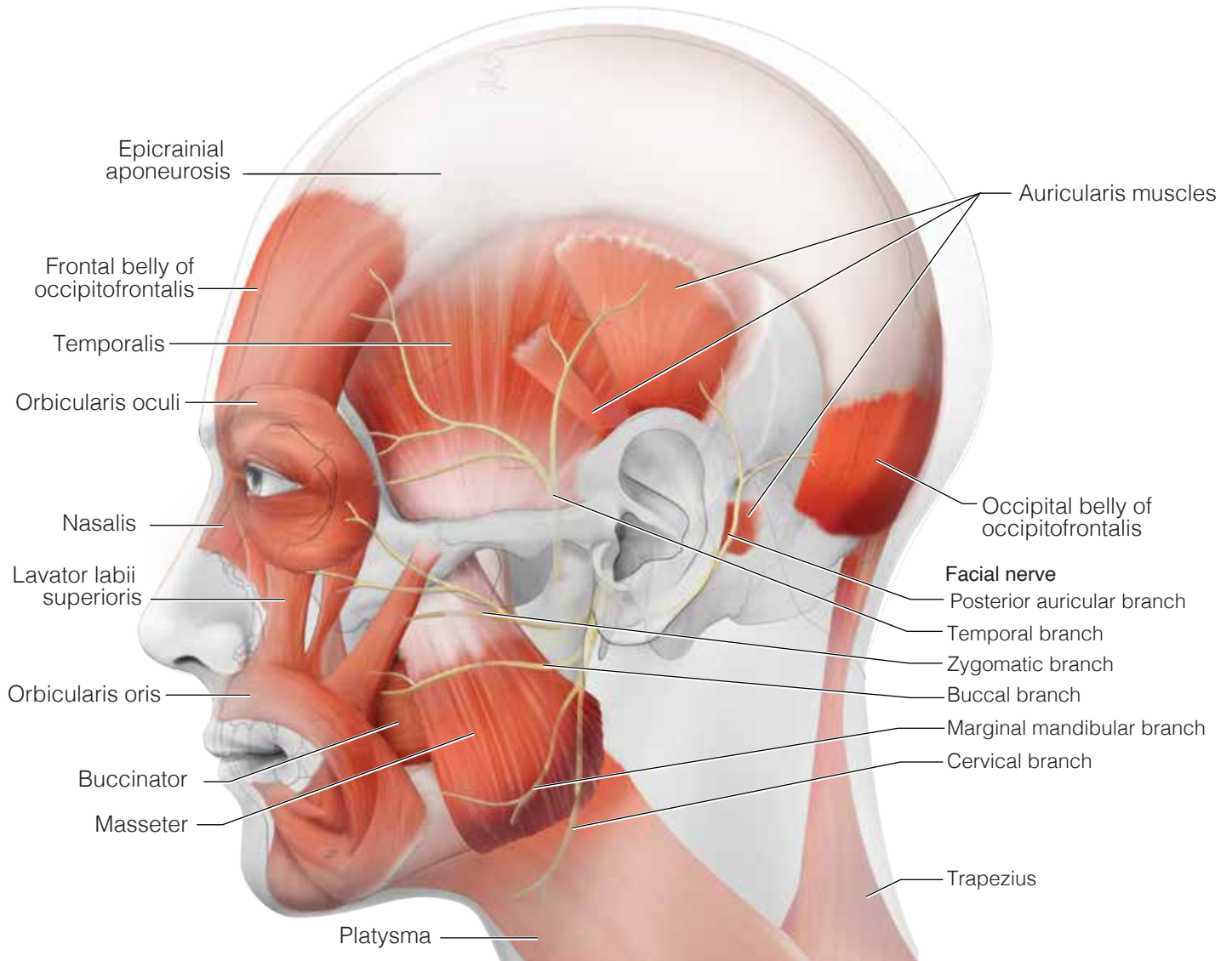

Facial muscles, lateral view