



Laser Therapy for Adjunctive Treatment of Peri-implant Disease

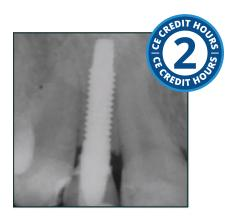

Course Author(s): Maria L. Geisinger, DDS, MS

CE Credits: 2 hours

Intended Audience: Dentists, Dental Hygienists, Dental

Students, Dental Hygiene Students

Date Course Online: 02/01/2019

Last Revision Date: 02/08/2022

Course Expiration Date: 02/07/2025

Cost: Free

Method: Self-instructional

AGD Subject Code(s): 10, 135, 690

Online Course: www.dentalcare.com/en-us/professional-education/ce-courses/ce564

Disclaimers:

- P&G is providing these resource materials to dental professionals. We do not own this content nor are we responsible for any material herein.
- Participants must always be aware of the hazards of using limited knowledge in integrating new techniques or procedures into their practice. Only sound evidence-based dentistry should be used in patient therapy.

Conflict of Interest Disclosure Statement

• Dr. Geisinger does not have any conflicts of interest in regard to the topic of this course. She has no relevant financial relationships to disclose.

Introduction - Implant Laser Therapy

An Evidence-based Approach to Laser Therapy seeks to evaluate the use of laser therapy as an adjunctive means of implant surface detoxification in conjunction with surgical and non-surgical therapies.

Course Contents

- Overview
- Learning Objectives
- Introduction
- · Peri-implant Health and Disease
 - Peri-implant Health
 - Peri-implant Mucositis
 - Peri-implantitis
- · Risk Factors for Peri-implant Diseases
 - Systemic Diseases
 - Smoking Status and or Tobacco Cessation
 - Periodontal Health
 - Plaque Control and Adherence to Regular Supportive Implant Therapy
 - Prosthetic Design and Occlusal Load
 - Retained Cement
 - Peri-implant Soft Tissue Quality Quantity
- Current Treatment Strategies for Periimplant Diseases
- Laser therapy around ailing failing dental implants
 - Types of Laser Therapy Utilized for Periimplant Therapy
 - Lasers as an Adjunct to Non-surgical and Surgical Peri-implant Therapy
- Clinical Decision Making for Treatment of Patients with Peri-implant Diseases
- Summary
- Course Test
- References
- · About the Author

Overview

The placement of endosseous dental implants is a well-accepted treatment option for edentulism as implants have demonstrated high survival rates over long periods of time.1 Dental implants are a common and growing treatment modality and it is estimated that up to 5 million dental implants are placed each year.² While dental implant survival rates remain high, reports indicate that a significant proportion of dental implants will develop peri-implant mucositis and peri-implantitis.3-6 Inflammatory implant diseases are progressive and it has been shown that the inflammatory lesions associated with peri-implant diseases are larger than those around teeth with similar clinical presentation.^{7,8} There are several risk factors that can lead to inflammation, peri-implant mucositis, and, later, periimplantitis. 4,9-11 Systemic and environmental factors may play a secondary role in disease

progression and susceptibility, but peri-implant diseases are initiated by accumulation of bacterial biofilm. 4,12,13 As bacterial plague is the primary etiology for peri-implant disease, current therapies for peri-implantitis focus upon dental plague removal and implant surface detoxification as a critical step to surgical and/or nonsurgical treatment of periimplantitis. 14,15 This surface detoxification has been accomplished with physical, chemical, and/or other means, including laser therapy. A variety of laser types have been used for implant surface detoxification including: Er:YAG, Nd;YAG, carbon dioxide, diode lasers, and photodynamic therapy. 14,16,17 As of yet, there are no definitive data on superiority of laser type or treatment modality in conjunction with either surgical or nonsurgical therapy. 18-20

Additionally, a recent consensus statement from the American Academy of Periodontology confirmed evidence for limited, short-term benefits to adjunctive laser use for peri-implant lesions, but no current definitive evidence regarding the long-term efficacy of this type of therapy.²¹ At present, there is insufficient evidence for the use of lasers of any type used as a monotherapy for the surgical or nonsurgical treatment of peri-implantitis. 21,22 As the number of endosseous dental implants placed continues to increase, the cumulative incidence of peri-implantitis is also increasing. This course seeks to evaluate the use of laser therapy as an adjunctive means of implant surface detoxification in conjunction with surgical and non-surgical therapies.

Learning Objectives

Upon completion of this course, the dental professional should be able to:

- Understand the current scientific literature about the prevalence, etiology, and stages of peri-implant diseases.
- Recognize, assess, and develop treatment and preventative strategies for peri-implant diseases.
- Evaluate the available evidence regarding the efficacy of adjunctive laser therapy in combination with surgical and nonsurgical treatment modalities for peri-implant disease and choose the appropriate treatment based upon the patient's presentation.

 Discuss risks, benefits and therapeutic options with patients prior to implant therapy or with peri-implant diseases.

Introduction

Peri-implantitis has been defined as an inflammatory process that affects the soft and hard tissues surrounding an osseointegrated implant in function demonstrating loss of supporting marginal bone. 4,23 Peri-implantitis is, in many ways, an analogous disease to periodontitis, in that it affects the hard and soft tissues around implants and it is initiated by oral bacterial biofilms. 9,24,25 The definitive treatment of peri-implantitis may be more challenging than that of periodontitis. In a recent review of studies examining periimplantitis treatment with at least a one-year follow up, peri-implantitis was shown to be difficult to fully resolve with up to 100% of cases recurring with some treatment modalities.¹⁴ This indicates that frequent monitoring and retreatment of this chronic disease may be necessary. Furthermore, a practitioner's ability to effectively treat peri-implantitis may differ based upon the severity of the presenting levels of attachment loss and the treatment modality used for treatment. 11,14,26,27, Based upon this, early intervention and preventive therapy of periimplant diseases should be an integral part of therapy to maintaining implants in health and function.11,28

There are several risk factors that can lead to inflammation, peri-implant mucositis, and, later, peri-implantitis. 4,6,9 These include dental plague accumulation, smoking, patients' systemic health conditions, implant design, surgical technique, prosthetic design/ procedures, and occlusal forces. 9-11 While these systemic and environmental factors certainly play a role in disease progression and susceptibility, peri-implant diseases are initiated by accumulation of bacterial biofilm. 4,12,13 Therapies to treat peri-implant diseases have focused upon dental plaque removal and implant surface detoxification as a part of surgical and/or nonsurgical treatments. 11,15 Many methods have been used to remove bacteria from dental implant surfaces and the surrounding inflamed tissues. These include: mechanical debridement. chemical detoxification, and laser therapy. 16,29-31 Laser is an acronym for "light amplification by stimulation of emission radiation." The energy generated from the laser is delivered to the target, in this case bacteria, and the components of target tissues are vaporized. Lasers that have been used to perform implant surface detoxification include: Er:YAG, Nd;YAG, carbon dioxide, and diode lasers with or without photodynamic therapy. Currently, however, the data are not robust enough at this juncture to fully assess the efficacy all of these laser treatment modalities. 4,14,16,17,21-23 While human clinical studies have investigated the use of laser therapy as an adjunct to non-surgical and surgical therapies to treat peri-implantitis, recent reviews do not draw a definitive conclusion about the long-term efficacy of laser therapy. 17,18 As the number of endosseous dental implants placed continues to increase, the cumulative incidence of periimplantitis is also increasing. It is thus critical to evaluate the current literature, scientific method of action, and determine adjunctive benefits of laser therapy in patients with periimplantitis who may seek treatment.

Peri-implant Health and Disease

Missing teeth and supporting structures lost to dental diseases and trauma have been replaced in myriad ways through fixed and/ or removable dental prostheses. In 1977, Dr. P.I. Brånemark demonstrated that bone will integrate into the surface of endosseous titanium dental implants,32 and the modern era of root form endosseous dental implantology arose. It is estimated that up to 5 million dental implants are placed in the United States each year.² While longitudinal survival rates of osseointegrated dental implants range between 90-95%, 11,33 these numbers represent implants that are present and in function, but may not fully capture rates of peri-implant disease and or health. It is estimated that rates of peri-implantitis range from 10-47% and rates of peri-implant mucositis have been observed in up to 65% of subjects with dental implants.³⁴⁻³⁸ Futhermore, it has also been demonstrated that these peri-implant diseases are increased in patients who smoke and have a history of periodontal disease, which

may increase the difficulty in treating these implants.³⁹

Given the high prevalence of peri-implant diseases, surveillance, early identification of disease, and intervention is critical. A key factor in long-term success of implants is proper maintenance of their surrounding soft and hard tissues. It has been shown that bacterial accumulation induces inflammatory changes in the tissues surrounding implants.⁴⁰ Furthermore, it has been estimated that a monitoring program including regular examination and supportive implant therapy to identify and intercept peri-implant mucositis is highly cost-effective and the economic advantage is increased in high risk patients.⁴¹ In order to determine proper treatment steps to intervene for an implant with signs of peri-implant disease, it is essential to identify disease as early as possible to provide intervention. Clinicians must distinguish between "ailing" and "failing"/"failed" implants to select an appropriate intervention.

The primary etiology for both peri-implant and periodontal diseases is virulent bacterial plague. 40,42 While the inflammatory process that occurs around implants is similar to that around natural teeth, progression of disease is quicker in the peri-implant environment and the histologic peri-implant inflammatory lesions are larger and may prove more difficult to resolve at implant sites.⁴³ This may relate to the peri-implant attachment apparatus and lack of a periodontal ligament as well as the unique implant-soft tissue interface.⁴³ Multiple systematic reviews and randomized controlled trials have evaluated the efficacy of various treatment strategies for peri-implant diseases and identification of one ideal treatment strategy has proven elusive. 11,44,45 Ideal therapy of peri-implantitis would result in active disease resolution (no suppuration, bleeding on probing, no further bone loss) and the establishment and maintenance of healthy hard and soft peri-implant tissues in a patient and clinical environment where plague removal was feasible over time.¹¹ Studies have shown that many therapies may be used to achieve these goals including non-surgical and surgical interventions, alone or combined, including mechanical

debridement, pharmaceutical therapy, laser therapy, and open flap debridement with either resective or regenerative procedures. This discussion will focus on laser interventions as an adjunct to improve overall implant health. Table 1 describes the clinical and histologic characteristics of peri-implant health, peri-implant mucositis, and peri-implantitis.

Peri-implant Health

Healthy peri-implant mucosa is comprised by a core of connective tissue covered by either keratinized or non-keratinized mucosal epithelium. A healthy implant should demonstrate an endosseous implant surface is in contact with mineralized bone, while the remainder is associated with bone marrow, intraosseous vascular structures, and/or fibrous tissues. A healthy implant is asymptomatic and provides function in mastication, speech, and esthetics and the healthy peri-implant environment presents with an absence of clinical inflammation and progressive bone loss.⁴⁷

Peri-implant Mucositis

Peri-implant mucositis is an inflammatory lesion confined to the soft tissues surrounding an endosseous dental implant without loss of supporting bone loss (Figure 1). While this stage of disease may still be reversible, it has been noted that the inflammatory lesion seen in experimental peri-implant mucositis is larger than that seen in experimental gingivitis of the same chronicity and that resolution of the clinical signs of peri-implant mucositis requires a longer time period than the 21-day time period required for resolution of experimental gingivitis.7 This may indicate that more aggressive and/or invasive treatment may be indicated for such cases to allow for complete resolution of the defects; some authors have advocated earlier intervention, ideally as soon as disease is identified to prevent progression to bone loss and peri-implantitis. 7,8,48 Several factors have been identified as risk factors and/or potential risk factors for periimplant mucositis, including plaque biofilm accumulation, smoking, head and neck radiation, diabetes mellitus/glycemic control, keratinized mucosa, and the presence of excess luting cement. 9,45,49-51 Successful treatment of peri-implant mucositis has been demonstrated

Table 1: Case definitions for peri-implant health, peri-implant mucositis, and peri-implantitis $^{\rm 46}$

	Peri-implant health	Peri-implant mucositis	Peri-implantitis
Definition	Implant without signs and symptoms of disease at either the soft or hard tissue attachment and without noted pathology	Reversible inflammation of the soft tissue mucosal attachment around dental implants without concomitant bone loss	An inflammatory lesion around dental implants that affects the soft and hard tissue attachment and characterized by bone loss.
Visual Inspection	No noted erythema No noted edema Firm mucosal consistency	Erythema may be present Edema may be present Soft mucosal consistency	Erythema may be present Edema may be present Soft mucosal consistency
Patient-Reported Signs/Symptoms	No pain No paresthesia No loss of function	Patients may report pain	Patients may report pain
Bleeding Upon Probing	Lack of profuse bleeding on probing.	Presence of profuse bleeding and/or suppuration on probing	Presence of profuse bleeding and/or suppuration on probing
Probing Pocket Depths	Probing pocket depths may vary based upon soft tissue height, but should not increase over time.	Probing depths are increased from baseline levels	Probing depths are increased from baseline levels
Radiographic Bone Loss	Absence of bone loss after initial remodeling.	Absence of bone loss after initial remodeling.	Progressive bone loss after initial remodeling.

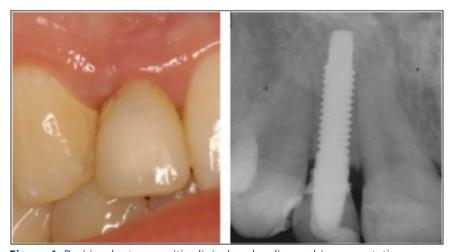

Figure 1. Peri-implant mucositis clinical and radiographic presentation.

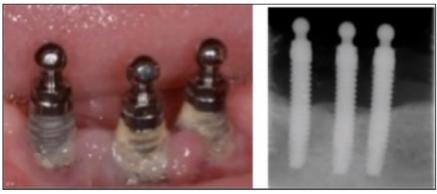

Figure 2. Peri-implantitis clinical and radiographic presentation.

through nonsurgical intervention consisting of supragingival and subgingival debridement with or without adjuncts such as laser and/ or photodynamic therapy, locally delivered antibiotics, or chlorhexidine rinse. Regardless of treatment modality used, oral hygiene reinforcement, assurance of adequate plaque control, and regular maintenance is crucial to treat the inflammation and prevent future loss.

Peri-implantitis

Peri-implantitis is characterized by inflammation of peri-implant soft tissues and progressive loss of supporting bone that is often circumferential in nature (Figure 2). 52,53 Histologically, peri-implant lesions with similar clinical characteristics often have larger inflammatory lesions than periodontitis lesions around teeth.54 At an implant presenting with clinical signs of inflammation and radiographic bone loss, systemic, oral and local risk factors should be assessed to determine all possible underlying etiologic factors. Initial therapy should include elimination of the etiologic factors to ensure success of reparative treatment, if necessary. Establishing ideal overall health, plaque control, and compliance with professional maintenance is critical to the long-term success of therapy. Once it is established that it is possible for the patient to maintain good oral health, site-specific assessment should be performed to determine if defects can be repaired. Additionally, assessment of the best treatment option for the individual patient and site should be undertaken. This assessment should include an evaluation of the implant and/or prosthetic

component mobility, peri-implant defect dimensions, and condition of the implant should be undertaken to allow for optimal customization of the treatment protocol.

Risk Factors for Peri-implant Diseases

In clinical practice, achieving optimal oral health and esthetic results of implant procedures is dependent upon the patient, site, and treatment-related factors. Several risk factors are known to affect the development of peri-implant diseases.4 Factors that can negatively impact implant health and treatment outcomes include: systemic inflammatory diseases, smoking status, poor plaque control, maintenance adherence, prosthetic design and occlusal overload, retained cement, soft tissue quality/quantity, and previous or active periodontal disease. Due to these risk factors, proper patient selection, site development, and treatment planning are key to achieving high success rates and identification of early clinical signs of disease is critical to successful intervention for peri-implant diseases (Figure 3).55

Systemic Diseases

Dental implants are generally elective surgical procedures and should be undertaken on patients who are systemically healthy enough to undergo elective, outpatient procedures. Some common systemic diseases may also directly affect the rates of implant survival. It has been shown that implant failure rates were similar for patients with well-controlled diabetes (HbA1C < 8%) and patients with ut diabetes; with failure rates in patients with

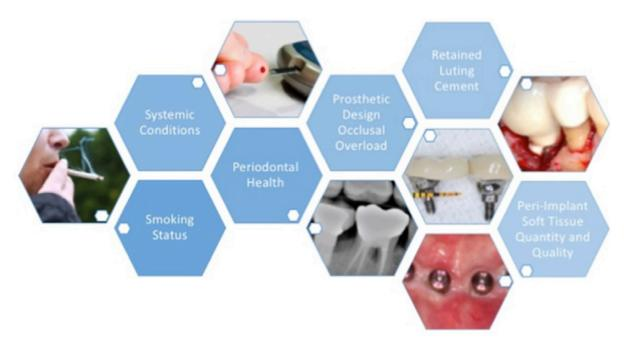

Figure 3. Risk factors for development of peri-implant diseases.

Type 2 diabetes overall demonstrating a marginally significant increase in failures.⁵⁶ Patients with uncontrolled diabetes may be poor implant and surgical candidates and demonstrate higher levels of early and late implant failures.⁵⁷ In humans, hyperglycemia is known to impair wound healing, impair host defense against pathogens, prolong the inflammatory response to injury, and impair new bone formation and bone repair. 57 The recommended osseointegration periods may be extended in diabetics due to this delay in wound healing caused by hyperglycemia.58 Future studies are needed to identify distinct cut-off points and quantify the risks, if any, associated with diabetes and development of peri-implantitis.

Osteoporosis may also potentially affect implant survival. Osteoporosis and osteopenia are diseases characterized by low bone mass and micro-architectural deterioration with a consequent increase in bone fragility and susceptibility to fracture. 59,60 Osteoporosis is diagnosed when bone mineral density (BMD) is 2.5 standard deviations or more below mean for age and gender-matched individuals and osteopenia is characterized as BMD between 1 and 2.5 standard deviations. 59,60

While osteoporosis/osteopenia have common risk factors with periodontal and peri-implant diseases, including cigarette smoking, dietary factors, and medications, periodontal disease has been independently associated with osteoporotic status. 61 Peri-implantitis, periodontal disease and osteoporosis are mediated by similar dysfunction in the bone remodeling process and the interaction between these diseases may be expected. Patients with osteoporosis demonstrated decreased alveolar and axial bone density and mass and thinner cortical bone than healthy counterparts. 62 To date, studies have not shown a definitive association of peri-implantitis with osteoporosis or osteopenia, although implant placement and use of bisphosphonate medications have been shown to potentially mitigate alveolar bone loss in osteoporotic patients.4,63-65

Smoking Status and/or Tobacco Cessation

Smoking has been shown to have many negative effects on the oral cavity and wound healing after procedures, such as reduction in neutrophil chemotactic response, vasoconstriction, alterations in innate and adaptive immune response, an increase in number or proportion of periopathogenic

bacteria, and a decrease in fibroblast number and collagen production.66 These effects of smoking can lead to chronic inflammation at periodontal and peri-implant tissues. Patients who smoke have been shown to have up to two times the failure rate of implants compared to non-smokers.⁶⁷ Smoking itself, independent of periodontal health, is a predisposing factor in implant failure and development of peri-implant diseases.⁶⁷ Smoking cessation is an important contributing factor to implant success; even though cessation cannot reverse past effects it can increase implant success rates to that of nonsmokers. 68 Supportive implant therapy in patients who smoke has also shown a benefit in reducing rates of peri-implantitis that is of larger magnitude than that seen in nonsmokers.69

Periodontal Health

Periodontal diseases affecting teeth can similarly affect implants. A history of periodontitis is a risk factor for periimplantitis. 4,70,71 The primary cause of inflammation around peri-implant tissues is the presence of anaerobic bacteria and their byproducts.⁷² Findings suggest that bacteria associated with periodontal disease and peri-implant diseases are similar and the principal pathogens in peri-implant disease are P gingivalis and A actinomycetemcomitans.73 Colonization of dental implants with these bacterial species has been shown to occur within the first 28 days after exposure to the oral environment and bacteria can be transferred from distant reservoirs at tooth sites within a patient's mouth. 74,75 Given the high prevalence of periodontal disease and the rate of tooth loss due to periodontal disease in adult patients, treatment of active periodontal disease and maintenance therapy of both natural dentition and/or dental implants is critical to overall implant success. 4,70

Plaque Control and Adherence to Regular Supportive Implant Therapy

Plaque control for the prevention and management of peri-implant mucositis is essential in the long-term maintenance of implants in health. ⁷⁶ Both patient-performed and professional plaque control can result in a reduction in clinical signs of peri-

implant inflammation. Additionally, partially edentulous patients demonstrate higher rates of periopathogenic bacteria compared to fully edentulous patients likely resulting from transfer of bacteria and, in particular, pathogenic bacterial species from tooth sites to dental implant sites. 76 Therefore, regular maintenance protocols which reduce overall bacterial loads are critical to reduce the transmission of periodontal pathogenic bacteria from active periodontal sites to implant sites in same mouth.⁷⁷ Adherence to regular professional maintenance is key to detect and manage implants that are ailing or failing.76 A lack of adherence to supportive periimplant therapies results in significantly higher frequencies of sites with mucosal inflammation and peri-implant bone loss. Therefore, tailored supportive peri-implant therapies, such as reinforcement of personalized oral hygiene instructions combined with professional implant and/or tooth cleaning, should be an integral part of implant therapy.⁷⁶

Prosthetic Design and Occlusal Load

It has been postulated that mechanical overloading is a contributing factor to many instances of peri-implant bone loss and late implant failures.⁷⁸ Occlusal load is influenced by prosthetic design but hard to study due to lack of quantification of overload. Some studies indicate that micromotion at the implant-abutment interface compromises the establishment of implant osseointegration during early healing⁷⁹ and that implants that have off-axis forces, such as a cantilever design demonstrate more peri-implant bone loss after loading. 78,79 Despite being difficult to quantify occlusal overload in the literature, a systematic review concluded that occlusal overloading was associated with peri-implant marginal bone loss caused by microtrauma concentrated at the marginal bone.80 It follows that prostheticallydriven and biologically executed treatment planning as well as assessment of occlusal load. including inspection of implant prostheses for signs of potential grinding and other parafunctional habits and occlusal adjustment or prosthetic replacement when premature contacts or interferences are present should be undertaken during the maintenance phase to insure optimal dental implant health.³³

Retained Cement

Retained cement has been indicated in a large number of peri-implant disease cases. Many dental implant cements are radiolucent and residual cement may not be detected radiographically, particularly if present on the buccal and/or lingual of the fixture. Residual cement may be rough and allow bacterial attachment and, subsequently, periimplant inflammation.81 Prosthesis design in combination with the additional irritant of subgingival cement may promote incomplete plague removal due to the creation of noncleansable sites.82 Peri-implant disease prevalence is significantly higher at fixtures with cement-retained versus screw-retained restorations^{81,83} and in a case-control study. within a group of implants with diagnosed periimplantitis, 81% had excess cement present compared to no retained cement found at healthy, control implants.84 Due to excess cement being a possible risk factor for periimplant disease, it may be advisable to use screw-retained restorations when possible, practice techniques to avoid excess cement, allow for adequate soft tissue healing prior to seating of a permanent restoration, and allow for early follow up after initial restorative cementation to detect any early signs of cement retention.

Peri-implant Soft Tissue Quality/Quantity

While current evidence on the importance of keratinized and/or attached mucosa around teeth and implants for their health and survival is equivocal, it has been proposed that the establishment of a circumferential seal of tightly packed collagen around the implantoral cavity interface may improve long-term implant success.85 Implant survival rates have been shown to be equivalent for implants placed in keratinized and alveolar mucosa, but increased radiographic bone loss and higher levels of gingival inflammation are associated with a lack of keratinized mucosa.86 Furthermore, increasing bands of keratinized peri-implant mucosa have been associated with improved clinical outcomes, particularly in individuals with erratic compliance to implant maintenance.87 While there are no definitive studies to conclude that there is a benefit when implants have an adequate band of fixed and/or keratinized mucosa, in patients

with other risk factors, including increased plaque accumulation and previous history of periodontitis, increased keratinized and/or fixed mucosa may be protective to allow for personal and professional plaque removal. 86,88

Current Treatment Strategies for Perimplant Diseases

Peri-implant mucositis is a reversible condition of the soft tissues around an implant and implants exhibiting inflammation limited to soft tissue and implants with peri-implant mucositis are sometimes described as "ailing" implants.33 Clinical signs of peri-implant mucositis include presence of bleeding on probing, swelling of the peri-implant mucosa, increase of probing depth (pseudopockets), and/or erythema of surrounding tissues.89 Peri-implantitis is a bacterially-initiated, inflammatory condition of the tissues around osseointegrated implants characterized by progressive loss of supporting bone that is verified by radiographs and clinical signs of inflammation (bleeding and/ or suppuration on probing).90 Implants with peri-implantitis are often categorized as "failing" implants and when these implants are refractory to treatment and/or present with clinical mobility they are classified as "failed."91 Implants can fail at various stages in treatment and function. When implants fail due to lack of initial osseointegration, this is referred to as early implant failure. Early failures are influence by patient-specific impaired healing responses, acute infection, premature loading, and/or surgical trauma. 92 Late failure of implants occurs after the initial phase of osseointegration, remodeling and loading. Late failures are associated with occlusal overload, fixture or prosthetic fracture, and peri-implant disease.93 Peri-implantitis has been seen in a mean of 22% of implants in place and has been noted in 10% of implants and 20% of implant patients within 10 years of surgical implant placement.^{3-6,90} When either peri-implant mucositis or peri-implantitis is detected, it is imperative to initiate therapeutic intervention as soon as possible.11

Successful therapy to treat peri-implantitis can be assessed in a number of ways. Ideally, resolution of disease would mean absence of clinical inflammation (bleeding on probing) and a lack of progressive bone loss and/

or regeneration of lost tissues. 44,45 At sites with peri-implant mucositis, biofilm control and adequate implant maintenance can reestablish implant health.^{55,94} A systematic review examining various methods to treat peri-implant disease included studies that reported on implant loss, mean probing depth, % of sites or implants with bleeding and/or suppuration on probing, and radiographic bone levels at 12 months (or longer) following treatment. Successful treatment outcomes were defined as: implant survival with no mean probing depths ≥ 5 mm and no further bone loss 12 months after treatment. 44,45 Non-surgical treatment included debridement using manual or ultrasonic instruments, laser treatments in conjunction with local debridement, and adjunctive systemic or local application of antimicrobial agents. 44,45 Successful treatment outcomes for nonsurgical therapy ranged from 0%-84%. 95-97 Generally, these therapies were not successful at sites with initial peri-implantitis demonstrating extensive bone loss and/or deep probing depths.95 At these sites, additional surgical intervention has been demonstrated to be necessary.95 Surgical treatment of periimplantitis included regenerative protocols, access surgery, and resective surgery. 98-106 The success rates for regenerative surgery ranged from 0-100% 98-102,104,105 and included treatments of bone grafting without membrane using xenograft, autograft, or combination, 99,100 using non-resorbable membranes alone,98 resorbable membrane in combination with bone graft materials, 99,100 or bone grafting in combination with subepithelial connective tissue graft. 101,102,104 Non-resorbable membranes included in this

analysis had a high rate of exposure and did not demonstrate significant clinical improvements. ⁹⁸ Access surgery using curettes for debridement of implant surface and saline soaked gauze for surface decontamination had success rate of 88% in achieving implant stability over time. ¹⁰³ Resective surgery alone demonstrated success rate of 0% due to bone loss over 3 years, while implantoplasty with resective surgery had success rate of 100% and bone level remained unchanged over 3 years. ^{105,106} However, few implants were included in each group of treatment modalities and definitive identification of a superior therapy cannot be made from the current data.

Laser Therapy around Ailing/Failing Dental Implants

Although the long-term success of dental implants is relatively high and their function and utility have been widely documented, peri-implant diseases, including peri-implant mucositis and peri-implantitis, are common and can prove to be a clinical conundrum for practitioners. Laser, which is an acronym for "light amplification through stimulation of emission radiation", therapy may be one of the therapeutic approaches to treat peri-implant disease as an adjunct to nonsurgical or surgical periodontal therapy.²¹ Commercially available lasers that have been used for implant surface disinfection include: carbon dioxide (CO₂), diode, erbium yttrium aluminum garnet (Er:YAG), and neodymium yttrium aluminum garnet (Nd:YAG).^{21,107-109} Each laser generally has a fixed wavelength that determined the properties of the laser beam and its effects on tissues,

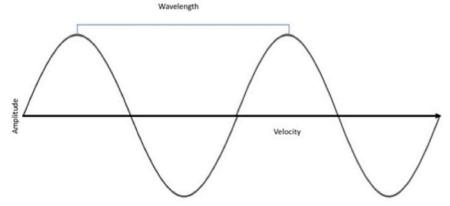

Figure 4. Laser beam wavelength is one complete oscillation of the wave above the velocity axis. The most common range of wavelengths for lasers used in periodontology and implant dentistry ranges from 400 – 10,600 nm.

Table 2. Laser types commonly used to treat peri-implant diseases and their properties.

Laser Type	Wavelength	Chromophore	Classification
Diode	450-1064 nm	Melanin, hemoglobin	Hot; soft tissue
Neodymium yttrium aluminum garnet (Nd:YAG)	1064 nm	Melanin, hemoglobin	Hot; soft tissue
Erbium yttrium aluminium garnet (Er:YAG)	2940 nm	Water, hydroxyapatite	Cold; hard or all tissue
Carbon dioxide (CO ₂)	9300 to 10,600 nm/td>	Water, hydroxyapatite	Hot or cold; soft or all tissue

materials, and microbes (Figure 4). For example, certain laser types are utilized and designed to target certain substances or tissues, known as chromophores. These may include: water, blood, pigmentation, cell types, collagen, bone, minerals, and/or bacteria (Table 2).

Positive treatment outcomes have been recorded in many investigations of laser therapy for peri-implant diseases, confounding risk factors, short follow up periods, and lack of homogeneity and/or transparency in the laser therapy protocols may not allow generalizability of the current data. Benefit of adjunctive laser therapy for peri-implantitis has been demonstrated out to 3 months, but longer term benefits have not been fully elucidated.¹¹⁰ Current evidence also demonstrates inconsistent data regarding laser reduction of bacterial loads on tooth surfaces beyond that achieved with nonsurgical periodontal therapy alone. 110-112 While further controlled, long-term studies are necessary to determine the overall efficacy of laser therapy in the treatment of periimplant diseases, there is data regarding the short-term benefit of laser therapy. 18,19

Types of Laser Therapy Utilized for Perimplant Therapy

Carbon dioxide (CO₂) lasers have a wavelength

between 9300-10,600 nm. The medium to create the laser beam is a gas that is cooled with either air or water. The laser wavelength is absorbed by water molecules and hydroxyapatite. *In vitro* studies have demonstrated that continuous CO₂ laser use on titanium surfaces may damage the surface topography and/or heat up the titanium metal, but these deleterious effects may not be the case when these lasers are used in a pulsed setting.¹⁰⁹

Diode lasers operate in the 800-1064 nm wavelength range. Diode laser mediums are semiconductor crystals and they target pigment in tissues and materials. Diode lasers may have to be "activated" using pigmented materials. Diode lasers have been used in combination with phenothiazine chloride dye, sometimes referred to as photodynamic therapy, to treat peri-implant diseases. 109

Erbium yttrium aluminum garnet (Er:YAG) lasers operate at 2940 nm and have solid crystal mediums. These lasers are primarily absorbed in water and may be used as both hard and soft tissue lasers. Absorption of the laser beams occurs in hard tissues and titanium, which could lead to increased temperatures and/or surface melting if used at certain settings.¹⁰⁹

Neodymium yttrium aluminum garnet (Nd:YAG) lasers use a solid crystal medium and have a wavelength of 1064 nm. Nd:YAG lasers are poorly absorbed by water and penetrate into soft tissues, allowing for their use at perimplant soft tissues.¹⁰⁹

Lasers as an Adjunct to Non-surgical and Surgical Peri-implant Therapy

A variety of peri-implant treatments have been proposed including: nonsurgical therapy, open flap debridement, resective and regenerative procedures, implantoplasty, lasers for implant surface decontamination, and a combination of these therapies. 113 It has been shown that peri-implant mucositis can be treated using non-surgical treatment, 55,94 but peri-implantitis generally requires surgical interventions. 45,114,115 Adjunctive use of laser therapy has been shown to result in decreases in clinical signs of inflammation at 3 months¹¹⁰ and bleeding on probing at six months after treatment, but the effect on other clinical parameters demonstrated minimal benefit.^{18,19} While the preponderance of the current literature body presented does not present definitive findings demonstrating a clinical or microbiological improvement after adjunctive laser therapy, laser therapy with appropriate wavelength and settings can be used effectively to detoxify titanium surfaces without alteration of the surface morphology.^{20,116-118} Additionally, some of the risks of laser therapy may be mitigated by the use of photodynamic therapy (PDT), which uses low-level laser therapy to perform surface decontamination. Recent in vitro studies have indicated that PDT may be more efficient than standard laser disinfection protocols without many of the associated risks. 119 Additionally, given the current evidence, only Er:YAG, diode, and CO₂ lasers can be reliably assessed. 18,19,120 Given the decreased risk of damage to tissues

and implants with the use of appropriate time, wavelength, presence of cooling and laser power and the ability of the lasers to detoxify titanium surfaces, they may be a viable adjunctive therapy with nonsurgical and surgical implant treatment, although additional investigations are necessary to standardize protocols and classify expected outcomes.

Clinical Decision Making for Treatment of Patients with Peri-implant Diseases

Complications affecting implants are common and of concern for patients and practitioners alike. Proper maintenance of implants to insure health as well as identification and treatment of prosthetic and biologic complications is critical to the long-term function, esthetics, phonetics, and health of patients who have received endosseous dental implants for tooth replacement. It has been a great challenge of clinicians to properly manage and treat periimplant disease. The decision tree presented here (Figure 5) was fabricated to guide treatment of these diseases and to possibly intervene at an earlier time point. It was found that other decision trees and case reports in the literature had shortcomings of starting their initial treatment at later steps of the disease process, like mobility. When treating periimplant conditions, it is critically important to recognize peri-implant disease at the earliest stage of disease to start treatment immediately to reduce clinical signs of inflammation and progressive attachment loss. If peri-implant disease is identified, clinical decisions for nonsurgical and surgical intervention to treat that disease must be undertaken in a systematic manner. The decision tree in Figure 5 may help guide the management of clinical complications with implant therapy, such as peri-implant mucositis, peri-implantitis, and loss of osseointegration.

Summary

Peri-implant health, peri-implant mucositis, and peri-implantitis are distinct entities and present with distinct clinical and microbiologic findings. Ongoing appropriate implant maintenance and examination as well as early identification of peri-implant disease and treatment of reversible inflammation in periimplant mucositis with nonsurgical therapy is critical for optimal outcomes of implant therapy. In cases where implants demonstrate periimplantitis, adjunctive laser therapy may allow for enhanced debridement of the peri-implant defects. Further, selecting appropriate lasers for the treatment to be rendered and standardized protocols may aid in augmenting peri-implant treatment results. To facilitate diagnosis and treatment of peri-implant diseases, a decision matrix was formulated to allow for identification and treatment for ailing/failing implants. More studies are needed to quantify best treatment options in the varying clinical scenarios seen in practice.

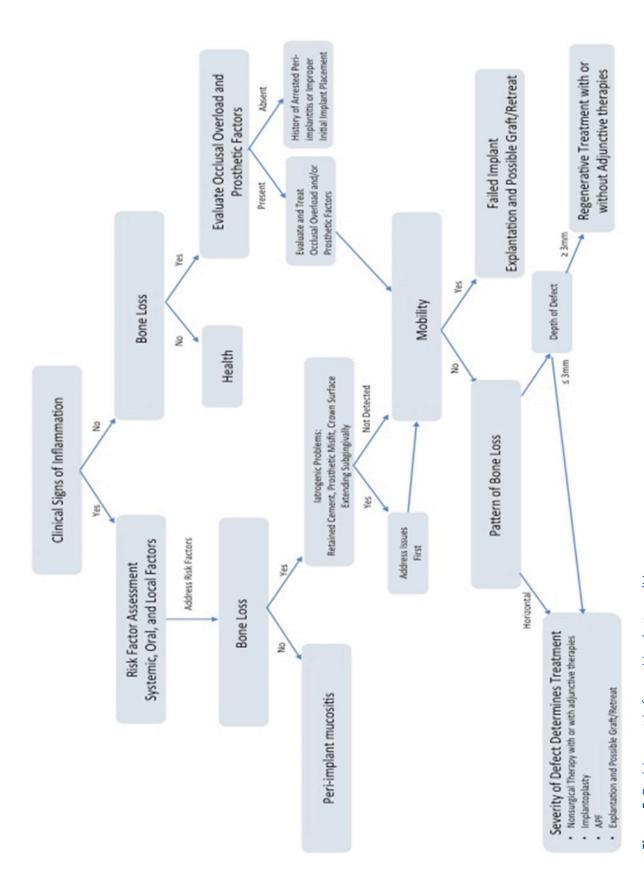

Figure 5. Decision matrix for peri-implant conditions.

Course Test Preview

To receive Continuing Education credit for this course, you must complete the online test. Please go to: www.dentalcare.com/en-us/professional-education/ce-courses/ce564/start-test

1.	How many implants are placed annually in the US? A. 500,000 B. 1 million C. 5 million D. 15 million
2.	Definitive treatment of peri-implantitis has proven difficult and disease has been shown to recur in up to% of cases, depending upon the treatment modality used. A. 50% B. 60% C. 80% D. 100%
3.	Peri-implant mucositis is defined as clinical inflammation without progressive bone loss and it has been observed in up to% of subjects with dental implants. A. 10% B. 27% C. 47% D. 65%
4.	Healthy peri-implant mucosa is comprised of: A. A core of connective tissue covered by either keratinized or non-keratinized epithelium B. Connective tissue with significant inflammatory infiltrate C. Keratinized mucosal epithelium only D. A core of connective tissue with pseudostratified columnar epithelium
5.	Peri-implant mucositis is reversible, the inflammatory lesion seen in experimental peri-implant mucositis is that seen in experimental gingivitis of the same chronicity and with similar clinical signs. A. Larger Than B. Similar To C. Smaller Than
6.	All of the following have been associated with an increased risk of peri-implantitis, EXCEPT one. Which one is the exception? A. Smoking cessation B. Poor plaque control C. maintenance adherence D. Periodontal disease
7.	Failure rates for dental implants are increased in smokers up to times. A. 1.5 B. 2 C. 5 D. 10

8.	How long does it take for periopathogenic bacteria to colonize dental implant				
	components after their exposure to the oral environment?				

- A. 14 days
- B. 28 days
- C. 3-6 months
- D. 12-24 months
- 9. In a case-control study, _______% of healthy implants and _______% of those diagnosed with peri-implantitis demonstrated retained cement upon surgical evaluation?
 - A. 7%; 76%
 - B. 25%: 88%
 - C. 0%; 81%
 - D. 14%; 94%

10. LASER is an acronym for:

- A. Light Amplification through Stimulation of Emission Radiation
- B. Light Augmentation Secondary to Emitted Radiation
- C. Light Agitation with Stagnation of Emission Radiation
- D. Light Alteration through Shifting of Emitted Radiation

11. Target tissues for lasers are also known as:

- A. Wavelengths
- B. Elements
- C. Chromophores
- D. Radiophores

12. Consider the following two statements:

Laser beam wavelength is one complete oscillation of the wave above the velocity axis. The most common range of wavelengths for lasers used in periodontology and implant dentistry ranges from 400 – 10,600 nm.

- A. Both statements are true.
- B. The first statement is true, the second statement is false.
- C. The first statement is false, the second statement is true.
- D. Both statements are false.

13. The term "photodynamic therapy" refers to:

- A. The use of two different types of lasers at once
- B. The use of lasers in combination with antimicrobial topical medicaments
- C. The use of CO₂ laser therapy during surgical debridement
- D. The use of diode lasers in combination phenothiazine chloride dye

14. Which of the following statements is true about Nd:YAG lasers:

- A. Absorption of the laser beam from Nd:YAG lasers occurs in hard tissues and titanium
- B. Nd:YAG lasers are poorly absorbed by water and penetrate into soft tissues
- C. The medium to create the laser beam is a gas that is cooled with either air or water
- D. Nd:YAG lasers may have to be activated using pigmented materials

15.	Adjunctive use of laser therapy	has been shown to result in decreases i	n clinical signs
	of inflammation out to	months and bleeding on probing at	months
	after treatment.		
	A. Six, Twelve		

B. Six, Eighteen
C. Three, Six
D. Three, Twelve

References

- 1. Buser D, Ingimarsson S, Dula K, et al., Long-term stability of osseointegrated implants in augmented bone: a 5-year prospective study in partially edentulous patients. Int J Periodontics Rest Dent 2002; 22: 109-117.
- 2. ADA Patient Smart. Patient Education Center. Accessed February 3, 2022
- 3. Zitzmann NU and Berglundh T. Definition and prevalence of peri-implant diseases. J Clin Periodontol 2008; 35(8 Suppl): 286-291.
- 4. Schwarz F, Derks J, Monje A, Wang H-L. Peri-implantitis. Proceedings from the 2017 World Workshop. J Periodontol 2018; 89(Suppl 1): S267-S290.
- 5. Roos-Jansâker AM, Lindahl C, Renvert H, Renvert C. Nine- to fourteen-year follow-up of implant treatment. Part II: presence of peri-implant lesions. J Clin Periodontol 2006; 33: 290-295.
- 6. Derks J, Tomasi C. Peri-implant health and disease. A systematic review of current epidemiology. J Clin Periodontol 2015; 42(Suppl 16): S158-S171.
- 7. Zitzman NU, Berlundh T, Marinello CP, Lindhe J. Experimental peri-implant mucositis in man. J Clin Periodontol 2001; 28: 517-523.
- 8. Salvi GE, Aglietta M, Eick S, Sculean A., Lang NP, Ramseier CA. Reversibility of experimental periimplant mucositis compared with experimental gingivitis in humans. Clin Oral Implants Res 2012; 23: 182-190.
- 9. Heitz-Mayfield L, Salvi G. Peri-implant mucositis. J Periodontol 2018; 89(Suppl 1): S257-S266.
- 10. Salvi GE, Zitzmann NU. The effects of anti-infective preventive measures on the occurrence of biologic implant complications and implant loss: a systematic review. Int J Oral Maxillofac Implants 2014; 29(Suppl): 292-307.
- 11. Esposito M, Hirsch JM, Lekholm U, Thomsen P. Biological factors contributing to failures of osseointegrated oral implants. (II). Etiopathogenesis. Eur J Oral Sci 1998; 106: 721-764.
- 12. Academy Report: AAP. Rosen P, Clem D, Cochran D, et al., Peri-implant mucositis and peri-implantitis: a current understanding of their diagnoses and clinical implications. J Periodontol 2013; 84: 436-443.
- 13. Shibli JA, Melo L, Ferrari DS, et al., Composition of supra- and subgingival biofilm of subjects with healthy and diseased implants. Clin Oral Implants Res 2008; 19: 975-982.
- 14. Esposito M, Grusovin MG, Worthington HV. Treatment of peri-implantitis: what interventions are effective? A Cochrane systematic review. Eur J Oral Implantol 2012; 5 Suppl: S21-41.
- 15. Hammerle CH, Fourmoussis I, Winkler JR, et al., Successful bone fill in late peri-implant defects using guided tissue regeneration. A short communication. J Periodontol 1995; 66: 303-308.
- 16. Mailoa J, Lin G-H, Chan H-L, et al., Clinical outcomes of using lasers for peri-implantitis surface detoxification: A systematic review and meta-analysis. J Periodontol 2014; 85: 1194-1202.
- 17. Kotsakis GA, Konstantinidis I, Karoussis IK, et al., Systematic review and meta-analysis of the effect of various laser wavelengths in the treatment of peri-implantitis. J Periodontol 2014; 85: 1203-1213.
- 18. Lin G-H, López del Amo FS, Wang H-L. Laser therapy for treatment of peri-implant mucositis and peri-implantitis: An American Academy of Periodontology best evidence review. J Periodontol 2018; 89: 766-782.
- 19. Chambrone L, Wang H-L, Romanos GE. Antimicrobial photodynamic therapy for the treatment of periodontitis and peri-implantitis: An American Academy of Periodontology best evidence review. J Periodontol 2018; 89: 783-803.
- 20. Geisinger ML, Holmes CM, Vassilopoulos PJ, Geurs NC, Reddy MS. Is Laser Disinfection an Effective Adjunctive Treatment to Bone Augmentation for Peri-implantitis? A review of current evidence. Clin Adv Periodont 2014; 4(4): 274-279. Accessed January 14, 2019.
- 21. Mills MP, Rosen PS, Chambrone L, Greenwell H, et al. American Academy of Periodontology best evidence consensus statement on the efficacy of laser therapy used alone or as an adjunct to non-surgical and surgical treatment of periodontitis and peri-implant diseases. J Periodontol 2018: 89:737-742.
- 22. Clem DS, Wang H-L, Froum SJ. Where is dentistry today regarding the treatment of peri-implant disease? Compendium Cont Educ Dent 2018; 39(1): 16. February 3, 2020.

- 23. Albrektsson T, Isidor F. Consensus report of session IV. In: Lang NP, Karring T, eds. Procedings of the 1st European Workshop on Periodontology. London: Quintessence Publishing; 1994: 365-369. Accessed February 3, 2020.
- 24. Albrektsson T, Isidor F. Consensus report of session IV. In: Lang NP, Karring T, eds. Procedings of the 1st European Workshop on Periodontology. London: Quintessence Publishing; 1994: 365-369. Accessed February 3, 2020.
- 25. Van Winkelhoff AJ, Goené RJ, Benschop C, Folmer T. Early colonization of dental implants by putative periodontal pathogens in partially edentulous patients. Clin Oral Implants Res. 2000 11: 511-520.
- 26. Quirynen M, Vogels R, Peeters W, et al., Dynamics of initial subgingival colonization of 'pristine' peri-implant pockets. Clin Oral Implants Res 2006; 33: 49-52.
- 27. Klinge B, Hultin M, Berglundh T. Peri-implantitis. Dent Clin North Am 2005; 49: 661-676.
- 28. Mombelli A, Lang NP. The diagnosis and treatment of peri-implantitis. Periodontol 2000 1998; 17: 63-76.
- 29. Schwarz F, Sculean A, Rothamel D, et al., Clinical evaluation of an Er:YAG laser for nonsurgical treatment of peri-implantitis: a pilot study. Clin Oral Implants Res 2005; 16: 44-52.
- 30. Roos-Jansâker AM, Renvert S, Egelberg J. Treatment of peri-implant infections: a literature review. J Clin Periodontol 2003; 30: 467-485.
- 31. Gosau M, Hahnel S, Schwarz F, et al., Effect of six different peri-implantitis disinfection methods on in vivo human oral biofilm. Clin Oral Implants Res 2010; 21: 866-872.
- 32. Brånemark PI, Hansson BO, Adell R, Breine U, Lindström J, Hallen O, Ohman A. Osseointegrated implants in the treatment of the endentulous jaw. Experience from a 10-year period. Scand J Plast Reconstr Surg Suppl 1997; 16: 1-132.
- 33. Ashey ET, Covington LL, Bishop BG, Breault LG. Ailing and Failing Endosseous Dental Implants: A Literature Review. J Contemp ent Pract 2003; 4(2): 1-12.
- 34. Mombelli A, Müller N, Cionca N. The epidemiology of peri-implantitis. Clin Oral Implants Res 2012; 23(Suppl 6): 67-76.
- 35. Dierks J and Tomasi C. Peri-implant helath and disease: A systematic review of current epidemiology. J CLin Periodontol 2015; 42(Suppl 16): S158-S171.
- 36. Fransson C, Wennström J, Tomasi C, Berglundh T. Extent of peri-implantitis associated bone loss. J Clin Periodontol 2009; 36: 357-363.
- 37. Atieh MA, Alsabeeha NH, Faggion CM Jr. Duncan WJ. The frequency of peri-implant diseases: A systematic review and meta-analysis. J Periodontol 2013; 84: 1586-1598.
- 38. Sgolastra F, Petrucci A, Severina M, Gatto R, Monaco A. Periodontitis, implant loss and periimplantitis: A meta-analysis. Clin Oral Implants Res 2015; 26: e8-e16.
- 39. Clementini M, Rossetti PH, Penarrocha D, Micarelli C, Bonachela WC, Canullo L. Systemic risk factors for peri-implant bone loss: A systematic review and meta-analysis. Int J Oral Maxillofac Surg 2014; 43: 323-334.
- 40. Pontorieo R, Tonelli MP, Carnevale G, Mombelli A, Nyman SR, Lang NP. Experimentally induced peri-implant mucositis. A clinical study in humans. Clin Oral Implants Res 1994;5: 254-259
- 41. Schwendicke F, Tu Y-K, Stolpe M. Preventing and Treating Peri-implantitis: A Cost-effectiveness analysis. J Periodontol 2015: 86: 1020-1029.
- 42. Lang NP, Brägger U, Walther D, Beamer B, Kornman KS. Ligature-induced peri-implant infection n cynomolgus monkeys. Clin Oral Implants Res 1993; 4: 2-11.
- 43. Lindhe J, Berglundh T, Ericsson I, et al. Experimental breakdown of peri- implant and periodontal tissues. A study in the beagle dog. Clin Oral Implants Res. 1992;3:9–16.
- 44. Grusovin MG, Coulthard P, Worthington HV, Esposito M. Maintaining and recovering soft tissue health around dental implants: a Cochrane systematic review of randomized controlled clinical trials. Euro J Oral Implantol 2008; 1(1): 11-22.
- 45. Heitz-Mayfield LJ, Mombelli A. The Therapy of Peri-implantitis: A systematic review. Int J Oral Maxillofac Implant 2014; 29(Suppl): 325-345.
- 46. Renvert S, Persson GR, Pirih FQ, Camargo PM. Peri-implant health, peri-implant mucositis, and peri-implantitis: Case definitions and diagnostic considerations. Proceedings from the 2017

- World Workshop for Classification of Periodontal and Peri-Implant Diseases and Conditions. J Periodontol 2018; 89(Suppl 1): S304-S312.
- 47. Araujo MG and Lindhe J. Peri-implant health. J Periodontol 2018; 89(Suppl 1): S249-S256.
- 48. Meyer S, Giannopoulou C, Courvoisier D, Schimmel M, Müller F, Mombelli A. Experimental mucositis and experimental gingivitis in persons aged 7 or over. Clinical and biological responses. Clin Oral Implants Res 2017; 28(8): 1005-1012.
- 49. Heitz-Mayfield LJ. Peri-implant diseases. Diagnosis and risk indicators. J Clin Periodontol 2008; 35: 292-304.
- 50. Sanz M, Chapple IL. Clinical research on peri-implant diseases: consensus report of working group 4. J Clin Periodontol 2012; 39(Suppl. 12): 202-206.
- 51. Tomasi C, Derks J. Clinical research of peri-implant diseases—quality of reporting, case definitions and methods to study incidence, prevalence, and risk factors of peri-implant diseases. J Clin Periodontol 2012: 39(Suppl. 12): 207-223.
- 52. Lindhe J, Meyle J, Group DoEWoP. Peri-implant diseases: consensus report of the Sixth European Workshop on Periodontology. J Clin Periodontol 2008; 35(Suppl 8): 282-285.
- 53. Schwarz F, Derks J, Monje A, Wang H-L. Peri-implantitis. J Periodontol 2018; 89(Suppl 1: S267-S290.
- 54. Carcuac O, Berglundh T. Composition of human peri-implantitis and periodontitis lesions. J Dent Res 2014; 93: 1083-1088.
- 55. Curtis DA, Lin G-H, Fishman A, et al. Patient-centered risk assessment in implant treatment planning. Int J Oral Maxillofac Impl 2019; 34: 506-520.
- 56. Morris, H F. Implant survival in patients with type 2 diabetes: placement to 36 months. Ann Periodontol 2000: 5: 157-177.
- 57. Iacopino AM. Periodontitis and diabetes interrelationships: role of inflammation. Ann Periodontol 2001; 6:125–37.
- 58. Oates TW, Huynh-Ba G, Vargas A. A critical review of diabetes, glycemic control, and dental implant therapy. Clin Oral Implants Res 2013;24(2):117–27.
- 59. Kanis JA. Assessment of fracture risk and its application to screening for postmenopausal osteoporosis: synopsis of a WHO report. WHO Study Group. Osteoporos Int 1994: 4: 368–381.
- 60. Kanis JA, Melton LJ III, Christiansen C, Johnston CC, Khaltaev N. The diagnosis of osteoporosis. J Bone Miner Res 1994: 9: 1137–1141.
- 61. Geurs, N. C. Osteoporosis and periodontal disease. Periodontology 2000 2007; 44: 29-43.
- 62. Wehren LE. The epidemiology of osteoporosis and fractures in geriatric medicine. Clin Geriatr Med 2003: 19: 245–258.
- 63. Ruggiero SL, Mehrotra B, Rosenberg TJ, Engroff SL. Osteonecrosis of the jaws associated with the use of bisphosphonates: a review of 63 cases. Int J Oral Maxillofac Surg 2004: 62: 527–534.
- 64. Kribbs PJ, Smith DE, Chesnut CH Jr. Oral findings in osteoporosis. Part I: measurement of mandibular bone density. J Prosthet Dent 1983: 50: 576–579.
- 65. Geurs NC, Lewis CE, Jeffcoat MK. Osteoporosis and periodontal disease progression. Periodontol 2000 2003: 32: 105–110.
- 66. Johnson, G. K. and Guthmiller, J. M. (2007), The impact of cigarette smoking on periodontal disease and treatment. Periodontol 2000, 44: 178-194.
- 67. Bain CA. Implant installation in the smoking patient. Periodontol 2000 2003: 33: 185-193
- 68. Lambert PM, Morris HF, Ochi S. The influence of smoking on 3-year clinical success of osseointegrated dental implants. Ann Periodontol 2000: 5: 79-89.
- 69. Schwendicke F, Tu Y-K, Stolpe M. Preventing and Treating Peri-implantitis: A Cost-effectiveness analysis. J Periodontol 2015: 86: 1020-1029.
- 70. Academy report: peri-implant mucositis and peri-implantitis: a current under- standing of their diagnoses and clinical implications. J Periodontol 2013;84(4): 436–443
- 71. Roccuzzo M, DeAngelis N, Bonino L, Aglietta M. Ten-year results of a three-arm prospective cohort study on implants in periodontally compromised patients. Part 1: implant loss and radiographic bone loss. Clinical Oral Imp Res 2010; 21 (5): 490-496.
- 72. Mombelli A, Lang NP. The diagnosis and treatment of peri-implantitis. Periodontol. 2000.

- 1998:17:63-76.
- 73. Ata-Ali J, Candel-Marti M, Flichy-Fernandez A, et al. Peri-implantitis: associated microbiota and treatment. Med Oral Patol Oral Cir Bucal 2011;16(7):e937–43.
- 74. Renvert S, Roos-Jansaker AM, Lindahl C, et al. Infection at titanium implants with or without a clinical diagnosis of inflammation. Clin Oral Implants Res. 2007;18:509–516.
- 75. Quirynen M, Vogels R, Peeters W, et al. Dynamics of subgingival colonization of 'pristine' periimplant pockets. Clin Oral Implants Res 2006;17(1):25–37.
- 76. Ramanauskaite, A. The Efficacy of Supportive Peri-Implant Therapies in Preventing Peri-Implantitis and Implant Loss: a Systematic Review of the Literature. J Oral Maxillofac Res 2016; 7(3), p. e12.
- 77. Gouvoussis J, Sindhusake D, Yeung S. Cross-infection from periodontitis sites to failing implant sites in the same mouth. Int J Oral Maxillofac Implants. 1997 Sept-Oct;12(5):666-73.
- 78. Esposito M, Hirsch JM, Lekholm U, Thomsen P. Biological factors contributing to failures of osseointegrated oral implants I. Success crtieria and epidemiology. Eur J Oral Sci 1998; 106: 527-551.
- 79. Szmukler-Moncler S, Salama H, Reingewirtz Y, Dubruille JH. Timing of loading and effect of micromotion on bone-dental implant interface: review of experimental literature. J Biomed Mater Res.1998; 43: 192-203.
- 80. Fu JH, Hsy YT, Wang HL. Identifying occlusal overload and how to deal with it to avoid marginal bone loss around implants. Eur J Oral Implantol 2012; 5(Suppl): S91–103.
- 81. Staubli N, Walter C, Schmidt JC, Weiger R, Zitzmann NU. Excess cement and the risk of perimplant disease-a systematic review. Clin Oral Implants Res 2017; 28(10): 1278-1290.
- 82. Roberston K, Shabazian T, MacLeod S. Treatment of peri-implantitis and the failing implant. Dent Clin N Am 2015; 59: 329-343.
- 83. Linkevicius, T., Puisys, A., Vindasiute, E., Linkeviciene, L. & Apse, P. (2013) Does residual cement around implant-supported restorations cause peri- implant disease? A retrospective case analysis. Clinical Oral Implants Research 24: 1179–1184
- 84. Wilson T. The positive relationship between excess cement and peri-implant dis- ease: a prospective clinical endoscopic study. J Periodontol 2009; 80(9): 1388–92.
- 85. Brånemark PI, Hansson BO, Adell R, Breine U, Lindström J, Hallen O, Ohman A. Osseointegrated implants in the treatment of the endentulous jaw. Experience from a 10-year period. Scand J Plast Reconstr Surg Suppl 1997; 16: 1-132.
- 86. Albrektsson T, Zarb G, Worthington DP, Eriksson R. The long-term efficacy of currently used dental implants. A review and proposed criteria of success. Int J Oral Maxillofac Implants 1986:1:11-25.
- 87. Monje A, Blasi G. Significance of keratinized mucosa/gingiva on peri-implant and adjacent periodontal conditions in erratic maintenance compliers. J Periodontol. 2019; 90: 445-453.
- 88. Avila-Ortiz G, Gonzalez-Martin O, Couso-Queiruga E, Wang HL. The peri-implant phenotype. J Periodontol 2020; 91(3): 283-288
- 89. Tonetti MS, Schmid J. Pathogene-sis of implant failures. Periodontol. 2000. 1994;4:127–138.
- 90. Mombelli A, Müller N, Cionca N. The epidemiology of peri-implantitis. Clin Oral Implants Res 2012; 23(Suppl 6): 67-76.
- 91. Misch CE, Perel ML, Wang HL, et al. Implant success, survival, and failure: The International Congress of Oral Implantologists (ICOI) Pisa Consensus Conference. Implant Dent. 2008;17:5–15.
- 92. Tonetti MS. Risk factors for osseo-disintegration. Periodontol. 2000. 1998; 17:55-62.
- 93. Becker W, Becker BE, Newman MG, et al. Clinical and microbiologic findings that may contribute to dental implant failure. Int J Oral Maxillofac Implants. 1990; 5:31–38.
- 94. Lang NP, Berglundh T, Heitz-Mayfield LJ, Pjetursson BE, Salvi GE, Sanz M. Consensus statements and recommended clinical procedures regarding implant survival and complications. Int J Oral Maxillofac Implants. 2004; 19(Suppl):150–154.
- 95. Schwarz F, Sculean A, Rothamel D, Schwenzer K, Georg T, Becker J. Clinical evaluation of an Er:YAG laser for nonsurgical treatment of peri-implantitis: A pilot study. Clin Oral Implants Res 2005;16:44–52.

- 96. MombelliA, FeloutzisA, BraggerU, LangNP. Treatment of peri-implantitis by local delivery of tetracycline. Clinical, microbiological, and radiological results. Clin Oral Implants Res 2001:12:287–294.
- 97. Salvi GE, Persson GR, Heitz-Mayfield LJA, Frei M, Lang NP. Adjunctive local antibiotic therapy in the treatment of peri-implantitis II: Clinical and radiographic outcomes. Clin Oral Implants Res 2007;18:281–285.
- 98. Augthun M, Richter E-J, Hauptmann S, Yildrim M. Untersuchungen zur Behandlung von tiefen periimplantären Knochentaschen mit ePTFE-Membranen. Z Zahnärztl Implantol 1992; 8: 246–250.
- 99. Roccuzzo M, Bonino F, Bonino L, Dalmasso P. Surgical therapy of peri-implantitis lesions by means of a bovine-derived xenograft: Comparative results of a prospective study on two different implant surfaces. J Clin Periodontol 2011; 38: 738–745.
- 100. Wiltfang J, Zernial O, Behrens E, Schlegel A, Warnke PH, Becker ST. Regenerative treatment of peri-implantitis bone defects with a combination of autologous bone and a demineralized xenogenic bone graft: A series of 36 defects. Clin Implant Dent Relat Res 2012; 14: 421–427.
- 101. Froum SJ, Froum SH, Rosen PS. Successful management of peri-implantitis with a regenerative approach: A consecutive series of 51 treated implants with 3- to 7.5-year follow-up. Int J Perio Rest Dent 2012; 32: 11–20.
- 102. Roos-Jansåker A-M, Renvert H, Lindahl C, Renvert S. Submerged healing following surgical treatment of peri-implantitis: A case series. J Clin Periodontol 2007; 34: 723–727.
- 103. Heitz-Mayfield LJA, Salvi GE, Mombelli A, Faddy M, Lang NP, Implant Complication Research G. Anti-infective surgical therapy of peri-implantitis. A 12-month prospective clinical study. Clin Oral Implants Res 2012; 23: 205–210.
- 104. Roos-Jansåker A-M, Renvert H, Lindahl C, Renvert S. Surgical treatment of peri-implantitis using a bone substitute with or without a resorbable membrane: A prospective cohort study. J Clin Periodontol 2007; 34: 625–632.
- 105. Romeo E, Ghisol M, Murgolo N, Chiapasco M, Lops D, Vogel G. Therapy of peri-implantitis with resective surgery. A 3-year clinical trial on rough screw-shaped oral implants. Part I: clinical outcome. Clin Oral Implants Res 2005; 16: 9–18.
- 106. Romeo E, Lops D, Chiapasco M, Ghisol M, Vogel G. Therapy of peri-implantitis with resective surgery. A 3-year clinical trial on rough screw-shaped oral implants. Part II: radiographic outcome. Clin Oral Implants Res 2007; 18: 179–187.
- 107. Cheng Y, Chen JW, Ge MK, Zhou ZY, Yin X, Zou SJ. Efficacy of adjunctive laser in non-surgical periodontal treatment: a systematic review and meta-analysis. Lasers Med Sci 2016; 31: 151-163.
- 108. Natto ZS, Aladmawy M, Levi PA Jr Wang H-L. Comparison of the efficacy of different types of lasers for the treatment of peri-implantitis: A systematic review. Int J Oral Maxillofac Implants. 2015; 30: 338-345.
- 109. Convissar RA, Goldstein EE. An overview of lasers in dentistry. Gen Dent 2003; 51: 436-440.
- 110. Chala M, Anagnostaki E, Mylona V, Chalas A, Parker S, Lynch E. Adjunctive Use of Lasers in Peri-Implant Mucositis and Peri-Implantitis Treatment: A Systematic Review. Dent J (Basel). 2020; 8(3): 68.
- 111. The American Academy of Periodontology Statement on the Efficacy of Lasers in the Non-Surgical Treatment of Inflammatory Periodontal Disease. J Periodontol 2011; 82: 513-514.
- 112. Cobb CM. Lasers in periodontics: a review of the literature. J Peridontol 2006; 77: 545-564.
- 113. Chan HL, Lin GH, Suarez F, MacEachern M, Wang H-L. Surgical management of peri-implantitis: a systematic review and meta-analysis of treatment outcomes. J Periodontol 2014; 85: 1027-1041.
- 114. Renvert S, Roo-Jansaker AM, Claffey N. Non-surgical treatment of peri-implant mucositis and peri-implantitis: A literature review. J Clin Periodontol 2008; 35 (Suppl 8): 305-315.
- 115. Renvert S, Polyzois IN. Clinical approaches to treat peri-implant mucositis and peri-implantitis. Periodontol 2000 2015; 68: 369-404.

- 116. Tosun E, Tasar F, Strauss R, et al. Comparative evaluation of antimicrobial effects of Er:YAG, diode, and CO_2 lasers on titanium discs: an experimental study. J Oral Maxillofac Surg 2012; 70: 1064-1069.
- 117. Stubinger S, Etter C, Miskiewicz M, et al., Surface alterations of polished and sandblasted and acid-etched titanium implants after Er:YAG, carbon dioxide, and diode laser irradiation. Int Oral Maxillofac Implants 2010; 25: 104-111.
- 118. Park JH, Heo SJ, Koak JY, et al., Effects of laser irradiation on machined and anodized titanium disks. Int J Oral Maxillofac Implants 2012; 27: 265-272.
- 119. Marotti J, Tortamano P, Cai S, et al., Decontamination of dental implant surfaces by means of photodynamic therapy. Lasers Med Sci 2013; 28: 303-309.
- 120. Ashnagar S, Nowzari H, Nokbatolfoghahaei H, Zadeh BY, Chiniforush N, Zadeh NC. Laser treatment of peri-implantitis: A literature review. J Lasers Med Sci 2014; 5(4):153-62.

Additional Resources

No Additional Resources Available

About the Author

Maria L. Geisinger, DDS, MS



Implantology from the University of Texas Health Science Center at San Antonio. Dr. Geisinger is a Diplomate in the American Board of Periodontology and a Fellow in the International Team for Implantology. She has served as the President of the American Academy of Periodontology Foundation, as the Chair of the American Dental Association's (ADA's) Council on Scientific Affairs, and on multiple national and regional organized dentistry committees. She currently serves as the Secretary-Treasurer of the American Academy of Periodontology (AAP), as a Board member for the ADA Science and Research Institute, and on

numerous AAP and ADA committees and task forces. She has authored over 50 peer-reviewed publications and her research interests include periodontal and systemic disease interaction, implant dentistry in the periodontally compromised dentition, and novel treatment strategies for oral soft and hard tissue regeneration. She lectures nationally and internationally on topics in periodontology and oral healthcare.

Email: miagdds@uab.edu